

PneumoScreen AI

Deep Learning-Based Pneumonia Screening & Reporting System

Patient ID	P-E8EED7	Age / Sex	23 / Male
Date	02-05-2026 12:38	Ref. Doctor	Tarun Mondal

CHEST X-RAY (PA VIEW)

Findings:

Lung fields appear clear with no focal consolidation. No pleural effusion or pneumothorax detected. Cardiac silhouette is within normal limits. Visualized bony thoracic cage is unremarkable.

Impression:

NORMAL detected with confidence of 96.32%.

Risk Assessment:

LOW - No radiological abnormalities detected.

Advice:

No active pathology detected. Routine follow-up if clinically indicated.



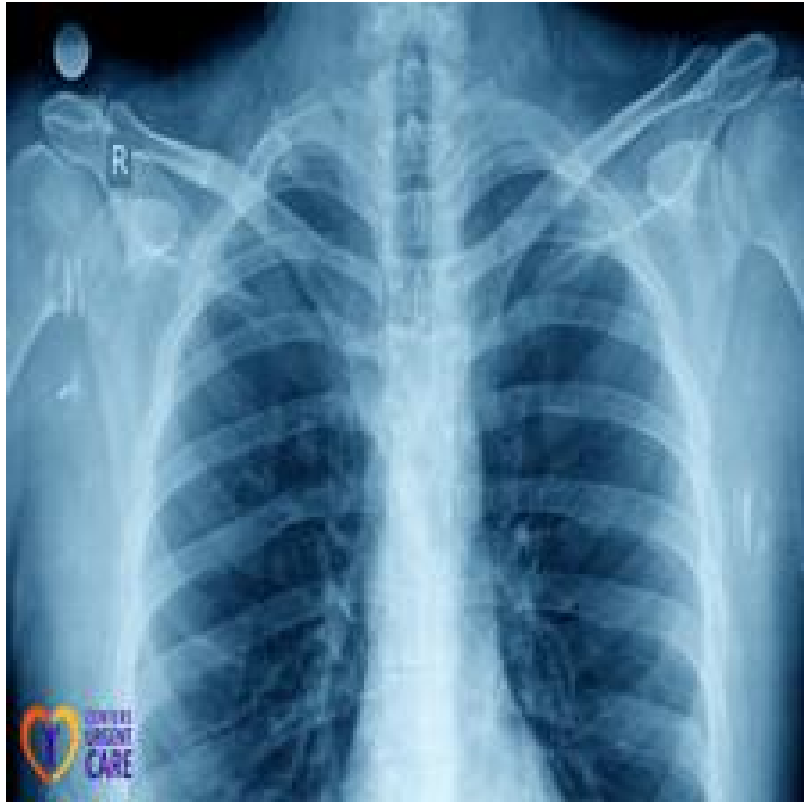

Consultant Radiologist

This is an AI-assisted report. Final diagnosis should be confirmed by a certified radiologist.