

PneumoScreen AI

Deep Learning-Based Pneumonia Screening & Reporting System

Patient ID	P-1CDBB7	Age / Sex	23 / Male
Date	02-05-2026 15:14	Ref. Doctor	Tarun Mondal

CHEST X-RAY (PA VIEW)

Findings:

Patchy areas of increased opacity are noted in the lung fields, suggestive of infective pathology. No pleural effusion is identified. Cardiac silhouette appears within normal limits. Bony thoracic structures are unremarkable.

Impression:

BACTERIAL detected with confidence of 84.98%.

Risk Assessment:

MEDIUM - Moderate probability of infection. Recommend further diagnostic confirmation.

Advice:

Clinical correlation is advised. Further evaluation and treatment recommended.



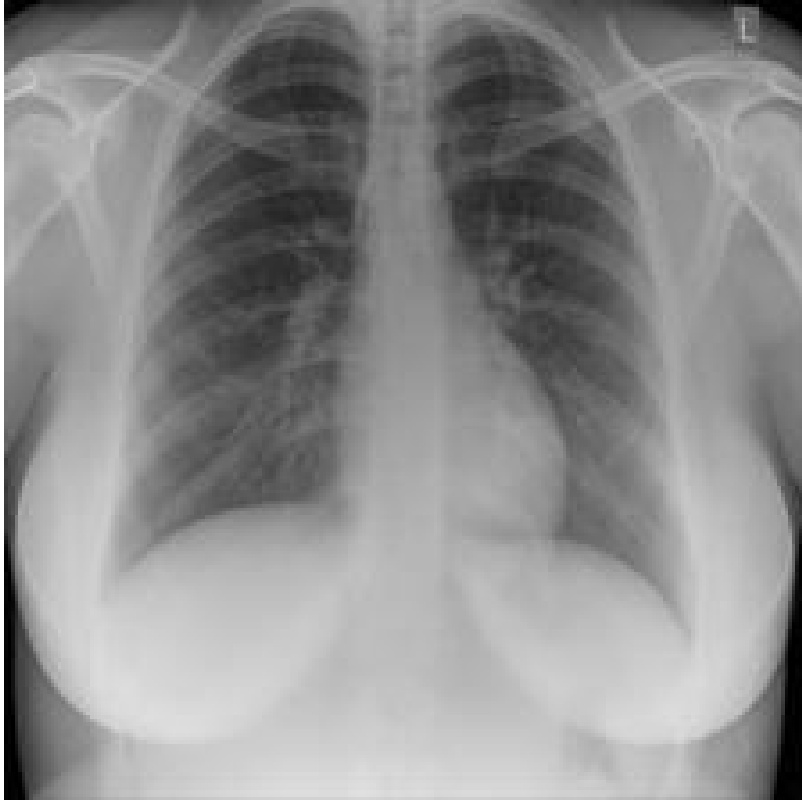

Consultant Radiologist

This is an AI-assisted report. Final diagnosis should be confirmed by a certified radiologist.