

PneumoScreen AI

Deep Learning-Based Pneumonia Screening & Reporting System

Patient ID	P-617954	Report ID	R-20260502-47BB6D
Date	02-05-2026 15:39	Age / Sex	23 / Male
Ref. Doctor	Gautam Ghosh	Visit Date	02-05-2026

CHEST X-RAY (PA VIEW)

Findings:

Patchy areas of increased opacity are noted in the lung fields, suggestive of infective pathology. No pleural effusion is identified. Cardiac silhouette appears within normal limits. Bony thoracic structures are unremarkable.

Impression:

BACTERIAL detected with confidence of 84.98%.

Risk Assessment:

MEDIUM - Moderate probability of infection. Recommend further diagnostic confirmation.

Advice:

Clinical correlation is advised. Further evaluation and treatment recommended.



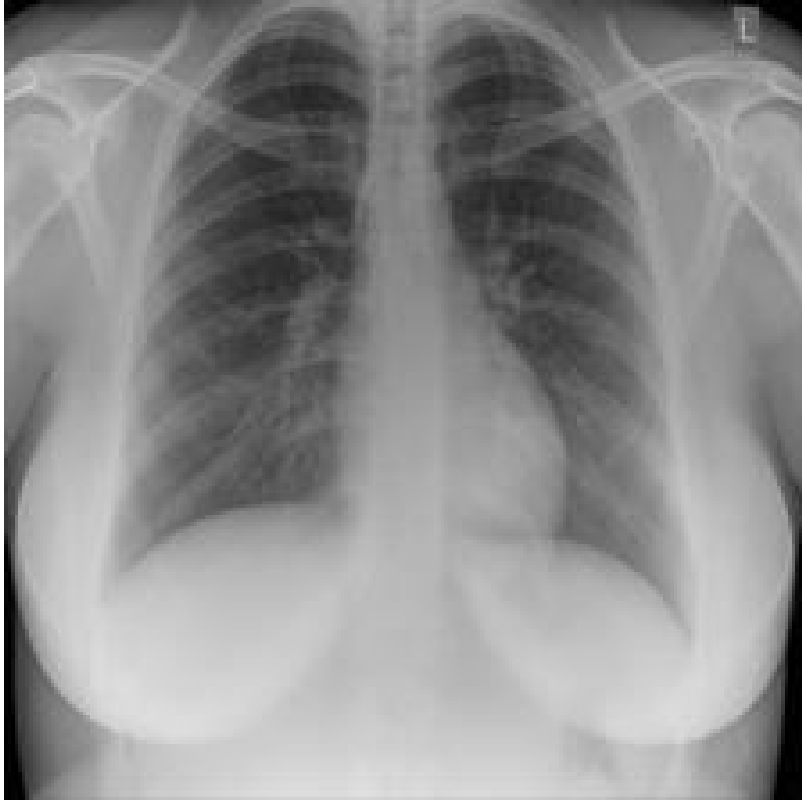

Consultant Radiologist

This is an AI-assisted report. Final diagnosis should be confirmed by a certified radiologist.