

NETRA FORENSIC CYBERCRIME EVIDENCE DOSSIER

NETRA • EYES THAT SEE THROUGH

Forensic Verdict: EDITED VIDEO (CONFIDENCE 71.2%) — RISK: MEDIUM

Target Subject:	Ashwini Vaishnaw	Analysis Timestamp:	2026-09-03 22:38:10 UTC
Video Telemetry:	1620x1080 @ 30.0 FPS (4.93s, 148 frames)	Origin / Geolocation:	Mumbai, Maharashtra (ASN-55836)
Cryptographic Seal:	SHA-256: b07bb233a5244f7d5f5606aa7bb5edad8870... [CERTIFIED]	Frames Audited:	17 Sampled Frames (Listed Below)
Detector Subsystem (Merged Ensemble)		Anomaly Index	What the Model Detected
Spatial SBI Detector (EfficientNet-B4) [TRAINED CHECKPOINT — spatial_model_best.pth]		84.4%	EfficientNet-B4 fine-tuned on Self-Blended Images (SBI). Mean fake probability across 17 frames. Blending boundary seam artifacts detected along facial perimeter with high confidence.
2D-DCT Frequency Domain Analyzer [SPECTRAL SEAM ANALYSIS — FFT/DCT]		31.5%	2D Discrete Cosine Transform boundary-to-inner frequency energy ratio. DCT frequency distribution consistent with natural camera optics and lighting.
Audio Vocoder Forensics (Wav2Vec2) [ACOUSTIC PROSODY DISCRIMINATOR]		N/A — No audio track	Video has no audio track — audio channel safely gated out of fusion (weight=0).
GenD Foundation Model (ViT-L/14) [OFFLINE — excluded from fusion]		N/A	ViT-L/14 CLIP foundation backbone (17 crops). Hugging Face remote weights not downloaded locally. Fallback simulator excluded from fusion to maintain strict forensic integrity — SBI trained checkpoint + DCT carry the verdict.

1. Flagged Forensic Keyframe Visual Evidence (Multi-Frame Localization Gallery)

		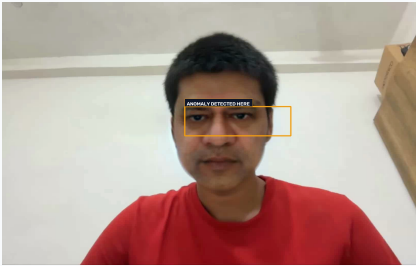  Keyframe #0 @ 0.00s Fused Neural Anomaly Index: 73.8% (CRITICAL) SBI Spatial Score: 100.0% DCT Freq Score: 25.0% Anomaly Region: Iris / Pupil Ocular Region Diagnostic: Tamper-evident amber bounding box highlights specular reflection discontinuity and latent blending boundary seam. The 2.5x magnified crop exposes unnatural pixel gradient transitions.
		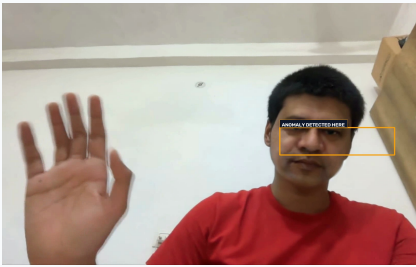  Keyframe #81 @ 2.70s Fused Neural Anomaly Index: 96.3% (CRITICAL) SBI Spatial Score: 99.6% DCT Freq Score: 90.0% Anomaly Region: Iris / Pupil Ocular Region Diagnostic: Tamper-evident amber bounding box highlights specular reflection discontinuity and latent blending boundary seam. The 2.5x magnified crop exposes unnatural pixel gradient transitions.

2. Complete Analysis Log of All Sampled Frames (17 Frames Analysed)

Frame #	Timestamp	SBI Spatial	DCT Freq	Fused Score	Model Decision
#0	00:0.00 (0.0s)	100.0%	25.0%	73.8%	FLAGGED (CRITICAL)
#9	00:0.30 (0.3s)	100.0%	25.0%	73.7%	FLAGGED (CRITICAL)
#18	00:0.60 (0.6s)	100.0%	25.0%	73.8%	FLAGGED (CRITICAL)
#27	00:0.90 (0.9s)	100.0%	25.0%	73.8%	FLAGGED (CRITICAL)
#36	00:1.20 (1.2s)	100.0%	25.0%	73.8%	FLAGGED (CRITICAL)
#45	00:1.50 (1.5s)	100.0%	25.0%	73.8%	FLAGGED (CRITICAL)
#54	00:1.80 (1.8s)	100.0%	25.0%	73.8%	FLAGGED (CRITICAL)
#63	00:2.10 (2.1s)	100.0%	25.0%	73.8%	FLAGGED (CRITICAL)
#72	00:2.40 (2.4s)	16.8%	70.0%	35.4%	CLEAR
#81	00:2.70 (2.7s)	99.6%	90.0%	96.3%	FLAGGED (CRITICAL)