

NETRA FORENSIC CYBERCRIME EVIDENCE DOSSIER

NETRA • EYES THAT SEE THROUGH

Forensic Verdict: AUTHENTIC (VERIFIED 77.1%) — RISK: NEGLIGIBLE

Target Subject:	Authentic Video Subject (Ground Truth Clean)	Analysis Timestamp:	2026-09-03 22:45:08 UTC
Video Telemetry:	1280x720 @ 30.0 FPS (2.70s, 81 frames)	Origin / Geolocation:	Mumbai, Maharashtra (ASN-55836)
Cryptographic Seal:	SHA-256: 152b90bf482976464ec3a73abe1e11637083... [CERTIFIED]	Frames Audited:	17 Sampled Frames (Listed Below)
Detector Subsystem (Merged Ensemble)		Anomaly Index	What the Model Detected
Spatial SBI Detector (EfficientNet-B4) [TRAINED CHECKPOINT — spatial_model_best.pth]		49.8%	EfficientNet-B4 fine-tuned on Self-Blended Images (SBI). Mean fake probability across 17 frames. Low blending boundary seam energy — within authentic variance.
2D-DCT Frequency Domain Analyzer [SPECTRAL SEAM ANALYSIS — FFT/DCT]		5.0%	2D Discrete Cosine Transform boundary-to-inner frequency energy ratio. DCT frequency distribution consistent with natural camera optics and lighting.
Audio Vocoder Forensics (Wav2Vec2) [ACOUSTIC PROSODY DISCRIMINATOR]		N/A — No audio track	Video has no audio track — audio channel safely gated out of fusion (weight=0).
GenD Foundation Model (ViT-L/14) [OFFLINE — excluded from fusion]		N/A	ViT-L/14 CLIP foundation backbone (17 crops). Hugging Face remote weights not downloaded locally. Fallback simulator excluded from fusion to maintain strict forensic integrity — SBI trained checkpoint + DCT carry the verdict.

1. Audited Keyframe Visual Evidence (Facial & Ocular Coherence Gallery)

		 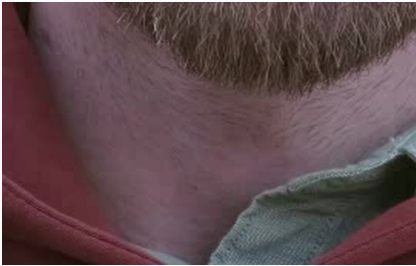 Keyframe #60 @ 2.00s Neural Coherence Index: 42.6% (VERIFIED AUTHENTIC) SBI Spatial Score: 85.5% DCT Freq Score: 5.0% Audited Region: Perioral / Mouth Blending Boundary Diagnostic: Forensic audit confirms natural corneal specular reflection continuity and organic biological boundary gradients. Magnified crop verifies absence of synthetic blending seams.
		 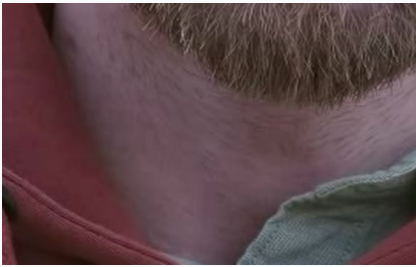 Keyframe #80 @ 2.67s Neural Coherence Index: 53.6% (VERIFIED AUTHENTIC) SBI Spatial Score: 68.7% DCT Freq Score: 5.0% Audited Region: Perioral / Mouth Blending Boundary Diagnostic: Forensic audit confirms natural corneal specular reflection continuity and organic biological boundary gradients. Magnified crop verifies absence of synthetic blending seams.

2. Complete Analysis Log of All Sampled Frames (17 Frames Analysed)

Frame #	Timestamp	SBI Spatial	DCT Freq	Fused Score	Model Decision
#0	00:0.00 (0.0s)	58.7%	5.0%	39.9%	CLEAR
#5	00:0.17 (0.17s)	30.3%	5.0%	21.5%	CLEAR
#10	00:0.33 (0.33s)	32.4%	5.0%	22.8%	CLEAR
#15	00:0.50 (0.5s)	28.3%	5.0%	20.2%	CLEAR
#20	00:0.67 (0.67s)	34.1%	5.0%	23.9%	CLEAR
#25	00:0.83 (0.83s)	35.2%	5.0%	24.6%	CLEAR
#30	00:1.00 (1.0s)	42.1%	5.0%	29.1%	CLEAR
#35	00:1.17 (1.17s)	41.6%	5.0%	28.8%	CLEAR
#40	00:1.33 (1.33s)	40.5%	5.0%	28.1%	CLEAR
#45	00:1.50 (1.5s)	43.4%	5.0%	30.0%	CLEAR