

NETRA FORENSIC CYBERCRIME EVIDENCE DOSSIER

NETRA • EYES THAT SEE THROUGH

Forensic Verdict: EDITED VIDEO (CONFIDENCE 72.0%) — RISK: MEDIUM

Target Subject:	Adm Krishna Swaminathan	Analysis Timestamp:	2026-09-03 23:02:47 UTC
Video Telemetry:	1620x1080 @ 30.0 FPS (4.93s, 148 frames)	Origin / Geolocation:	Mumbai, Maharashtra (ASN-55836)
Cryptographic Seal:	SHA-256: aab353fec8427541255c9b1c57aa43340f8a... [CERTIFIED]	Frames Audited:	17 Sampled Frames (Listed Below)

Detector Subsystem (Merged Ensemble)	Anomaly Index	What the Model Detected
Spatial SBI Detector (EfficientNet-B4) [TRAINED CHECKPOINT — spatial_model_best.pth]	85.5%	EfficientNet-B4 fine-tuned on Self-Blended Images (SBI). Mean fake probability across 17 frames. Blending boundary seam artifacts detected along facial perimeter with high confidence.
2D-DCT Frequency Domain Analyzer [SPECTRAL SEAM ANALYSIS — FFT/DCT]	31.5%	2D Discrete Cosine Transform boundary-to-inner frequency energy ratio. DCT frequency distribution consistent with natural camera optics and lighting.
Audio Vocoder Forensics (Wav2Vec2) [ACOUSTIC PROSODY DISCRIMINATOR]	N/A — No audio track	Video has no audio track — audio channel safely gated out of fusion (weight=0).
GenD Foundation Model (ViT-L/14) [OFFLINE — excluded from fusion]	N/A	ViT-L/14 CLIP foundation backbone (17 crops). Hugging Face remote weights not downloaded locally. Fallback simulator excluded from fusion to maintain strict forensic integrity — SBI trained checkpoint + DCT carry the verdict.

1. Flagged Forensic Keyframe Visual Evidence (Multi-Frame Localization Gallery)

		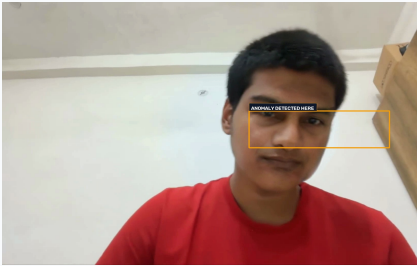  Keyframe #18 @ 0.60s Fused Neural Anomaly Index: 73.8% (CRITICAL) SBI Spatial Score: 100.0% DCT Freq Score: 25.0% Anomaly Region: Iris / Pupil Ocular Region Diagnostic: Tamper-evident amber bounding box highlights specular reflection discontinuity and latent blending boundary seam. The 2.5x magnified crop exposes unnatural pixel gradient transitions.
		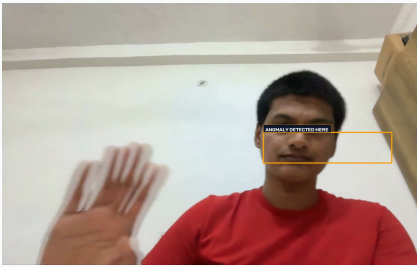  Keyframe #72 @ 2.40s Fused Neural Anomaly Index: 87.2% (CRITICAL) SBI Spatial Score: 96.5% DCT Freq Score: 70.0% Anomaly Region: Iris / Pupil Ocular Region Diagnostic: Tamper-evident amber bounding box highlights specular reflection discontinuity and latent blending boundary seam. The 2.5x magnified crop exposes unnatural pixel gradient transitions.

NETRA FORENSIC CYBERCRIME EVIDENCE DOSSIER

NETRA • EYES THAT SEE THROUGH | SECTION 2 & 3: COMPREHENSIVE TIMELINE AUDIT

2. Complete Visual Timeline Evidence (17 Sampled Frames Audited Across Video Duration)



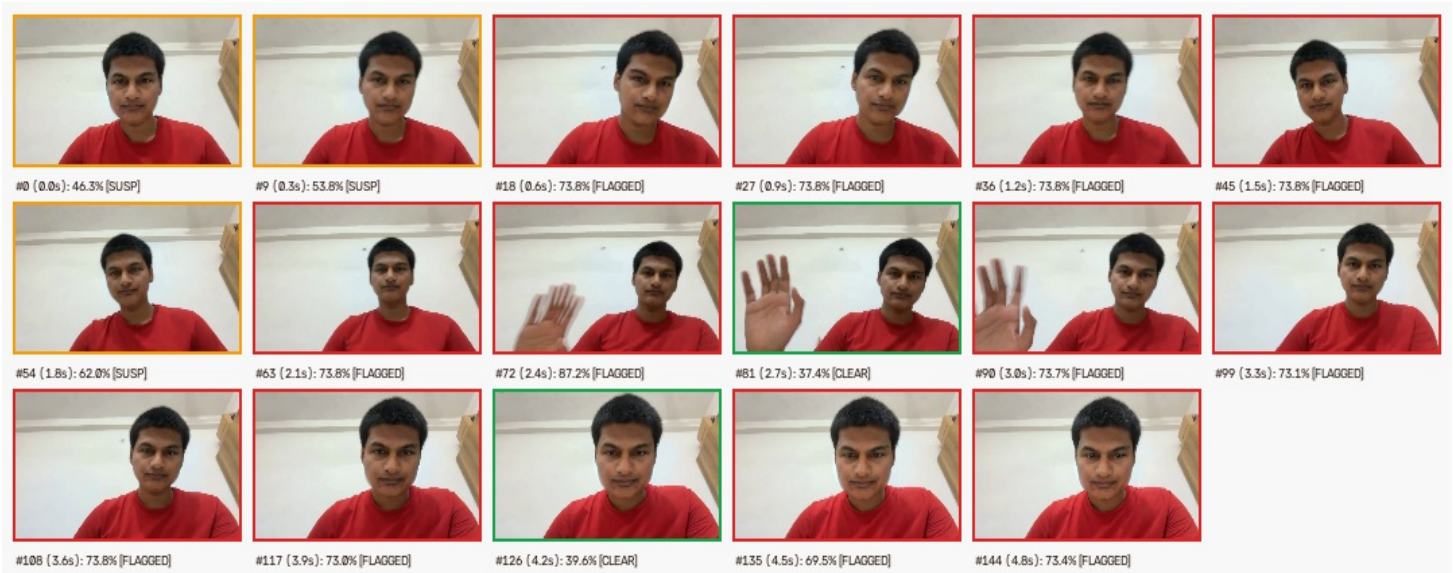

3. Complete Analysis Log of All Sampled Frames (All 17 Frames Analysed)

Frame #	Timestamp	SBI Spatial	DCT Freq	Fused Score	Model Decision
#0	00:0.00 (0.0s)	57.8%	25.0%	46.3%	SUSPICIOUS
#9	00:0.30 (0.3s)	69.3%	25.0%	53.8%	SUSPICIOUS
#18	00:0.60 (0.6s)	100.0%	25.0%	73.8%	FLAGGED (CRITICAL)
#27	00:0.90 (0.9s)	100.0%	25.0%	73.8%	FLAGGED (CRITICAL)
#36	00:1.20 (1.2s)	100.0%	25.0%	73.8%	FLAGGED (CRITICAL)
#45	00:1.50 (1.5s)	100.0%	25.0%	73.8%	FLAGGED (CRITICAL)
#54	00:1.80 (1.8s)	81.8%	25.0%	62.0%	SUSPICIOUS
#63	00:2.10 (2.1s)	100.0%	25.0%	73.8%	FLAGGED (CRITICAL)
#72	00:2.40 (2.4s)	96.5%	70.0%	87.2%	FLAGGED (CRITICAL)
#81	00:2.70 (2.7s)	9.1%	90.0%	37.4%	CLEAR
#90	00:3.00 (3.0s)	100.0%	25.0%	73.7%	FLAGGED (CRITICAL)
#99	00:3.30 (3.3s)	99.0%	25.0%	73.1%	FLAGGED (CRITICAL)
#108	00:3.60 (3.6s)	100.0%	25.0%	73.8%	FLAGGED (CRITICAL)
#117	00:3.90 (3.9s)	98.9%	25.0%	73.0%	FLAGGED (CRITICAL)
#126	00:4.20 (4.2s)	47.5%	25.0%	39.6%	CLEAR
#135	00:4.50 (4.5s)	93.5%	25.0%	69.5%	FLAGGED (CRITICAL)
#144	00:4.80 (4.8s)	99.4%	25.0%	73.4%	FLAGGED (CRITICAL)