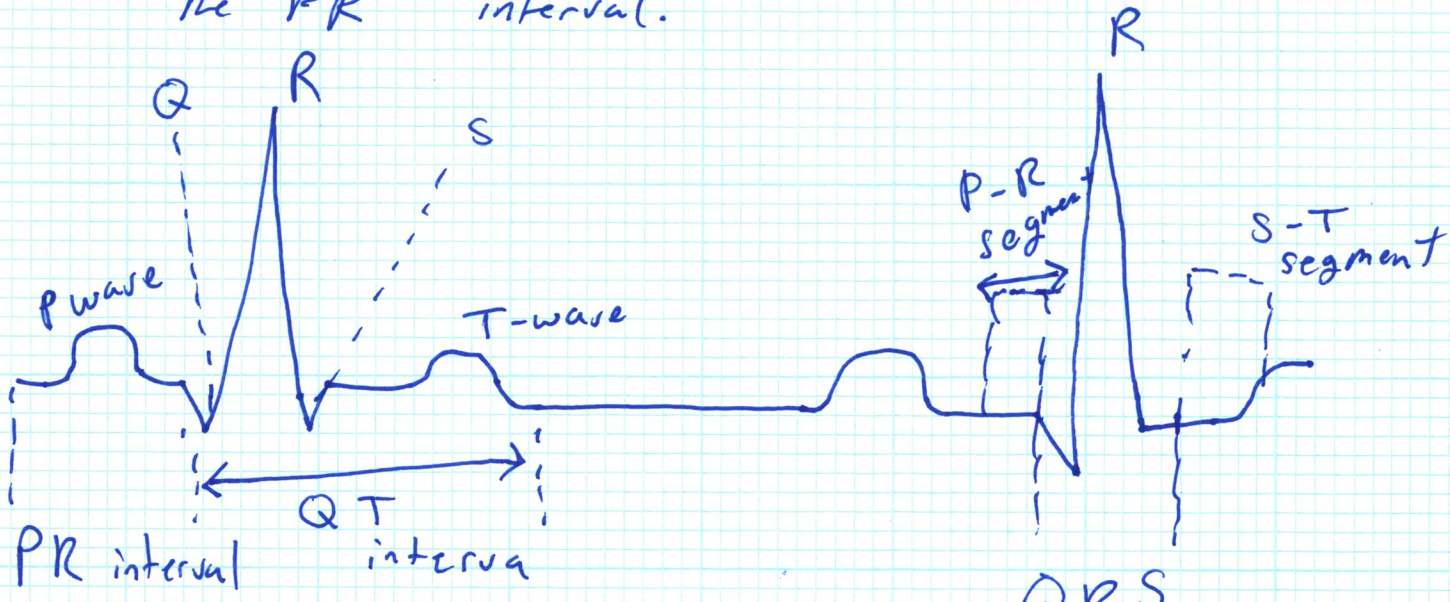
AP (19.2) 41. 14.16.24
26

Q wave may be difficult to view
R is n measurement is extended to
the R.

A delay in passage of the impulse from
SA node to the AV node.

This would be visible in
the PR interval.





make sure to understand this

ECG abnormalities — an area of the heart that inits an impuls-

~~epot~~ ectopic focus

vector analysis of waves —