

Elbow MRI Dictation Cheat Sheet - Expanded Findings & Impressions

Copy-ready language. Replace bracketed text. Use as a workstation reference, not a substitute for surgical correlation or local report style.

Core Measurements

Parameter	Normal / Threshold
UCL thickness	Normal < 4 mm; thickened > 4 mm suggests chronic injury.
Ulnar nerve CSA	Abnormal > 8-10 mm ² at cubital tunnel.
Capitellar OCD sizing	Report AP x transverse x depth in mm; note fluid undermining.
Radiocapitellar line	Line through center of radial shaft should bisect capitellum on all views.
Carrying angle	Normal ~5-15 degrees valgus; assess on coronal images.

How to Find It — Landmark-Based Identification

This section trains you to locate and verify each elbow structure by anchoring to fixed bony landmarks, choosing the right plane/sequence, and recognizing the normal variants that masquerade as disease. Work plane-by-plane, but always cross-reference at least two planes before calling a tear.

Start With the Three Planes

💡 PEARL What each plane does best

Build a routine and use each plane for what it shows best.

- **Axial** — nerves (ulnar, median, radial/PIN), the radial tunnel, muscle bellies/denervation edema, and the cross-section of the distal biceps and triceps tendons
- **Coronal** — collateral ligaments (**UCL anterior band**, **RCL/LUCL**), common **extensor** and **flexor** origins, and the medial/lateral epicondyles
- **Sagittal** — articular cartilage of the **capitellum/trochlea**, **OCD** lesions, the distal biceps and triceps insertions, and anterior/posterior recess loose bodies

💡 PEARL Sequence logic

Fluid-sensitive fat-saturated sequences (T2 FS / PD FS / STIR) detect edema, tendon/ligament tears, marrow lesions, and denervation. **T1** shows anatomy, marrow fat, and fatty muscle atrophy. Tendons and ligaments are normally uniformly **low signal**; pathologic signal is intermediate-to-bright on fluid-sensitive images.

Medial Elbow — Common Flexor Origin and the UCL



LANDMARK The medial epicondyle

The **medial epicondyle** is the anchor for everything medial: the **common flexor-pronator tendon** arises from its anterior aspect, the **UCL anterior band** arises just inferior to it, and the **ulnar nerve** runs in the retroepicondylar (cubital tunnel) groove just posterior to it.



HOW TO FIND IT

Common flexor-pronator origin (medial epicondylitis / "golfer's elbow")

On **coronal** fluid-sensitive images, find the tendon arising from the **anterior medial epicondyle**.

- Normal tendon is thin and uniformly **low signal**
- Tendinosis = thickening with intermediate signal; tear = fluid-bright signal gap or fiber discontinuity
- Always interrogate the **underlying UCL** on the same images — medial epicondylitis and UCL injury frequently coexist



HOW TO FIND IT UCL anterior band — the functional stabilizer

On **coronal**, trace the band from the **medial epicondyle** to the **sublime tubercle** of the proximal ulna (medial coronoid margin). This is the primary restraint to valgus stress and the structure that fails in overhead throwers.

- Normal: taut, low-signal, fan-shaped band attaching right at the sublime tubercle
- The posterior band and transverse ligament are minor; the **anterior band** is what you must clear



PITFALL The T-sign of partial UCL tear

A partial undersurface (deep) tear lets contrast or joint fluid track **between the distal UCL and the sublime tubercle**, outlining a "T" where the leaked fluid meets the joint line.

- Best seen on **coronal** MR arthrogram or with a joint effusion
- Do not mistake the normal **transverse synovial recess** at the sublime tubercle for a T-sign — a true T-sign requires fluid extending distal to the expected ligament attachment



PEARL Distinguishing medial vs lateral epicondylitis

Same disease, opposite corners. **Medial epicondylitis** = common **flexor-pronator** origin off the **medial epicondyle** (golfer's/thrower's elbow); check the UCL and ulnar nerve next door. **Lateral epicondylitis** =

common **extensor** origin off the **lateral** epicondyle (tennis elbow); check the LUCL/RCL next door. Localize the abnormal tendon to its epicondyle on coronal and the diagnosis names itself.

Lateral Elbow — Common Extensor Origin and the Lateral Ligament Complex



LANDMARK The lateral epicondyle

The **lateral epicondyle** anchors the **common extensor tendon** anteriorly and the **lateral collateral ligament complex** (RCL deep to the extensor origin; LUCL coursing posteriorly). The radial nerve/PIN passes just anterior to the radiocapitellar joint.



HOW TO FIND IT Common extensor origin (lateral epicondylitis / "tennis elbow")

On **coronal**, find the tendon off the **anterior lateral epicondyle**; the **ECRB** contributes most and is the usual culprit.

- Tendinosis/tear shows thickening and increased signal at the origin
- When the extensor origin is torn, look one layer deeper — concurrent **RCL/LUCL** injury upgrades this from simple epicondylitis to potential instability



HOW TO FIND IT LUCL — the key to posterolateral stability

The **lateral ulnar collateral ligament (LUCL)** arises from the **lateral epicondyle**, arcs **posterior to the radial head**, and inserts on the **supinator crest (tubercle) of the ulna**. Because it sweeps obliquely and posteriorly, it is best followed on sequential **coronal** images (slightly posterior) — no single slice shows its whole course.

- Normal: thin, continuous low-signal band hugging the posterolateral radial head
- A torn or lax LUCL is the lesion of **posterolateral rotatory instability (PLRI)**



HOW TO FIND IT RCL and annular ligament

The **radial collateral ligament (RCL)** runs from the **lateral epicondyle** to blend with the **annular ligament**; the **annular ligament** encircles the **radial head/neck**, anchoring at the anterior and posterior margins of the radial (lesser sigmoid) notch.

- Find the annular ligament on **axial** as a thin low-signal ring around the radial head
- On coronal, the RCL is the more vertical component anterior to the obliquely posterior LUCL



PEARL Posterolateral rotatory instability (PLRI)

PLRI is the most common pattern of chronic elbow instability and is driven by **LUCL insufficiency** (post-traumatic, prior lateral surgery, or chronic varus overload). On MRI, look for an attenuated, thickened, or

discontinuous **LUCL** at or near its **epicondylar origin**, often with a lateral effusion. Correlate with a positive lateral pivot-shift clinically.

Anterior and Posterior Tendons — Biceps and Triceps



HOW TO FIND IT **Distal biceps tendon and the radial tuberosity**

Follow the tendon distally to its insertion on the **radial (bicipital) tuberosity**. Because it spirals, it is hard to capture on one slice — use the **axial** plane to trace it segment-by-segment, and add a **FABS view** (Flexed elbow, ABducted shoulder, forearm Supinated) when available to lay the tendon out in one long-axis image.

- Normal: continuous low-signal tendon to the tuberosity
- Look for fluid in the **bicipitoradial bursa** and marrow edema at the tuberosity with partial tears



PEARL **The lacertus fibrosus governs retraction**

The **lacertus fibrosus** (bicipital aponeurosis) tethers the distal biceps to the forearm fascia. In a **complete distal biceps rupture**, an **intact lacertus** limits proximal retraction (tendon stays near the joint), while a **torn lacertus** allows marked proximal retraction. Report the retraction gap and lacertus status — both change the surgical plan.



HOW TO FIND IT **Distal triceps tendon and the olecranon**

On **sagittal** (and confirm on axial), find the tendon inserting on the **posterior olecranon**.

- Normal triceps insertion can have a small striated/feathery appearance — do not overcall this as a tear
- True tears show a fluid-filled gap and an avulsed fragment; partial tears commonly spare the deep fibers. Triceps rupture is associated with **olecranon bursitis** and systemic factors

Articular Cartilage, OCD, and the Pseudodefects



HOW TO FIND IT **Capitellar and trochlear cartilage**

Assess the **capitellum** and **trochlea** cartilage on **sagittal** (capitellum) and **coronal** (trochlea) fluid-sensitive images, scrolling through the entire convex surface.

- Normal cartilage is smooth and intermediate signal over low-signal subchondral bone
- Subchondral marrow edema, fissuring, or a focal defect flags chondral/osteochondral injury



HOW TO FIND IT **Capitellar OCD vs Panner disease**

OCD of the capitellum (adolescent throwers/gymnasts, repetitive radiocapitellar load) shows a focal subchondral lesion on the **anterolateral capitellum**, best on **sagittal** and **coronal**.

- Assess **stability**: high-signal fluid undercutting the fragment, cysts beneath it, or a displaced fragment indicate an **unstable** lesion
- **Panner disease** is the younger-child (typically [5–10] years) self-limited osteochondrosis of the entire capitellar ossification center — fragmentation/edema without a true detachable fragment, and it usually resolves with growth

⚠️ **PITFALL Pseudodeflect of the capitellum**

At the **posterolateral capitellum**, the cartilage-covered articular surface ends abruptly and the bone steps down to the non-articular posterolateral margin, creating a notch that mimics an osteochondral lesion.

- It is **posterolateral** and best appreciated on **coronal/sagittal** at the junction of the capitellum and the lateral epicondyle
- True OCD is **anterolateral** with marrow edema; the pseudodeflect has **normal adjacent marrow** and a smooth corticated margin

⚠️ **PITFALL Trochlear groove pseudodeflect (and the trochlear notch ridge)**

A normal bare **transverse groove/ridge** divides the trochlear (semilunar) notch of the ulna into anterior (coronoid) and posterior (olecranon) facets; the non-cartilaginous central ridge can look like an erosion or osteochondral defect on **sagittal**.

- Recognize it as a **midline, symmetric, corticated** bare area — not focal, not edematous
- Do not call cartilage loss where cartilage is normally absent

Nerves — Where to Find Each and What It Supplies

🔍 **HOW TO FIND IT Ulnar nerve in the cubital tunnel**

On **axial**, find the **ulnar nerve** in the **retroepicondylar (condylar) groove**, just **posterior to the medial epicondyle**, deep to the cubital tunnel retinaculum (Osborne).

- Normal: round-oval, near-isointense to muscle, minimal T2 signal
- Cubital tunnel syndrome: nerve enlargement and **T2 hyperintensity**; denervates the **FCU**, ulnar half of **FDP**, and the ulnar-innervated intrinsic hand muscles

⚠️ **PITFALL Ulnar nerve subluxation and "false" hyperintensity**

Mild ulnar nerve **T2 hyperintensity** can be a **normal finding** at the elbow — judge it against frank enlargement and clinical symptoms before calling neuritis. Also scroll for **anterior subluxation/dislocation** of the nerve over the medial epicondyle in flexion (an anconeus epitrochlearis muscle or absent retinaculum predisposes).

🔍 **HOW TO FIND IT Median nerve — pronator teres and the ligament of Struthers**

Track the **median nerve** on **axial** as it dives **between the humeral and ulnar heads of the pronator teres**, then deep to the **FDS** arch.

- Entrapment points: the **ligament of Struthers** (from a **supracondylar process** of the distal humerus, when present) proximally, the **lacertus fibrosus**, the **pronator teres**, and the **FDS arcade**
- Pronator syndrome denervates median-innervated forearm flexors; isolated **AIN** involvement targets **FPL**, **pronator quadratus**, and the **radial half of FDP**



HOW TO FIND IT Radial nerve / PIN — radial tunnel and arcade of Frohse

On **axial**, find the **radial nerve** anterior to the lateral epicondyle; it divides into the superficial sensory branch and the deep motor branch (**PIN**). The PIN enters the **radial tunnel** and passes under the **arcade of Frohse** (the proximal tendinous edge of the **supinator**).

- The arcade of Frohse is the classic PIN compression point
- PIN syndrome denervates the **supinator** and the wrist/finger extensors (ECU, EDC, EDM, APL, etc.) while typically sparing the **ECRL**; look for fanned-out **T2 hyperintensity/edema across the extensor compartment** as the earliest sign



PEARL Read denervation as a pattern

Muscle **edema** (fluid-sensitive bright) is subacute denervation; **fatty atrophy** (T1 bright) is chronic. The constellation of which muscles light up localizes the lesion better than visualizing the nerve itself — e.g., isolated FPL + pronator quadratus = AIN; whole extensor compartment = PIN.

Loose Bodies — Where They Hide



HOW TO FIND IT Search the recesses systematically

Intra-articular bodies collect in the dependent and capacious recesses — hunt each one deliberately.

- **Anterior**: coronoid (anterior) and radial (radiocapitellar) recesses — sagittal and axial
- **Posterior**: olecranon fossa recess — sagittal and axial
- A joint effusion improves conspicuity; loose bodies are low-signal filling defects (ossified bodies follow marrow signal, may show a fatty center)



PITFALL Don't mistake normal for a loose body

Normal **synovial folds/plicae**, the **posterolateral plica**, and a prominent **fat pad** can mimic a body. Confirm a true loose body on **two planes** and look for it sitting freely within fluid rather than being tethered.

Pediatric Elbow — Ossification Order (CRITOE)

PEARL CRITOE and why order matters

Ossification centers appear in a fixed sequence: **C**apitellum, **R**adial head, **I**nternal (medial) epicondyle, **T**rochlea, **O**lecranon, **E**xternal (lateral) epicondyle (rough ages ~ [1, 3, 5, 7, 9, 11] years — the order is reliable, the ages approximate).

- The rule's clinical power: the **trochlea never ossifies before the internal (medial) epicondyle**
- So if you see a "trochlear" ossification center but **no medial epicondyle in place**, suspect an **avulsed/displaced medial epicondyle** that has migrated into the joint and is being mistaken for the trochlea

LANDMARK Apply CRITOE on MRI and radiographs together

Use the sequence to decide whether an ossific density is a **normal center**, a **displaced apophysis**, or an **intra-articular fragment**. On MRI, unossified centers are cartilaginous (intermediate signal) and the apophyseal physes are normally open — do not mistake a normal physis for a fracture line.

Modified Outerbridge Chondromalacia Grading - Copy-Ready

Use this for any articular surface. Replace [surface/compartment] with the specific location: patellar median ridge, medial femoral condyle weightbearing surface, anterosuperior acetabulum, radiocapitellar joint, tibiotalar dome, first MTP joint, etc.

Grade	MRI shorthand
0	Normal cartilage.
1	Signal heterogeneity/softening or swelling; surface intact.
2	Superficial fissuring/fraying/partial-thickness defect <50% cartilage depth.
3	Deep fissuring/partial-thickness defect >50% cartilage depth, not exposing bone.
4	Full-thickness cartilage loss with exposed subchondral bone, often edema/cysts.

Grade 0 - normal cartilage

F: Articular cartilage of the [surface/compartment] is preserved in thickness and signal without focal fissuring, delamination, or subchondral marrow abnormality.

I: No chondral defect of the [surface/compartment].

Grade 1 - chondral signal change / softening

F: Mild focal cartilage signal heterogeneity/softening of the [surface/compartment] with preserved cartilage thickness and intact articular surface. No subchondral marrow edema.

I: Grade 1 chondromalacia of the [surface/compartment].

Grade 2 - superficial partial-thickness chondral loss

F: Superficial chondral fissuring/fraying of the [surface/compartment] involving less than 50% of cartilage thickness. No full-thickness defect or subchondral marrow edema.

I: Grade 2 chondromalacia of the [surface/compartment].

Grade 3 - deep partial-thickness chondral loss

F: Deep partial-thickness chondral fissuring/defect of the [surface/compartment] involving greater than 50% of cartilage thickness without exposed subchondral bone. [Mild adjacent subchondral marrow edema.]

I: Grade 3 chondromalacia of the [surface/compartment].

Grade 4 - full-thickness chondral loss

F: Full-thickness cartilage loss/fissuring of the [surface/compartment] measuring [X] x [Y] mm with exposed subchondral bone and [subchondral marrow edema/cystic change].

[Small unstable chondral flap/loose body if present.]

I: Grade 4 chondromalacia/full-thickness chondral defect of the [surface/compartment].

Elbow MRI Tells

- Lateral epicondylitis: extensor carpi radialis brevis (ECRB) is the most commonly affected tendon at the common extensor origin.
- Thrower's triad: UCL injury + posteromedial olecranon osteophyte + radiocapitellar overload chondral changes.
- Posterolateral rotatory instability (PLRI): LUCL tear is the key lesion; look for pivot shift pattern on MRI and associated radial head subluxation.
- Terrible triad: elbow dislocation + radial head fracture + coronoid fracture.
- Capitellar OCD: T2 fluid undermining the fragment indicates instability.
- Distal biceps: intact lacertus fibrosus limits proximal retraction even with complete tendon rupture.
- Cubital tunnel: elbow flexion increases ulnar nerve pressure; check for subluxation anterior to the medial epicondyle on axial images.

Normal / Negative Templates

Normal elbow

F: The elbow joint is normally aligned. Common extensor and common flexor tendon origins demonstrate homogeneous low signal and normal morphology. The distal biceps tendon inserts normally at the radial tuberosity with normal fibrillar architecture. The distal triceps tendon inserts normally at the olecranon. The anterior bundle of the ulnar collateral ligament, radial collateral ligament, lateral ulnar collateral ligament, and annular ligament are intact. Articular cartilage of the radiocapitellar, ulnotrochlear, and proximal radioulnar articulations is preserved. The ulnar nerve is normal in caliber and signal within the cubital tunnel. No joint effusion, intra-articular body, or periarticular soft tissue abnormality.

I: Normal elbow MRI. No tendon tear, ligament injury, chondral defect, or nerve abnormality.

Normal UCL

F: The anterior bundle of the ulnar collateral ligament is intact from humeral origin to sublime tubercle insertion with homogeneous low signal intensity, normal thickness (< 4 mm), and smooth margins. No periligamentous edema or medial soft tissue abnormality.

I: Intact ulnar collateral ligament. No sprain or tear.

Useful Caveats

- Pseudodeflect of the capitellum: normal cortical irregularity/flattening at the bare area of the posterior capitellum; do not mistake for OCD. Located more posteriorly than true OCD, which favors the anterolateral capitellum.
- UCL T-sign on MR arthrography: contrast undermining the deep fibers of the UCL at the sublime tubercle indicates partial undersurface tear.
- Magic angle artifact: intermediate signal in tendons on short TE sequences when fibers oriented 55 degrees to B0; common at tendon insertions around the elbow.
- Post-surgical UCL reconstruction: expect graft signal heterogeneity and tunnel edema in the early postoperative period; diagnose graft failure when there is complete graft discontinuity or fluid-filled tunnels without graft visualization.

LATERAL TENDONS

Common Extensor Tendon - Normal

F: The common extensor tendon origin at the lateral epicondyle demonstrates homogeneous low signal intensity on all sequences with normal morphology and no peritendinous edema.

I: Normal common extensor tendon origin. No lateral epicondylitis.

Common Extensor Tendinosis

F: The common extensor tendon origin is thickened with intermediate T2 signal and mild peritendinous edema. No discrete fiber disruption or fluid-signal cleft. The extensor carpi radialis brevis (ECRB) component is **[preferentially involved]**.

I: Common extensor tendinosis/lateral epicondylitis without tear.

Common Extensor Partial-Thickness Tear - Low Grade

F: Partial-thickness fiber disruption of the common extensor tendon origin with fluid-signal intensity within the tendon substance involving less than 50% of the tendon cross-section. Surrounding peritendinous edema and lateral epicondyle cortical irregularity. Remaining fibers are intact.

I: Low-grade partial-thickness tear of the common extensor tendon origin, lateral epicondylitis.

Common Extensor Partial-Thickness Tear - High Grade

F: High-grade near-complete disruption of the common extensor tendon origin with extensive fluid-signal intensity replacing greater than 50% of the tendon substance. Marked peritendinous edema and lateral soft tissue swelling. A thin rim of intact fibers remains [deep/superficial].

I: High-grade partial-thickness tear of the common extensor tendon origin.

Common Extensor Full-Thickness Tear

F: Full-thickness discontinuity of the common extensor tendon origin from the lateral epicondyle with [X] mm tendon retraction and fluid-filled gap at the tear site. Lateral soft tissue edema and [lateral collateral ligament complex is intact/involved].

I: Full-thickness tear of the common extensor tendon origin with [X] mm retraction.
[Evaluate for concomitant lateral collateral ligament injury.]

MEDIAL TENDONS

Common Flexor Tendon - Normal

F: The common flexor-pronator tendon origin at the medial epicondyle demonstrates homogeneous low signal intensity with normal morphology. No medial soft tissue edema.

I: Normal common flexor tendon origin. No medial epicondylitis.

Common Flexor Tendinosis

F: The common flexor-pronator tendon origin is thickened with intermediate T2 signal and medial peritendinous edema. Tendon continuity is preserved without discrete fiber disruption.

I: Common flexor tendinosis/medial epicondylitis without tear.

Common Flexor Partial-Thickness Tear

F: Partial-thickness disruption of the common flexor-pronator tendon origin with fluid-signal intensity within the tendon substance. Medial soft tissue edema and medial epicondyle cortical irregularity.

[Ulnar collateral ligament is intact/sprained.]

I: Partial-thickness tear of the common flexor-pronator tendon origin. [Evaluate for concomitant UCL injury.]

Common Flexor Full-Thickness Tear

F: Full-thickness discontinuity of the common flexor-pronator tendon origin at the medial epicondyle with [X] mm retraction and fluid/hematoma at the tear site. Medial soft tissue edema and swelling. [UCL is intact/torn.]

I: Full-thickness tear of the common flexor-pronator tendon origin with retraction. [Comment on UCL status.]

DISTAL BICEPS TENDON

Distal Biceps - Normal

F: The distal biceps tendon demonstrates normal fibrillar low-signal architecture on all sequences with normal caliber and smooth insertion at the radial tuberosity. No bicipitoradial bursal fluid.

I: Normal distal biceps tendon. No tendinosis, tear, or bursitis.

Distal Biceps Tendinosis / Bicipitoradial Bursitis

F: The distal biceps tendon is mildly thickened with intermediate T2 signal at or near the radial tuberosity insertion. Fluid distends the bicipitoradial bursa. Tendon continuity is preserved.

I: Distal biceps tendinosis with bicipitoradial bursitis. No tear.

Distal Biceps Partial-Thickness Tear

F: Partial thinning and irregularity of the distal biceps tendon at the radial tuberosity insertion with focal fluid-signal intensity within the tendon substance. Bicipitoradial bursal fluid is present.

[Remaining fibers are intact but attenuated.]

I: Partial-thickness tear of the distal biceps tendon at the radial tuberosity.

Distal Biceps Complete Tear

F: Complete discontinuity of the distal biceps tendon at the radial tuberosity with [X] cm proximal retraction of the tendon stump and surrounding hemorrhage/edema. The bicipitoradial bursa is distended with complex fluid. The lacertus fibrosus is [intact, limiting retraction / torn, allowing greater retraction].

I: Complete distal biceps tendon rupture with [X] cm retraction. Lacertus fibrosus is [intact/torn].

TRICEPS TENDON

Triceps Tendon - Normal

F: The distal triceps tendon demonstrates homogeneous low signal intensity with normal morphology and smooth insertion at the olecranon. No posterior soft tissue edema.

I: Normal distal triceps tendon.

Triceps Tendinosis

F: The distal triceps tendon is thickened with intermediate T2 signal at the olecranon insertion. No discrete fiber disruption. Mild posterior soft tissue edema.

I: Distal triceps tendinosis at the olecranon insertion. No tear.

Triceps Partial-Thickness Tear

F: Partial-thickness disruption of the distal triceps tendon at the olecranon insertion with fluid-signal intensity in the tendon substance and posterior peritendinous edema. Remaining fibers are continuous.

I: Partial-thickness tear of the distal triceps tendon.

Triceps Full-Thickness Tear

F: Full-thickness discontinuity of the distal triceps tendon at the olecranon insertion with [X] mm proximal retraction and fluid-filled gap. Posterior soft tissue edema and [olecranon cortical irregularity/avulsion fragment].
[Fleck sign on lateral radiograph if available.]

I: Full-thickness distal triceps tendon tear with retraction. [Olecranon cortical avulsion.]

UCL / MEDIAL LIGAMENTS

UCL - Normal

F: The anterior bundle of the ulnar collateral ligament is homogeneous low signal on all pulse sequences with smooth margins extending from the undersurface of the medial epicondyle to the sublime tubercle. Thickness is normal (< 4 mm). No periligamentous edema.

I: Intact ulnar collateral ligament.

UCL Sprain - Grade 1

F: The anterior bundle of the ulnar collateral ligament demonstrates T2 hyperintense edema along its course with preserved fiber continuity and normal thickness. Mild medial soft tissue edema.

I: Grade 1 UCL sprain. No tear.

UCL Partial Tear - Proximal Attachment

F: The anterior bundle of the ulnar collateral ligament is thickened with partial-thickness fiber disruption and fluid-signal intensity at the humeral/proximal attachment. Remaining deep/superficial fibers are intact. Medial soft tissue edema. [Common flexor-pronator mass demonstrates reactive signal.]

I: Partial-thickness tear of the UCL at the proximal (humeral) attachment.

UCL Partial Tear - Distal Attachment

F: The anterior bundle of the ulnar collateral ligament is thickened with partial-thickness fiber disruption at the distal/sublime tubercle attachment. Fluid signal undermines the deep fibers at the ulnar insertion. Medial periligamentous edema. [T-sign present on arthrographic images, if applicable.]

I: Partial-thickness tear of the UCL at the distal (sublime tubercle) attachment.

UCL Complete Tear - Humeral Attachment

F: Complete discontinuity of the anterior bundle of the ulnar collateral ligament at the humeral origin with fluid-filled gap and retraction of the proximal ligament stump. Marked medial soft tissue edema.

[Common flexor-pronator tendon demonstrates edema/partial tearing.]

I: Complete tear of the anterior bundle UCL at the humeral origin. [Comment on flexor-pronator status.]

UCL Complete Tear - Sublime Tubercle Attachment

F: Complete discontinuity of the anterior bundle of the ulnar collateral ligament at the sublime tubercle insertion with fluid-filled gap and medial joint space widening. Medial soft tissue edema.

[Ulnar nerve demonstrates reactive T2 hyperintensity.]

I: Complete tear of the anterior bundle UCL at the sublime tubercle. [Comment on ulnar nerve status.]

UCL Chronic Changes

F: The ulnar collateral ligament is diffusely thickened (measuring [X] mm) with heterogeneous signal and periligamentous calcification/ossification. No acute fluid-signal cleft.

[Medial epicondyle traction spur. Posteromedial olecranon osteophytes.]

I: Chronic UCL insufficiency/thickening with periligamentous calcification. [Correlate for valgus instability.]

LATERAL COLLATERAL COMPLEX

Lateral Collateral Complex - Normal

F: The radial collateral ligament (RCL), lateral ulnar collateral ligament (LUCL), and annular ligament are intact with homogeneous low signal intensity and normal morphology. No lateral soft tissue edema.

I: Intact lateral collateral ligament complex.

RCL Sprain

F: The radial collateral ligament demonstrates T2 hyperintense edema with preserved fiber continuity. LUCL and annular ligament are intact. Mild lateral soft tissue edema.

I: RCL sprain. No tear. LUCL and annular ligament intact.

LUCL Tear

F: Discontinuity of the lateral ulnar collateral ligament with fluid-signal cleft and posterolateral capsular edema. Edema extends to the supinator crest. [RCL is intact/sprained. Annular ligament is intact/thickened.]

I: LUCL tear; evaluate for posterolateral rotatory instability (PLRI). [Comment on RCL and annular ligament status.]

Annular Ligament Injury

F: The annular ligament is thickened and edematous with loss of normal low-signal morphology.

[Mild proximal radioulnar joint fluid.] RCL and LUCL are [intact/injured].

I: Annular ligament sprain/thickening. [Comment on remainder of lateral collateral complex.]

CARTILAGE / OCD

Capitellar Chondral Softening

F: Focal cartilage signal heterogeneity/softening of the anterolateral capitellum with preserved cartilage surface and thickness. No subchondral marrow edema or loose body.

I: Grade 1 chondromalacia of the capitellum. No OCD lesion.

Capitellar OCD - Stable

F: Osteochondral lesion of the anterolateral capitellum measuring [X] x [Y] x [Z] mm with overlying chondral irregularity and subchondral marrow edema/cystic change. No fluid undermining the fragment on T2-weighted images. No displaced loose body.

I: Capitellar osteochondritis dissecans, likely stable. No fluid undermining or displaced fragment.

Capitellar OCD - Unstable

F: Osteochondral lesion of the anterolateral capitellum measuring [X] x [Y] x [Z] mm with overlying chondral irregularity, subchondral marrow edema, and T2 fluid signal undermining/surrounding the fragment.

[Fragment is partially detached/displaced.] [Intra-articular loose body in the [olecranon/coronoid/radiocapitellar] recess.]

I: Unstable capitellar osteochondritis dissecans with fluid undermining the fragment. [Loose body.] Surgical consultation recommended.

Trochlear Chondral Loss

F: Chondral fissuring/thinning of the trochlea with [focal/diffuse] partial-thickness cartilage loss and subchondral cystic change. [Mild subchondral marrow edema.]

I: [Grade 2/3/4] chondromalacia of the trochlea.

Posteromedial Impingement

F: Posteromedial olecranon osteophyte with opposing trochlear chondral irregularity/thinning and mild synovitis.

[Loose body in the posterior compartment.] [UCL is thickened/partially torn, consistent with chronic valgus overload.]

I: Posteromedial impingement with olecranon osteophyte and trochlear chondral loss, compatible with valgus extension overload syndrome. [Comment on UCL status.]

NERVES

Ulnar Nerve - Normal

F: The ulnar nerve is normal in caliber and signal within the cubital tunnel. No perineural edema, compressive mass, or subluxation. Cubital tunnel retinaculum is intact.

I: Normal ulnar nerve. No cubital tunnel syndrome.

Ulnar Neuritis

F: The ulnar nerve within the cubital tunnel is enlarged (cross-sectional area [X] mm²) and T2 hyperintense with surrounding perineural edema. No compressive mass or ganglion cyst. Nerve is

[normally positioned posterior to the medial epicondyle / subluxed anterior to the medial epicondyle].

I: Ulnar neuritis/cubital tunnel syndrome. [Comment on nerve subluxation if present.]

Ulnar Nerve Subluxation

F: The ulnar nerve is subluxed anterior to the medial epicondyle on axial images with T2 hyperintensity and mild enlargement. [Cubital tunnel retinaculum is attenuated/absent.] No compressive mass.

I: Ulnar nerve subluxation with neuritis, anterior to the medial epicondyle.

Ulnar Nerve - Mass Compression

F: A [T2 hyperintense/heterogeneous] mass within the cubital tunnel measuring [X] x [Y] x [Z] mm displaces and compresses the ulnar nerve, which is enlarged and T2 hyperintense proximal to the mass.

[Mass characteristics: well-circumscribed/lobulated/enhancing.]

I: Cubital tunnel mass [ganglion cyst / schwannoma / other] with secondary ulnar nerve compression and neuritis.

Radial Nerve / PIN - Normal

F: The radial nerve and posterior interosseous nerve (PIN) are normal in caliber and signal. No enlargement at the arcade of Frohse. Supinator and extensor muscle signal is normal.

I: Normal radial nerve/PIN. No radial tunnel syndrome.

PIN Compression - Arcade of Frohse

F: The posterior interosseous nerve is enlarged and T2 hyperintense at the level of the arcade of Frohse / proximal edge of the supinator muscle. Edema within the supinator and [extensor] muscles is present, consistent with denervation. No compressive mass.

I: PIN entrapment at the arcade of Frohse with denervation signal in the supinator [and extensor muscles]. Correlate for radial tunnel syndrome.

PIN Compression - Bicipitoradial Bursa

F: Distended bicipitoradial bursa with fluid/synovial thickening compresses the posterior interosseous nerve, which is enlarged and T2 hyperintense. [Denervation edema in the supinator and extensor musculature.]

I: Bicipitoradial bursitis with secondary PIN compression and denervation.

Denervation Pattern - Radial Nerve Territory

F: Diffuse T2 hyperintense edema within the supinator and extensor musculature of the posterior forearm compartment without focal mass lesion, consistent with subacute denervation.

[T1 signal is normal / demonstrates fatty atrophy indicating chronicity.]

I: Denervation pattern in the posterior interosseous nerve distribution.

[Subacute if edema only / chronic if fatty replacement.] Correlate for radial nerve or PIN lesion.

EFFUSION / BURSAE / LOOSE BODIES

Joint Effusion - Trace

F: Trace elbow joint effusion. No synovial thickening or intra-articular body.

I: Trace elbow joint effusion, nonspecific.

Joint Effusion - Small with Synovitis

F: Small elbow joint effusion with mild synovial thickening. No intra-articular loose body.

I: Small elbow joint effusion with synovitis.

Joint Effusion - Moderate with Loose Body

F: Moderate elbow joint effusion with synovial thickening and a [X] mm intra-articular osteochondral/ossific body in the [olecranon fossa / coronoid fossa / radiocapitellar recess]. [Additional bodies in the [location]].

I: Moderate elbow joint effusion with intra-articular loose body in the [location].

[Correlate for mechanical symptoms.]

Olecranon Bursitis

F: Fluid distension and synovial thickening of the olecranon bursa measuring [X] x [Y] x [Z] mm overlying the posterior olecranon. [No internal complexity/debris.]

[Complex fluid with internal septations/debris raising concern for septic bursitis.] No underlying triceps tendon tear.

I: Olecranon bursitis. [If complex: clinical correlation for septic bursitis recommended.]

Bicipitoradial Bursitis

F: Fluid distension of the bicipitoradial bursa between the distal biceps tendon and radial tuberosity measuring [X] x [Y] mm. [Distal biceps tendon is intact/tendinotic/partially torn.] [PIN is displaced/compressed.]

I: Bicipitoradial bursitis. [Comment on biceps tendon and PIN status.]

Multiple Loose Bodies / Synovial Chondromatosis

F: Moderate-to-large elbow joint effusion with numerous small intra-articular ossific/chondral bodies distributed throughout the olecranon fossa, coronoid fossa, and radiocapitellar recess. Synovial thickening/proliferation is present. [Secondary chondral irregularity of the [capitellum/trochlea]].

I: Multiple intra-articular loose bodies with synovitis, consistent with synovial chondromatosis.

[Comment on secondary chondral damage.]

Elbow Arthritis / Degenerative Changes

F: Degenerative changes of the elbow joint with marginal osteophytes at the [olecranon tip / coronoid process / radiocapitellar articulation], chondral thinning of the [ulnotrochlear / radiocapitellar] articulation, and small joint effusion. [Olecranon fossa/coronoid fossa loose body.] No acute fracture.

I: [Mild/moderate/severe] elbow osteoarthritis. [Loose body.]

Occult Fracture / Bone Marrow Edema

F: Bone marrow edema pattern within the [radial head / coronoid process / capitellum / olecranon] on fluid-sensitive sequences with [preserved / irregular] overlying cortex. No displaced fracture fragment. Joint effusion with [posterior fat pad sign on lateral radiograph, if available].

I: Bone marrow edema of the [location] compatible with occult/nondisplaced fracture. Clinical and radiographic correlation recommended.

Search Pattern

- **1. Check history, indication, and priors.**
- **2. Check adequacy, technique, and limitations.**
- **3. Examine localizers** for incidental pathology.
- **4. Check for effusion/collection** on fluid-weighted sequences:
 - Joint effusion, synovial thickening.
 - Bicipitoradial bursa (reactive to biceps tendon tear).
 - Olecranon bursa.
 - Correlate with enhancement if available.
- **5. Assess bone cortex and marrow:**
 - Cortical breaks/fractures, osteophytes, loose bodies, heterotopic ossification.
 - Transverse trochlear ridge pseudodeflect (expected finding).
 - Marrow replacement; hematopoietic marrow distribution.
 - OCD at capitellum and trochlea (fluid signal, cysts, high-intensity line through cartilage).
 - Marrow edema at epicondyles as clue to overlying cartilage defects.
 - Radiocapitellar alignment.
- **6. Assess cartilage:** PD and fluid-sensitive sequences; ulnotrochlear, radiocarpal, proximal radioulnar articulations; subchondral marrow changes.
- **7. Assess tendons:**
 - Continuity, position/size, signal on PD and fluid-sensitive.
 - Follow from muscle to myotendinous junction to tendon to bony attachment.
 - Medial compartment: common flexor tendon.
 - Lateral compartment: common extensor tendon.
 - Anterior compartment: biceps and brachialis.
 - Posterior compartment: triceps and anconeus (accessory anconeus replacing cubital tunnel retinaculum).
- **8. Assess ligaments:**
 - At least two projections (coronal + axial); fluid signal or contrast interposition (arthrogram).
 - Thickening, attenuation, abnormal intrasubstance signal, periligamentous edema, fiber discontinuity.
 - UCL (anterior bundle most commonly injured, T-sign = partial tear).

- RCL; LUCL; annular ligament (axials, elbow dislocation setting).
- **9. Assess subcutaneous tissues and musculature:** T1 precontrast, fluid-sensitive correlation.
- **10. Assess nerves:**
 - Denervation changes first.
 - Ulnar nerve (best seen at elbow — osseous/alignment variations, osteophytes, synovial hypertrophy, space-occupying lesions).
 - Median and radial nerves (difficult to delineate from adjacent muscle, look for mass lesions along expected courses).
 - If nerve abnormality is primary, look for secondary denervation changes.
- **11. Double check** marrow signal, muscles, and subcutaneous tissues.
- **12. Proofread report.**

Infection Search Pattern

- **1. Marrow/bone changes:**
 - Marrow replacement (darker than muscle/disc on T1; geographic pattern more predictive than reticular/periarticular).
 - Marrow edema (isolated finding raises concern in diabetics/high-risk).
 - Bone erosion (loss of dark T1/T2 cortical line).
- **2. Surrounding inflammatory changes:** fascia, musculature, subcutaneous fat edema/enhancement.
- **3. Susceptibility suggesting air:** in collections, soft tissues, along fascial planes, in bone.
- **4. Abnormal enhancement:**
 - Rim-enhancing collection = abscess.
 - Superficial lesion without enhancement = ulcer.
 - Enhancement along fascial planes = infectious/inflammatory fasciitis.
 - Non-enhancement of normal structures = ischemia.
 - Other patterns of enhancement may not be specific.
- **5. Differentiating osteomyelitis from neuropathic joint:**
 - Joint effusion with marrow replacement on both sides of joint.
 - Fluid collections/abscesses (periprosthetic, subperiosteal, intraosseous/Brodie's abscess).
 - Sinus tract connecting abnormal marrow signal to skin surface.
 - Disappearance of subchondral cysts on sequential imaging.
 - Progressive marrow/soft tissue changes greater than expected on sequential imaging.

Source Notes

Built from the original elbow MRI cheat sheet, standard MSK MRI reporting conventions, review-level radiology references for UCL/lateral collateral injuries, capitellar OCD staging, cubital tunnel syndrome, and PIN entrapment.

Expanded to match the depth of the shoulder cheat sheet with graded findings for all major structures. Use surgical correlation and local report conventions as needed.

Test Yourself & Visual Pearls

Lock in the high-yield elbow anatomy and the classic MRI traps before you sign the report.

The UCL and the T-sign

The ulnar collateral ligament complex is the dominant restraint to valgus stress, and a small fluid cleft at its distal attachment is the single most important partial-tear sign.



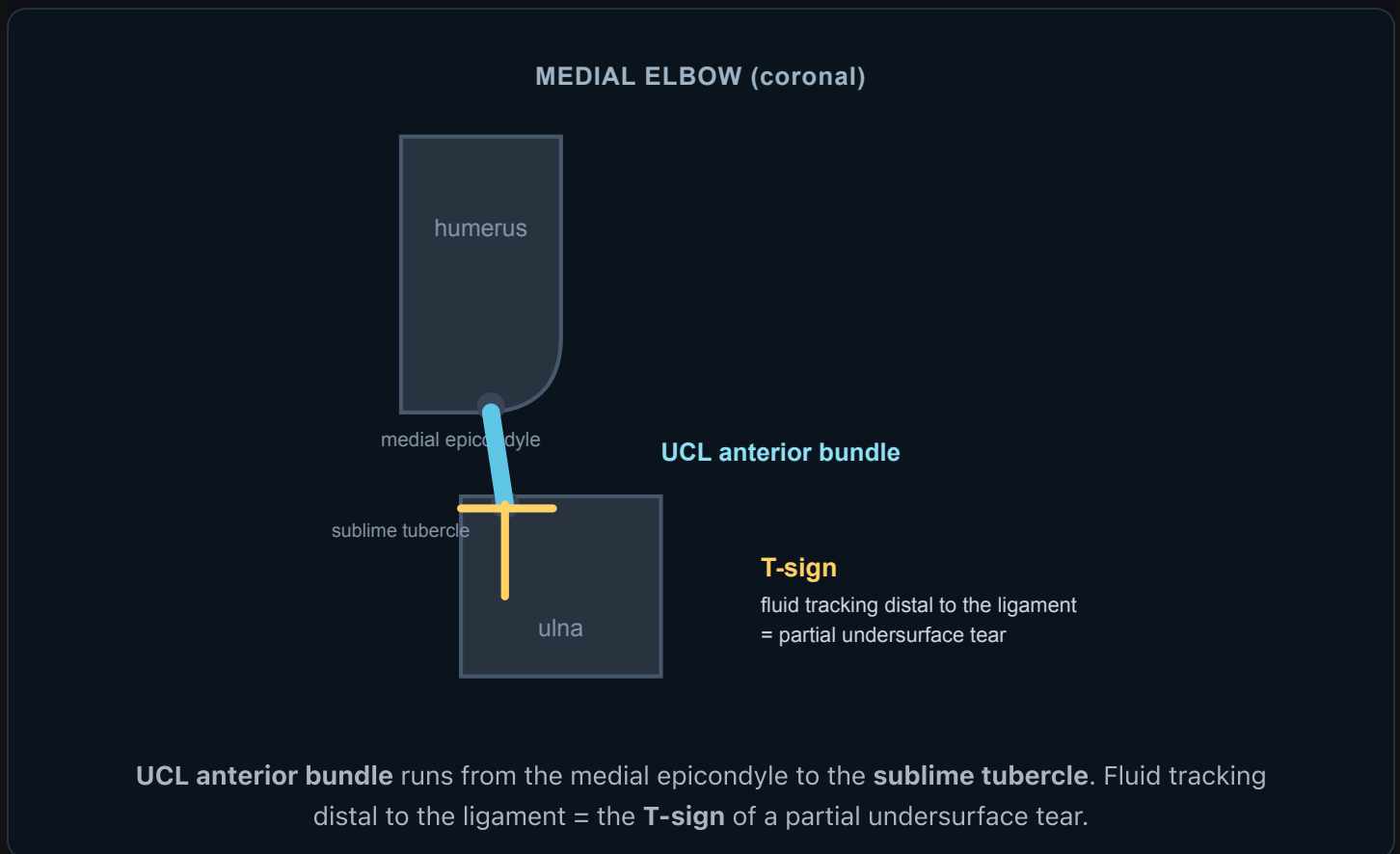

KEY POINTS UCL

- The **anterior bundle** is the key valgus stabilizer (the posterior bundle and transverse band contribute little).
- It attaches distally at the **sublime tubercle** of the coronoid; failure here is the overhead-throwing athlete's nemesis.
- A **T-sign** = contrast or fluid tracking distal to the ligament along the sublime tubercle = **partial undersurface (deep) tear**, even when the proximal fibers look intact.

? QUIZ On a coronal image, the anterior bundle of the UCL should attach where, and what does fluid tracking past that point indicate?

? QUIZ A 22-year-old pitcher has medial elbow pain. Which UCL bundle do you scrutinize, and on which sequence is the T-sign best seen?

Rapid review

? QUIZ Lateral epicondylitis ("tennis elbow") involves degeneration of which specific tendon, and where does it originate?

? QUIZ Medial epicondylitis ("golfer's elbow") affects which tendon group?

? QUIZ A thrower with a chronic complete UCL tear develops valgus extension overload. What bony lesion do you expect, and where?

? QUIZ Which ligament, when torn, produces posterolateral rotatory instability, and what is the eponymous test?

? QUIZ A weightlifter feels a "pop" with a retracted anterior arm mass. What ruptured, and what structure may mask retraction?

! PITFALL Do not call every anterior signal abnormality a biceps tear. Confirm the radial tuberosity footprint and assess the lacertus fibrosus; a partial tear with intact lacertus is easily over- or under-called.

? QUIZ How do you distinguish a true capitellar osteochondritis dissecans from the normal pseudodeflect of the capitellum?

? QUIZ What features on MRI suggest an unstable capitellar OCD fragment?

? QUIZ A 9-year-old gymnast has diffuse capitellar marrow change without a discrete fragment. What is the likely diagnosis?

? QUIZ Medial elbow paresthesias into the small finger with a flattened nerve at the retrocondylar groove — what and where?

? QUIZ Pure motor weakness of finger/thumb extension with sparing of wrist extension and no sensory loss localizes to which nerve at which landmark?

! PITFALL PIN syndrome spares sensation and wrist extension (ECRL is innervated proximally); do not confuse it with lateral epicondylitis even though pain overlaps over the radial tunnel.

? QUIZ What is the ossification order of the pediatric elbow centers (CRITOE), and why does it matter?