

(a)

Axial CT slice without
visible nodules



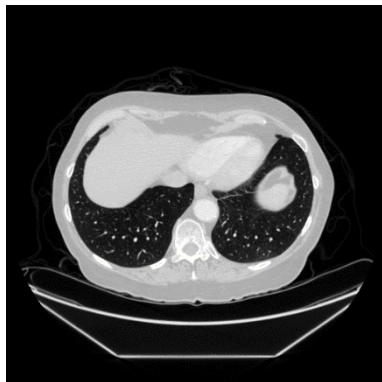

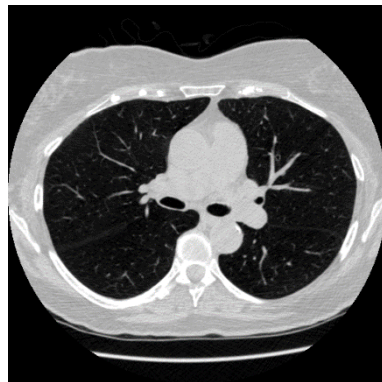

(b)

Axial CT slice showing
a lung nodule
(indicated by arrow)

