

# Alzheimer Detection Report

## Patient Details

Name: Shubham

Age: 40

Gender: Male

Contact: 9999999999

MRI scan:

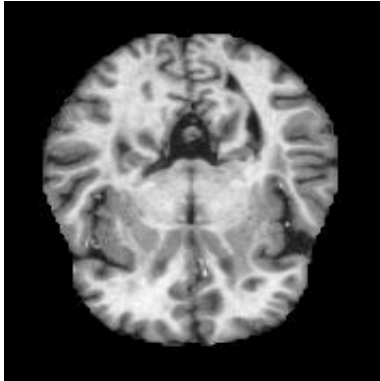

**Prediction for Alzheimer: Non Demented**

**Congratulations! There is no sign of demetia in your MRI.**