A**Transabdominal ultrasound (HoLEP-relevant)**

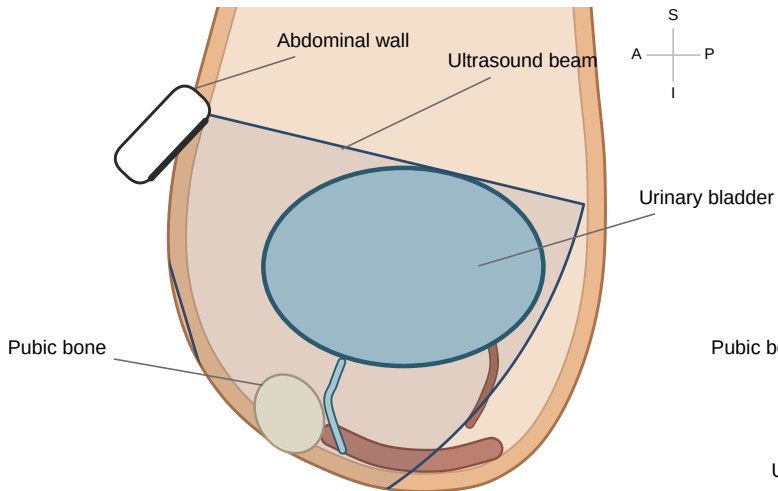

Broad transabdominal view of the distended bladder

B**Transperineal ultrasound (PFUS1)**

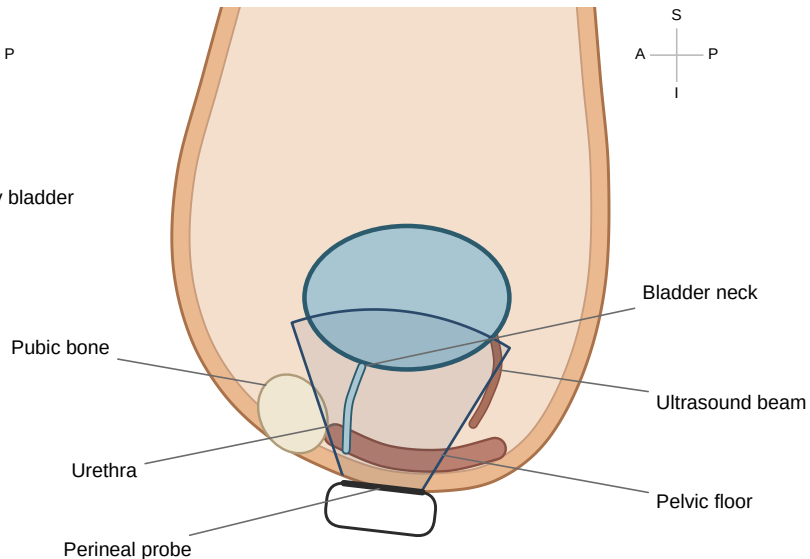

Midsagittal pelvic-floor view during Valsalva

Acquisition and anatomical domain shift

Different probe path, field of view, anatomical target, and image appearance