Acetabular version (anteversion)

Transverse slice — anterior is up



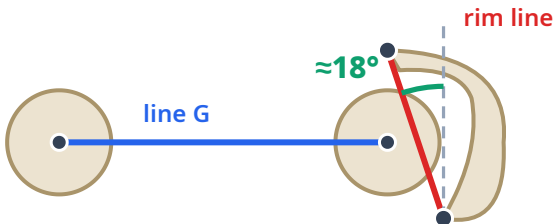

anterior ↑ posterior ↓

Rim line vs the perpendicular to the inter-head line.