CCD angle (neck-shaft)

Coronal plane — femoral neck axis vs shaft axis



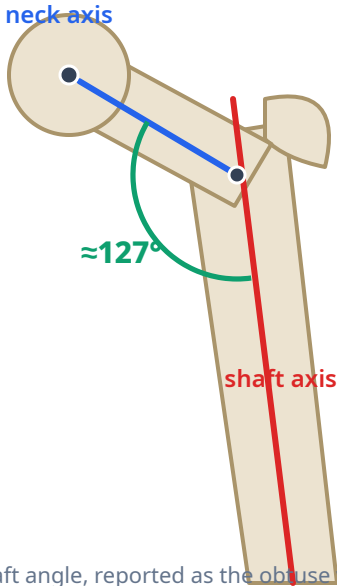

Neck-shaft angle, reported as the obtuse value.