Center-edge (CE) angle of Wiberg

Coronal plane — lateral acetabular coverage



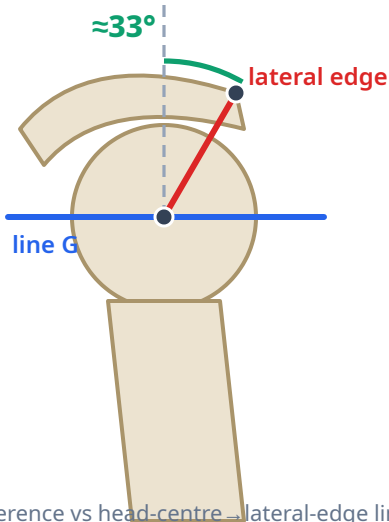

Vertical reference vs head-centre – lateral-edge line.