Femoral torsion (anteversion)

Transverse plane — neck axis vs posterior condylar line



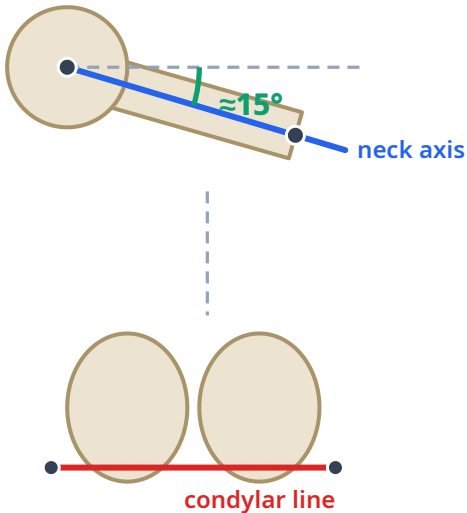

Neck axis vs posterior condylar line, transverse plane.