Knee rotation angle

Transverse plane — femoral vs tibial condylar line



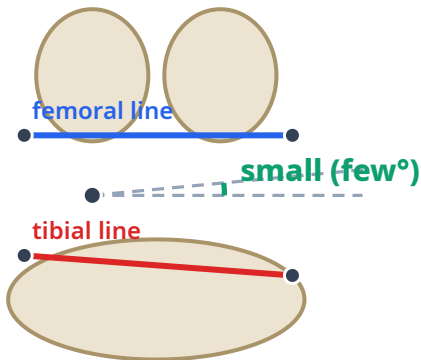

Femoro-tibial rotational mismatch; near-parallel in extension.