Subchondral distance (hip joint space)

Rays from the femoral head centre through the joint space



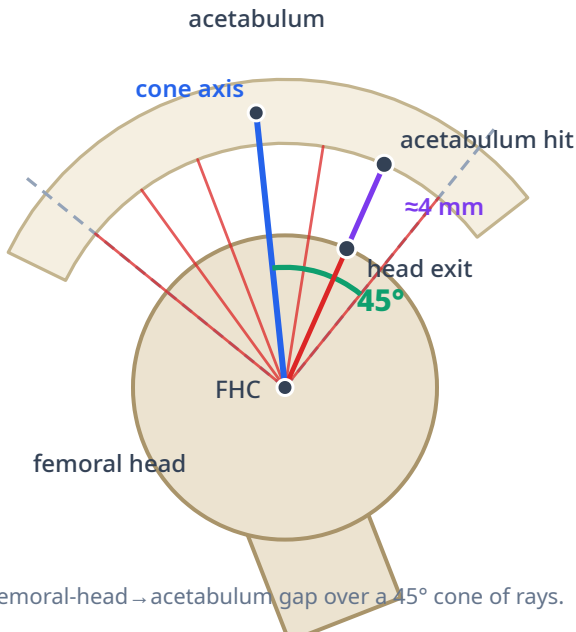

Mean femoral-head → acetabulum gap over a 45° cone of rays.