Tibial torsion

Transverse plane — proximal condylar vs malleolar line



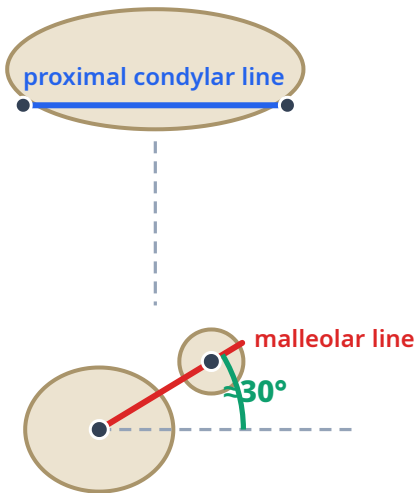

Proximal condylar vs distal trans-malleolar line.