

X-ray + GT

AEP

+ RQP

+ RQP + DHS

Pneumonia
"widespread
extensive air space
opacities"
RQP drops:
widespread,
extensive



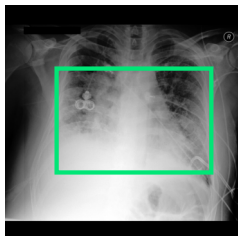

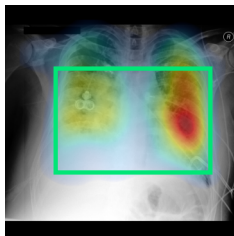

IoU 0.209

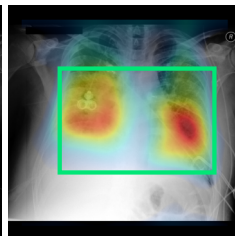

IoU 0.440

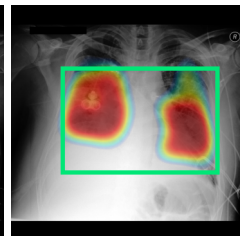

IoU 0.656

Pleural effusion
"small bilateral
pleural effusions"
RQP drops: small



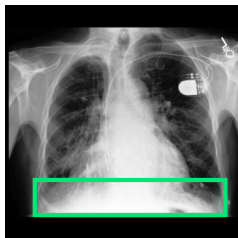

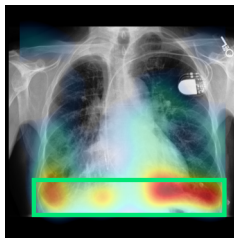

IoU 0.307

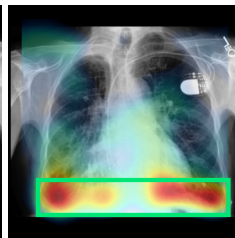

IoU 0.447

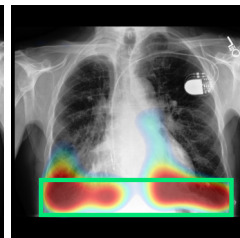

IoU 0.474

Cardiomegaly
"cardiac silhouette
is mildly enlarged"
RQP drops: mildly



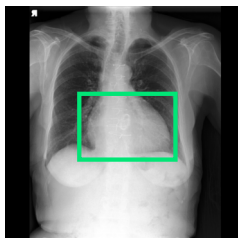

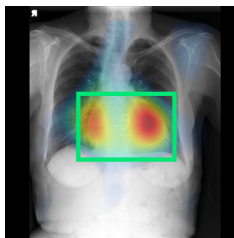

IoU 0.324



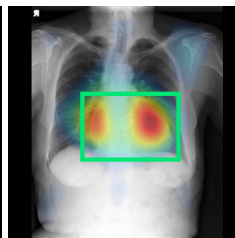

IoU 0.321



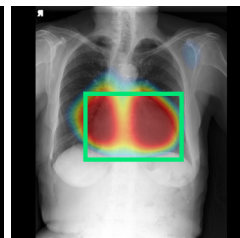

IoU 0.708

