

**Summit Orthopedic Associates**  
Anita Patel, MD · Spine · 300 Summit Blvd, Lakeside, ST 90311

Patient # SOA-48812

Patient: Dana Whitfield

DOB: 01/09/1984

New Patient Registration

|                  |                                                               |
|------------------|---------------------------------------------------------------|
| Name             | Dana Whitfield                                                |
| DOB              | 01/09/1984                                                    |
| Address          | 2417 Maple Ridge Ct, Lakeside, ST 90318                       |
| Phone            | (555) 318-4420                                                |
| Employer         | Lakeside Unified School District — Administrative Coordinator |
| Referred by      | Kevin Ames, DC                                                |
| Reason for visit | Neck pain into the right arm since a car accident 03/14/2026  |

## Summit Orthopedic Associates

Anita Patel, MD · Spine · 300 Summit Blvd, Lakeside, ST 90311

Patient # SOA-48812

**Patient:** Dana Whitfield

**DOB:** 01/09/1984

## Patient Questionnaire (1 of 2)

**Where is your pain?** Neck, right shoulder, right arm to the thumb.

**When did it start?** 03/14/2026 — I was rear-ended.

**Rate your pain today (0–10):** 5

**What makes it worse?** Computer work, looking up, carrying my son.

**Summit Orthopedic Associates**  
Anita Patel, MD · Spine · 300 Summit Blvd, Lakeside, ST 90311

Patient # SOA-48812

Patient: Dana Whitfield

DOB: 01/09/1984

Patient Questionnaire (2 of 2) — Past History

**Prior injuries to the neck or back?** “Low back strain in January 2025 from lifting boxes — got better after 3 chiropractor visits.” No prior neck injury.

**Surgeries:** none. **Other conditions:** none.

## Summit Orthopedic Associates

Anita Patel, MD · Spine · 300 Summit Blvd, Lakeside, ST 90311

Patient # SOA-48812

**Patient:** Dana Whitfield

**DOB:** 01/09/1984

## Pain Diagram

Mark where you feel symptoms.



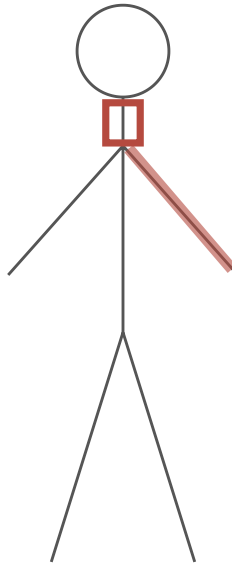

Patient marked: neck, R shoulder, R arm (tingling) to thumb/index finger.

**Summit Orthopedic Associates**  
Anita Patel, MD · Spine · 300 Summit Blvd, Lakeside, ST 90311

Patient # SOA-48812

Patient: Dana Whitfield

DOB: 01/09/1984

Medications & Allergies

| Medication      | Dose   | How often            |
|-----------------|--------|----------------------|
| Ibuprofen       | 800 mg | As needed            |
| Cyclobenzaprine | 10 mg  | At bedtime as needed |

Allergies: none known.

## Summit Orthopedic Associates

Anita Patel, MD · Spine · 300 Summit Blvd, Lakeside, ST 90311

Patient # SOA-48812

**Patient:** Dana Whitfield

**DOB:** 01/09/1984

## Review of Systems

☐ Fever ☐ Weight loss ☒ Neck pain ☒ Arm tingling (R) ☐ Weakness ☐ Bladder/bowel changes ☒ Headaches  
(improving) ☐ Chest pain ☐ Shortness of breath

**Summit Orthopedic Associates**  
Anita Patel, MD · Spine · 300 Summit Blvd, Lakeside, ST 90311

Patient # SOA-48812

Patient: Dana Whitfield

DOB: 01/09/1984

Consent to Evaluate and Treat

I consent to evaluation and treatment by Summit Orthopedic Associates.

Dana Whitfield · 04/20/2026

**Summit Orthopedic Associates**  
Anita Patel, MD · Spine · 300 Summit Blvd, Lakeside, ST 90311

Patient # SOA-48812

Patient: Dana Whitfield

DOB: 01/09/1984

Notice of Privacy Practices — Acknowledgment

I acknowledge receiving the Notice of Privacy Practices.

Dana Whitfield · 04/20/2026

**Summit Orthopedic Associates**  
Anita Patel, MD · Spine · 300 Summit Blvd, Lakeside, ST 90311

Patient # SOA-48812

Patient: Dana Whitfield

DOB: 01/09/1984

Financial Policy

Copays are due at the time of service. Your insurance plan is billed for covered services.

Dana Whitfield · 04/20/2026

**Summit Orthopedic Associates**  
Anita Patel, MD · Spine · 300 Summit Blvd, Lakeside, ST 90311

Patient # SOA-48812

Patient: Dana Whitfield

DOB: 01/09/1984

Insurance Card (copy)

**BlueHarbor Health — PPO**  
Member: Dana Whitfield · ID BHH-448120937 · Group 40917

## Summit Orthopedic Associates

Anita Patel, MD · Spine · 300 Summit Blvd, Lakeside, ST 90311

Patient # SOA-48812

**Patient:** Dana Whitfield

**DOB:** 01/09/1984

## Consultation — 04/20/2026 · Anita Patel, MD

**HPI:** 42 y/o F rear-ended 03/14/2026. Neck pain 5/10 radiating to the R arm with tingling in the R thumb and index finger. Chiropractic care 3x/week since 03/17 with partial improvement.

Summit Orthopedic Associates

Anita Patel, MD · Spine · 300 Summit Blvd, Lakeside, ST 90311

Patient # SOA-48812

Patient: Dana Whitfield

DOB: 01/09/1984

Consultation — Examination

**Exam:** Spurling test positive on the R. Decreased sensation R C6 dermatome. Biceps reflex 1+ R, 2+ L. Strength 5/5 except R wrist extension 4+/5.

Summit Orthopedic Associates

Anita Patel, MD · Spine · 300 Summit Blvd, Lakeside, ST 90311

Patient # SOA-48812

Patient: Dana Whitfield

DOB: 01/09/1984

Consultation — Imaging

**Imaging:** MRI 03/30/2026 personally reviewed — 3 mm central disc protrusion at C5-6 with mild R foraminal narrowing, correlating with symptoms.

**Summit Orthopedic Associates**  
Anita Patel, MD · Spine · 300 Summit Blvd, Lakeside, ST 90311

Patient # SOA-48812

Patient: Dana Whitfield

DOB: 01/09/1984

Consultation — Assessment & Plan

**Assessment:** C5-6 disc protrusion with right C6 radiculopathy (M50.122). **Plan:** continue therapy; refer to pain management for a C5-6 epidural steroid injection if no improvement.

**Causation:** Within a reasonable degree of medical probability, the C5-6 injury is causally related to the 03/14/2026 MVC. Her January 2025 low back strain resolved and is unrelated to her current cervical condition.

Anita Patel, MD

## Summit Orthopedic Associates

Anita Patel, MD · Spine · 300 Summit Blvd, Lakeside, ST 90311

Patient # SOA-48812

**Patient:** Dana Whitfield

**DOB:** 01/09/1984

## Follow-up — 08/21/2026 · Anita Patel, MD

Neck pain 3/10, intermittent; R arm tingling rare since the C5-6 ESI on 07/10/2026 at Bayside Pain Management. Exam: Spurling negative; sensation intact.

Summit Orthopedic Associates

Anita Patel, MD · Spine · 300 Summit Blvd, Lakeside, ST 90311

Patient # SOA-48812

Patient: Dana Whitfield

DOB: 01/09/1984

Follow-up — Assessment

**Assessment:** C5-6 disc protrusion with R C6 radiculopathy, improved. **Patient has reached maximum medical improvement (MMI).**

**Future care:** up to two additional C5-6 interlaminar epidural steroid injections over the next 24 months if symptoms recur, estimated at \$3,900.00 each.

**Summit Orthopedic Associates**  
Anita Patel, MD · Spine · 300 Summit Blvd, Lakeside, ST 90311

Patient # SOA-48812

**Patient:** Dana Whitfield

**DOB:** 01/09/1984

**Follow-up — Plan**

Home exercise program; ergonomic workstation; follow up as needed.

Anita Patel, MD

## Summit Orthopedic Associates

Anita Patel, MD · Spine · 300 Summit Blvd, Lakeside, ST 90311

Patient # SOA-48812

**Patient:** Dana Whitfield

**DOB:** 01/09/1984

## Referral — 04/20/2026

To: Bayside Pain Management (Luis Romero, MD).

Reason: C5-6 disc protrusion with R C6 radiculopathy; consider C5-6 ESI if symptoms persist despite conservative care.

Anita Patel, MD