Alzheimer MRI Screening Report

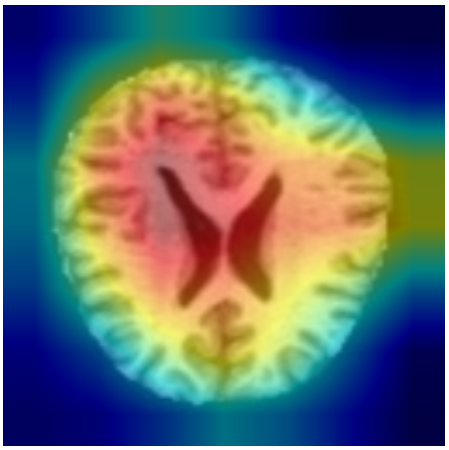
Patient: QWERT (ALZ-13FC0A) | Case: CASE-1793715166-FDFC | Date: 2026-11-03

Predicted stage: VeryMildDemented (99.8%)

NonDemented	0.2%
VeryMildDemented	99.8%
MildDemented	0.0%
ModerateDemented	0.0%



Input MRI



Grad-CAM heatmap

Brain region contributing most: ventricular / central

Reason for detection

The model classified this scan as VeryMildDemented with high confidence (99.8%) because its attention was concentrated in the central region near the ventricles. This is consistent with subtle, early structural changes, which is a pattern typically seen in verymilddemented cases.

Summary

The model predicts a high confidence in the patient's current stage as VeryMildDemented.

Imaging findings

The model's prediction is consistent with the patient's current stage as VeryMildDemented, with a high confidence level of 99.8%. The probabilities suggest a strong likelihood of VeryMildDemented (99.8%) and a low likelihood of NonDemented (0.2%).

Interpretation

The model's prediction is consistent with the patient's current clinical status. However, the result should be treated with caution due to the high confidence level, which may indicate overfitting or other issues.

Trend

The patient's trend shows no significant change in stage over the past scan, with the stage remaining VeryMildDemented. This is consistent with the model's prediction of an unchanged trend.

Limitations

The model's high confidence level may be influenced by overfitting or other biases. The result should be treated cautiously and considered in conjunction with other clinical information.

Suggested next steps

- Subtle early changes were flagged; discuss with a neurologist or memory clinic.
- Clinician-administered cognitive screening is commonly used to follow up.
- This is a model screening output; a qualified clinician must confirm any finding.

Status: pending. Educational AI-generated screening report. Not a medical device and not a diagnosis; must be reviewed by a qualified clinician.