

Dermatopathologie
inflammatoire

Approche à l'IF directe en pathologie inflammatoire

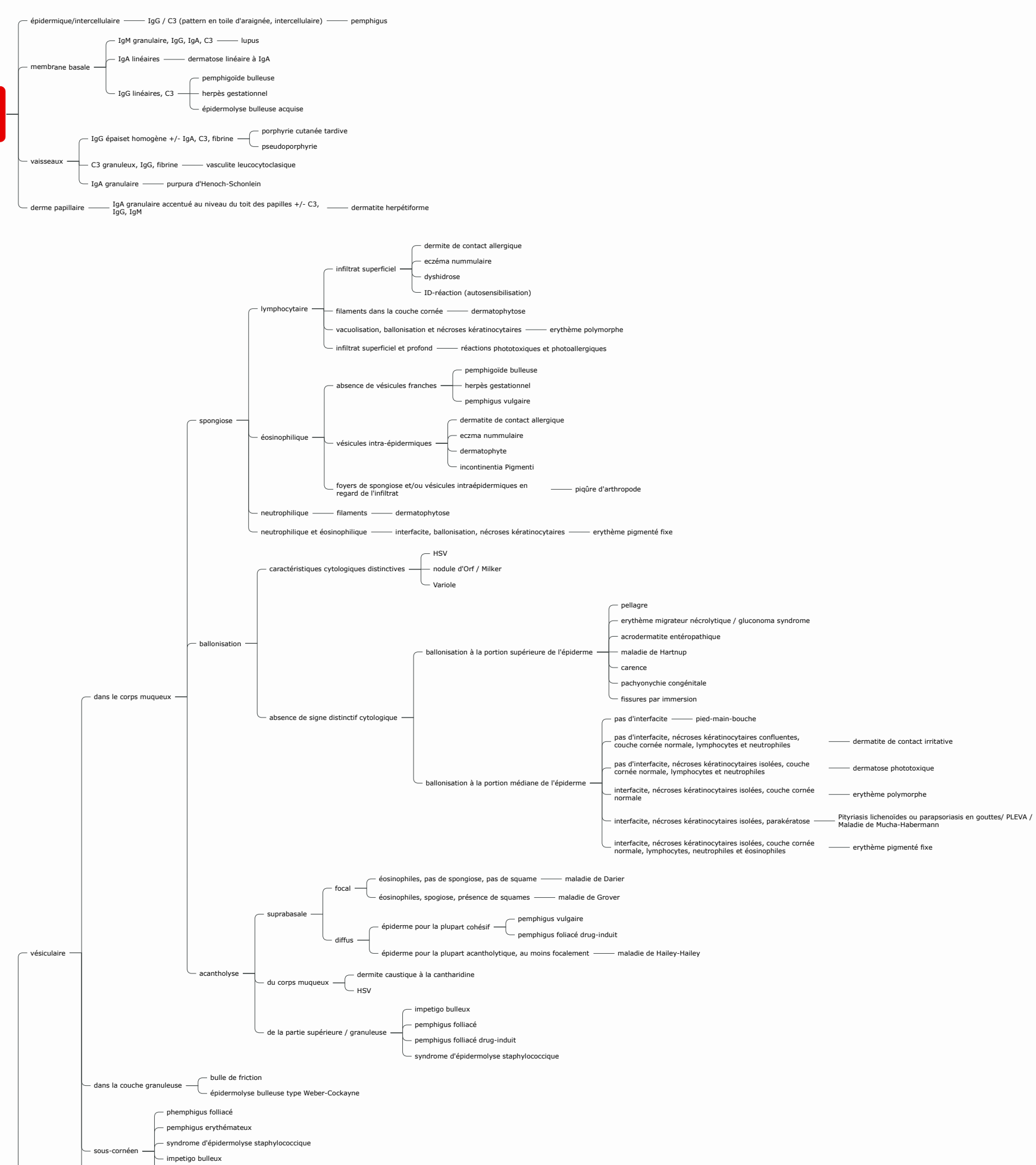

et/ou pustuleuse intra-épidermique

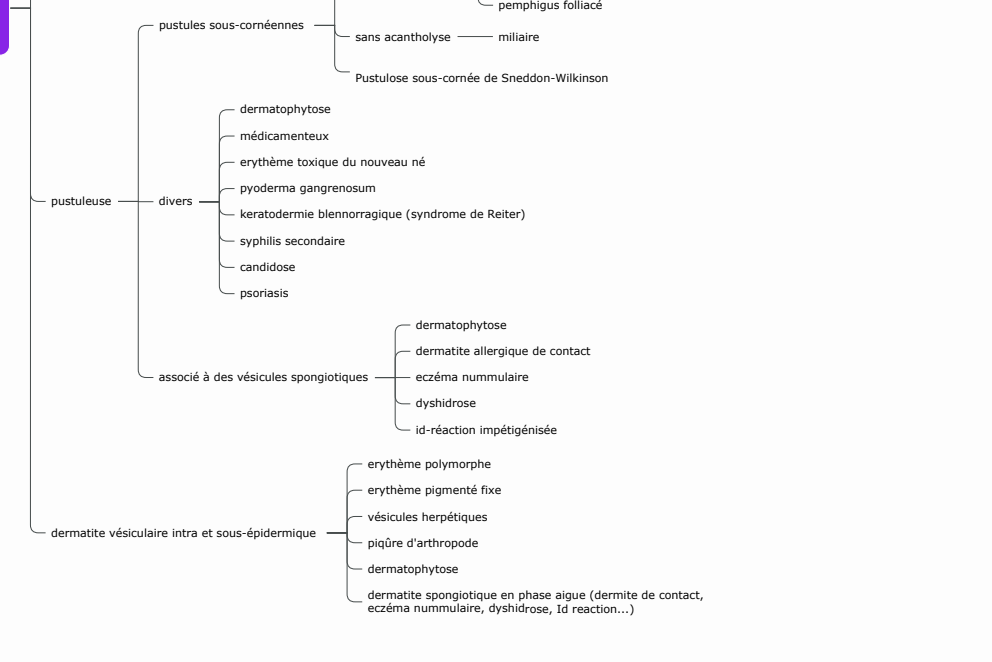Dermatite vésiculaire so
épidémique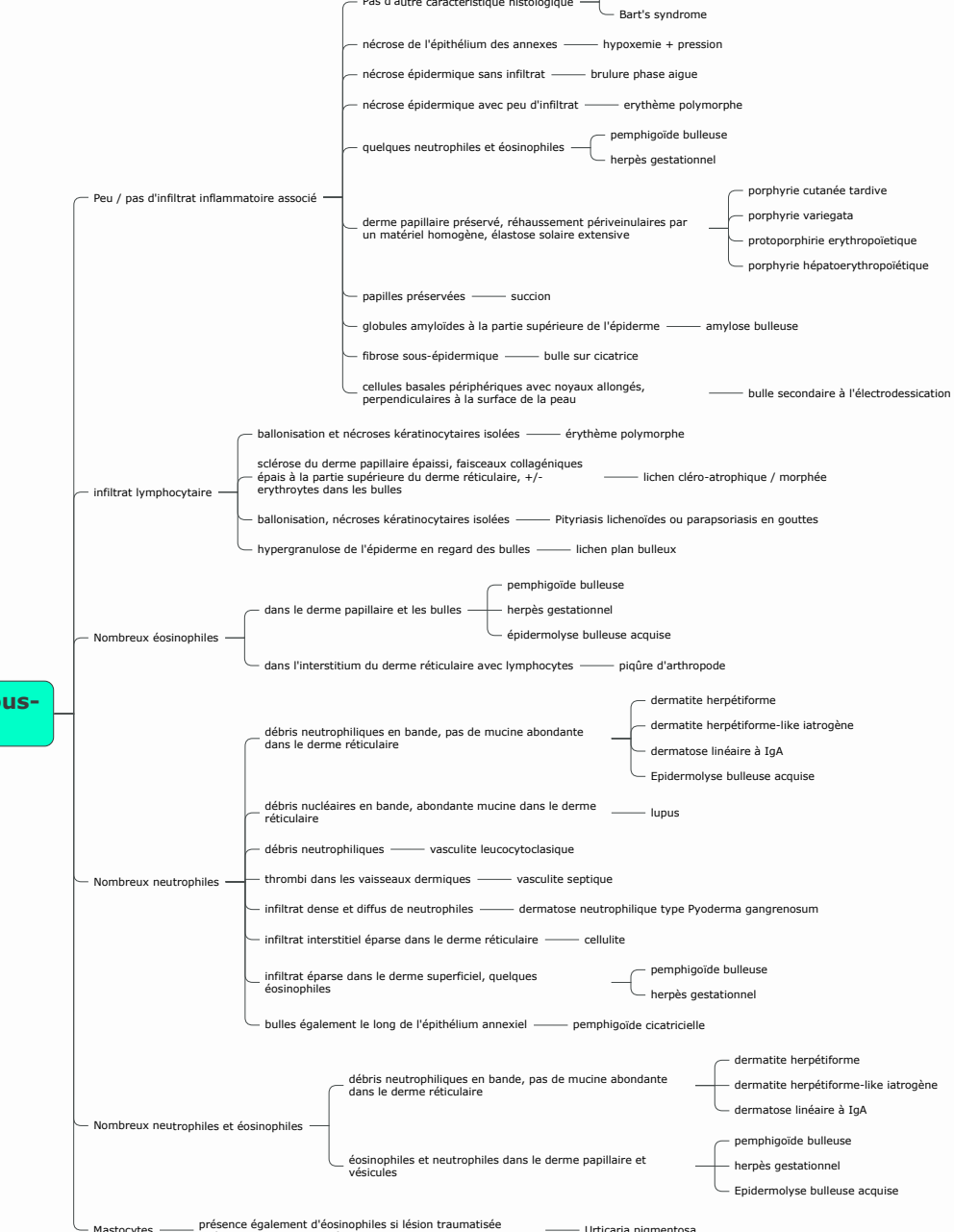

Dermatite périvasculaire

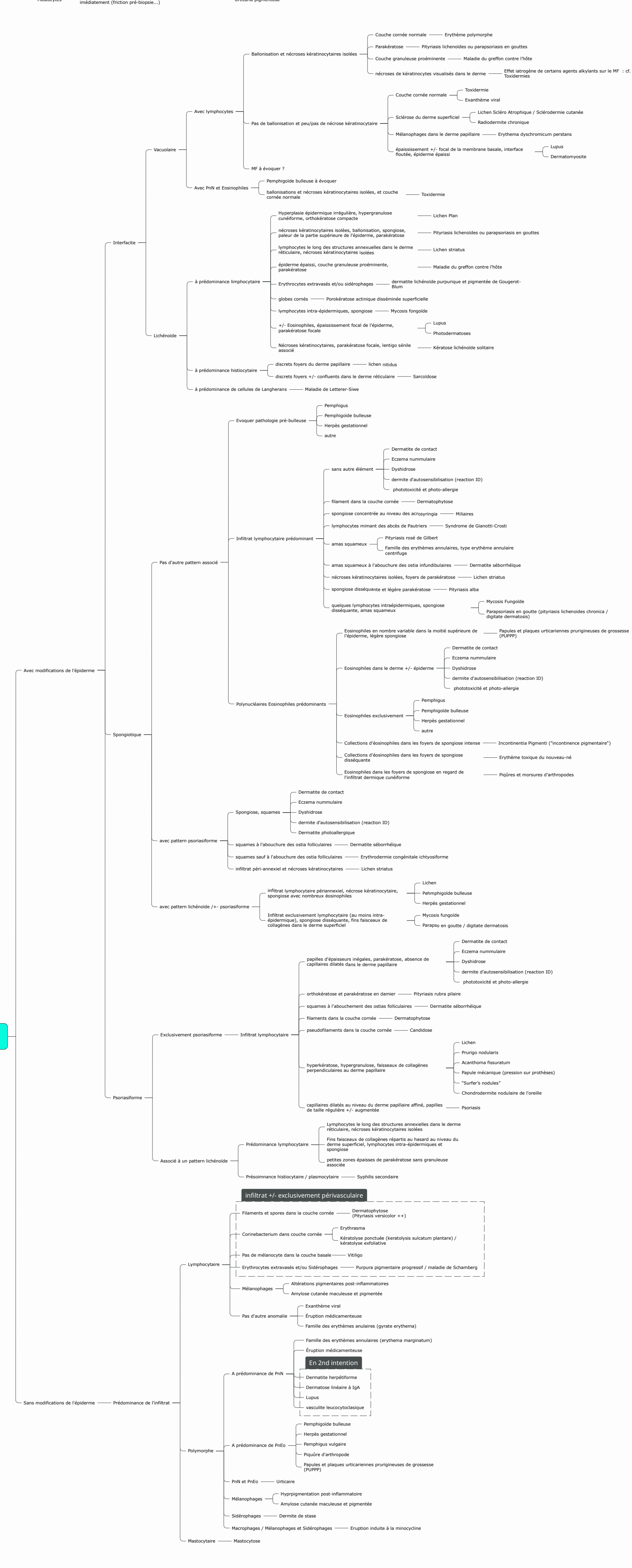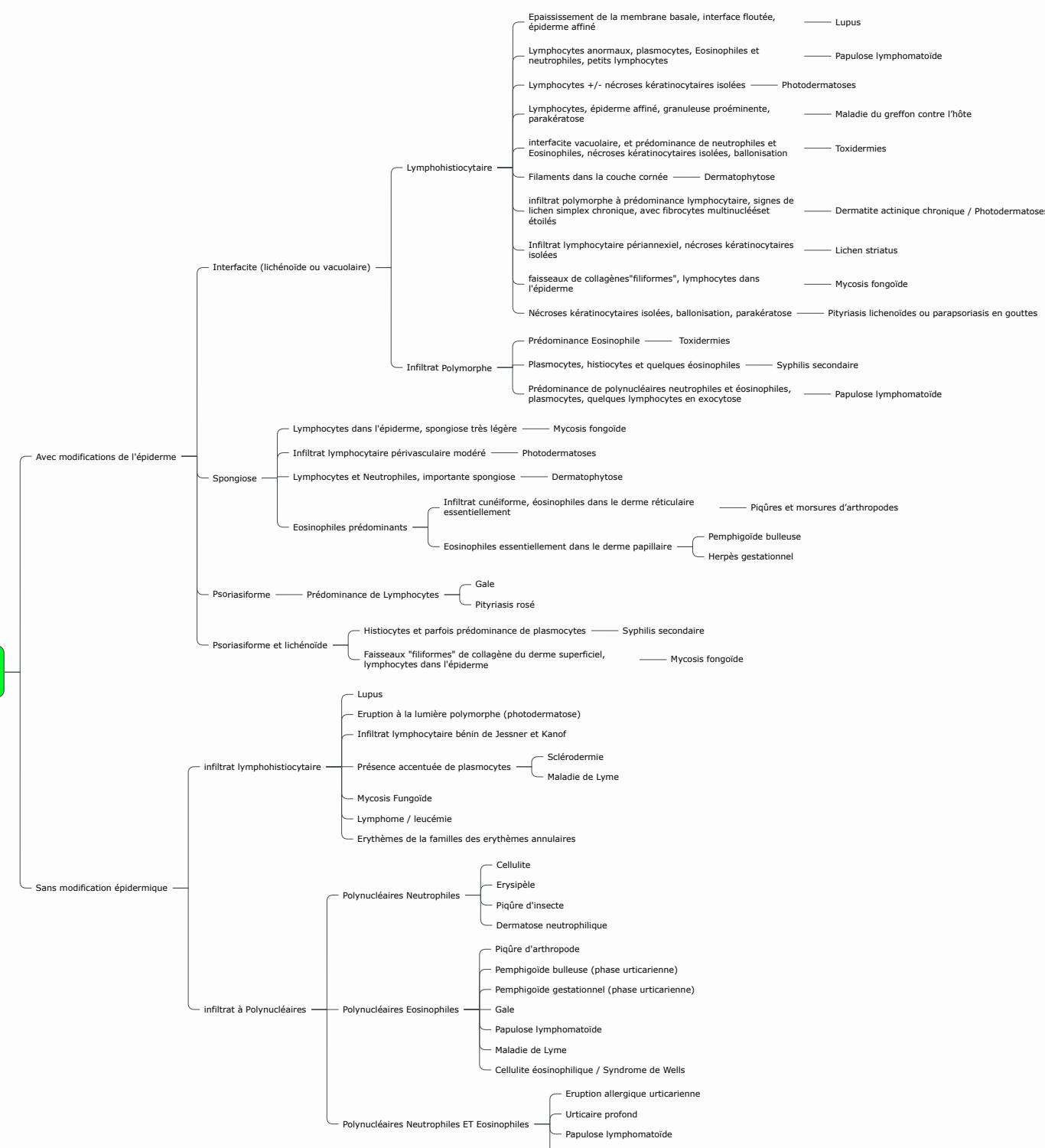

Alameda

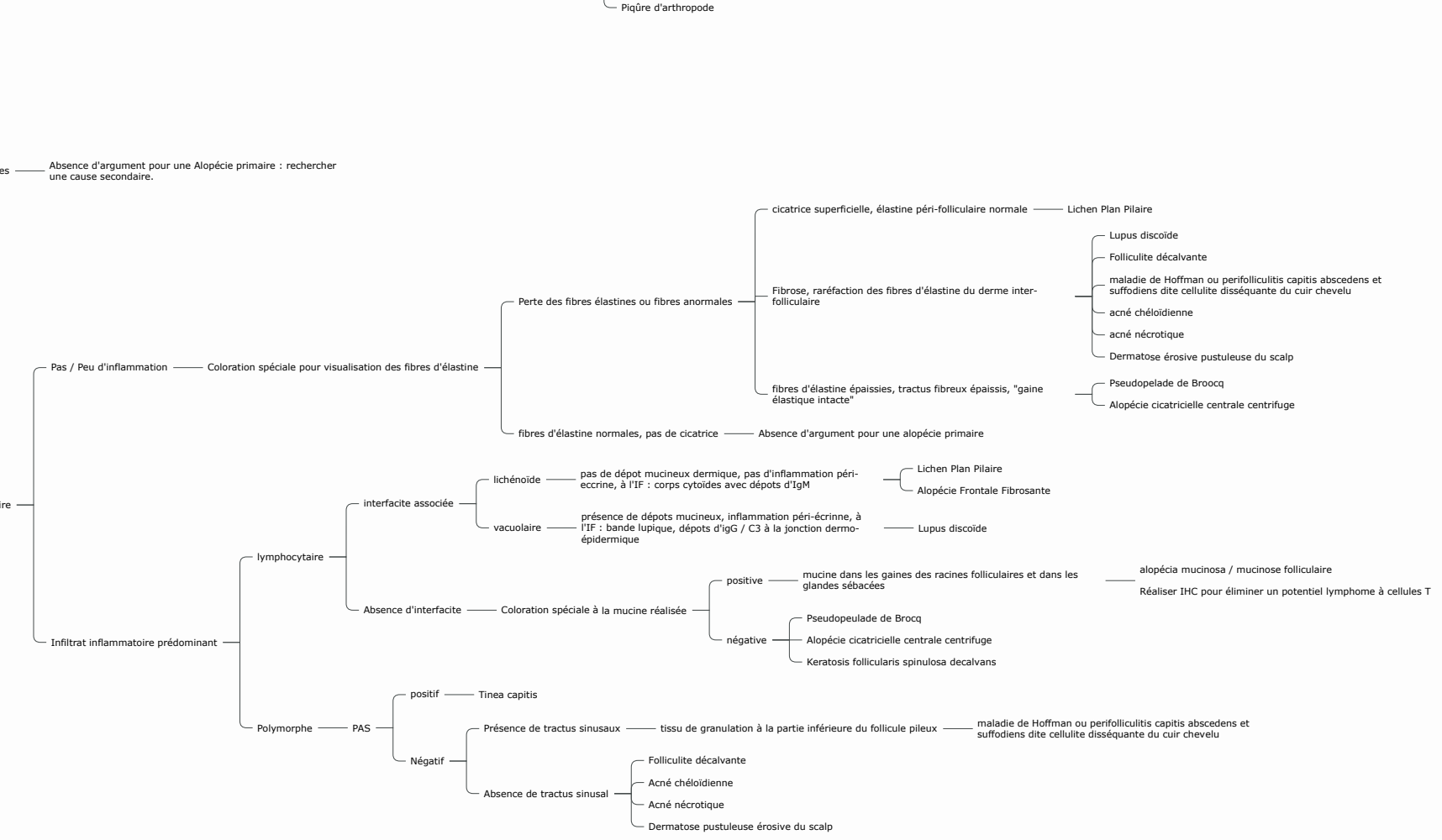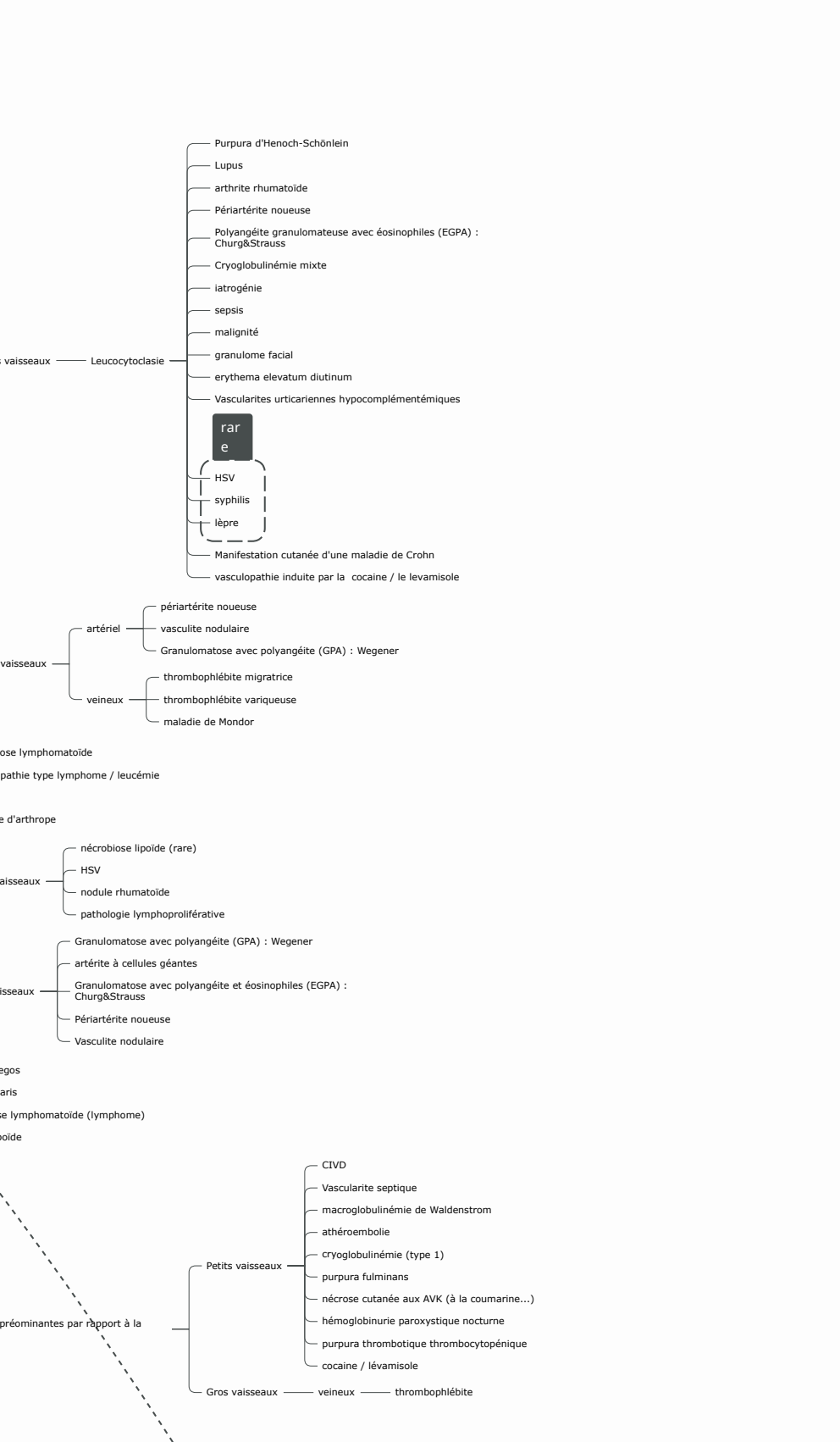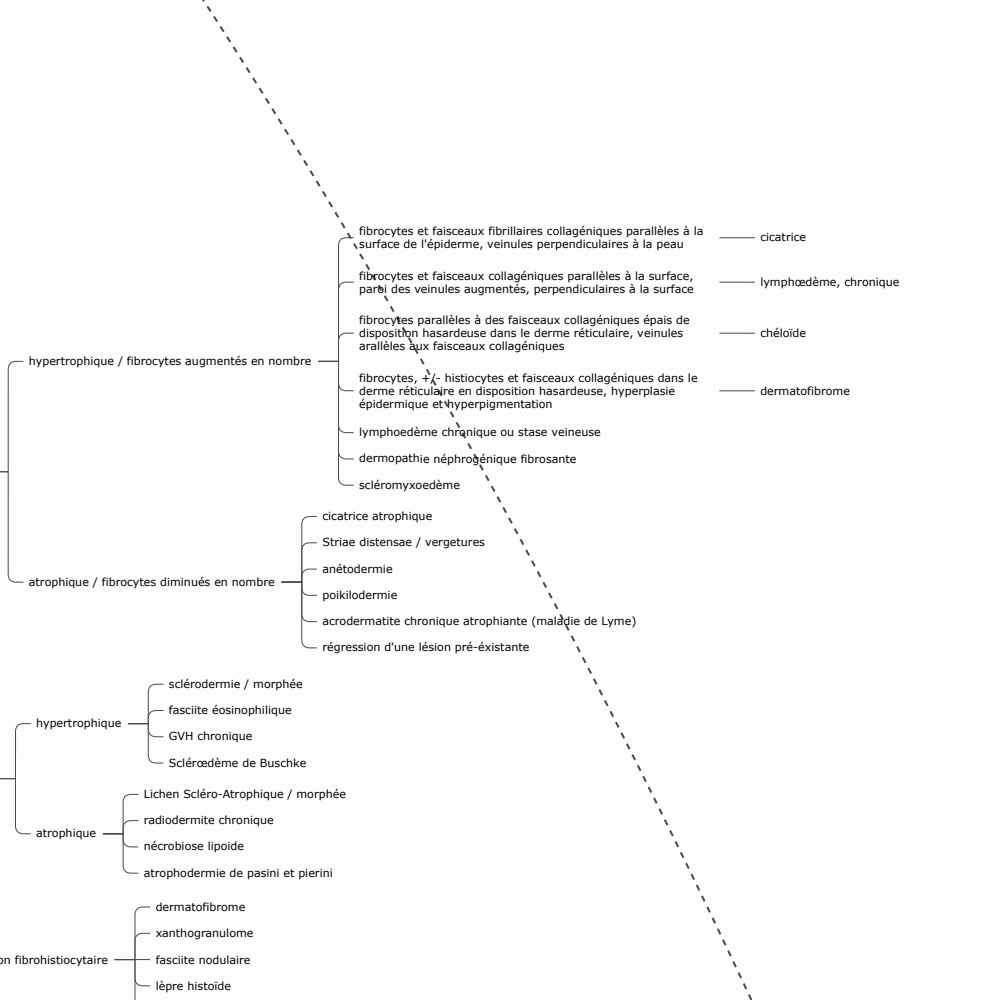

Dermatite nodulaire et / ou Diffuse

