

Ground truth

Mask R-CNN

YOLO11n-seg

SAM3 (GT-box prompt)

MONAI UNet

JML619-images\_\_frame\_35094



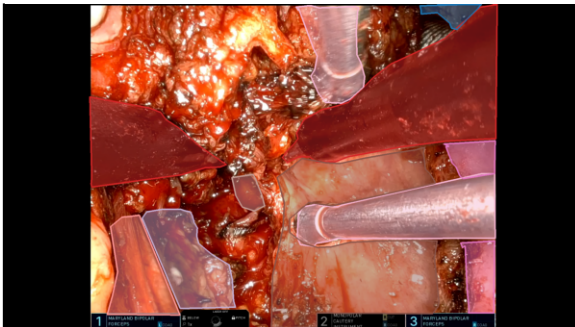

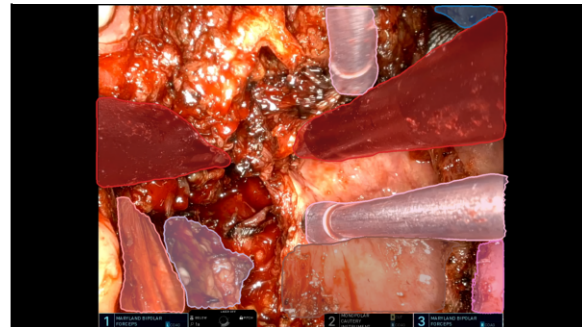

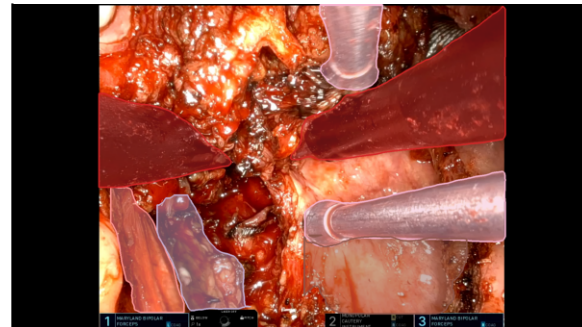

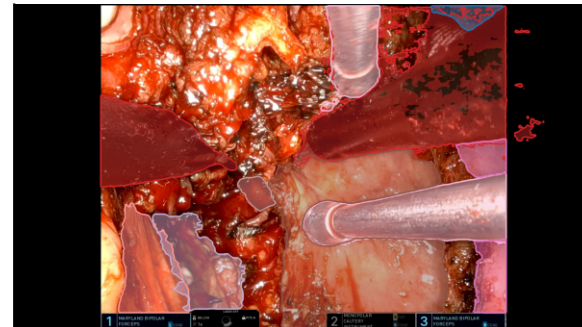

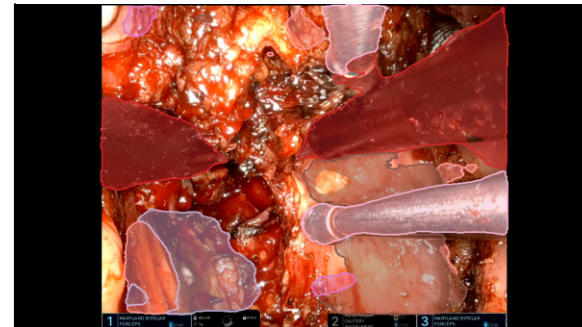

201-400-image\_\_frame\_00400



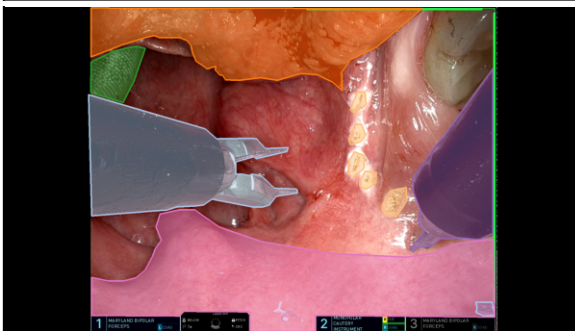

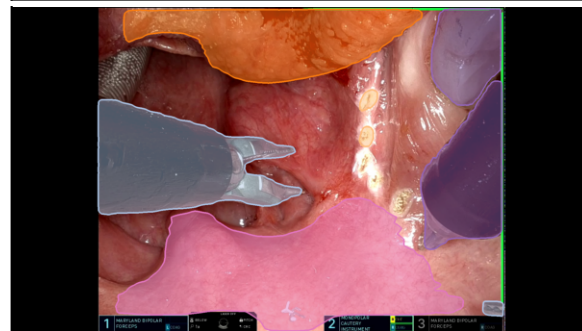

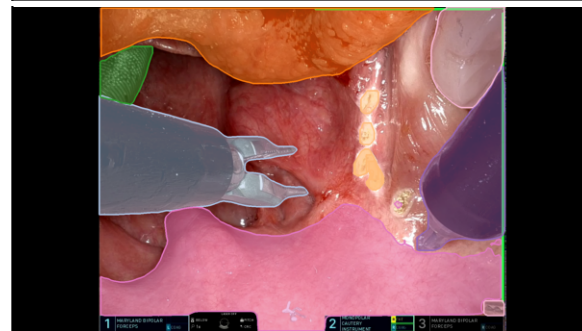

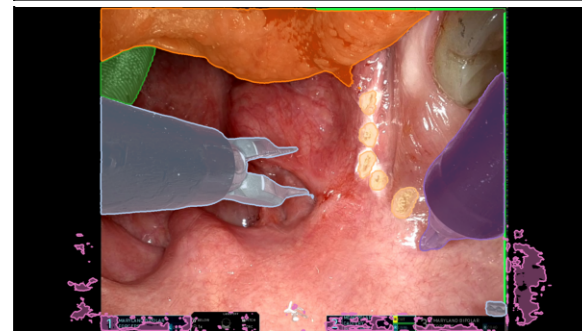

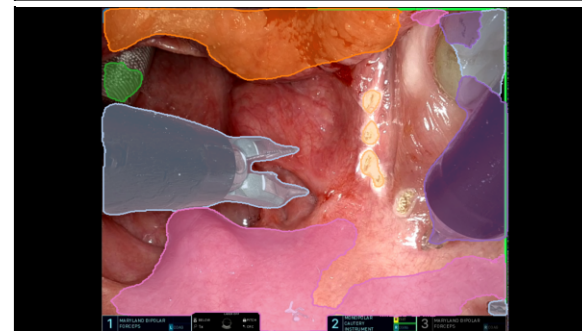

|                |     |                   |                         |                           |                     |         |
|----------------|-----|-------------------|-------------------------|---------------------------|---------------------|---------|
| base of tongue | bot | endotracheal tube | medial pterygoid muscle | parapharyngeal fat        | prevertebral fascia | suction |
| bipolar        | cut | maryland          | monopolar               | posterior pharyngeal wall | soft palate         |         |