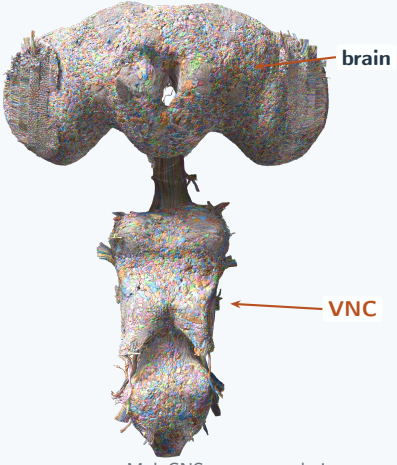
Fly brain and ventral nerve cord

Frontal view



MaleCNS source rendering

Lateral context



Orientation follows source visualization; no anatomical scale asserted