Anatomical Characteristics of Three Subtypes

**A. Relative Brain Regional Profiles
(ICV-Normalized)**



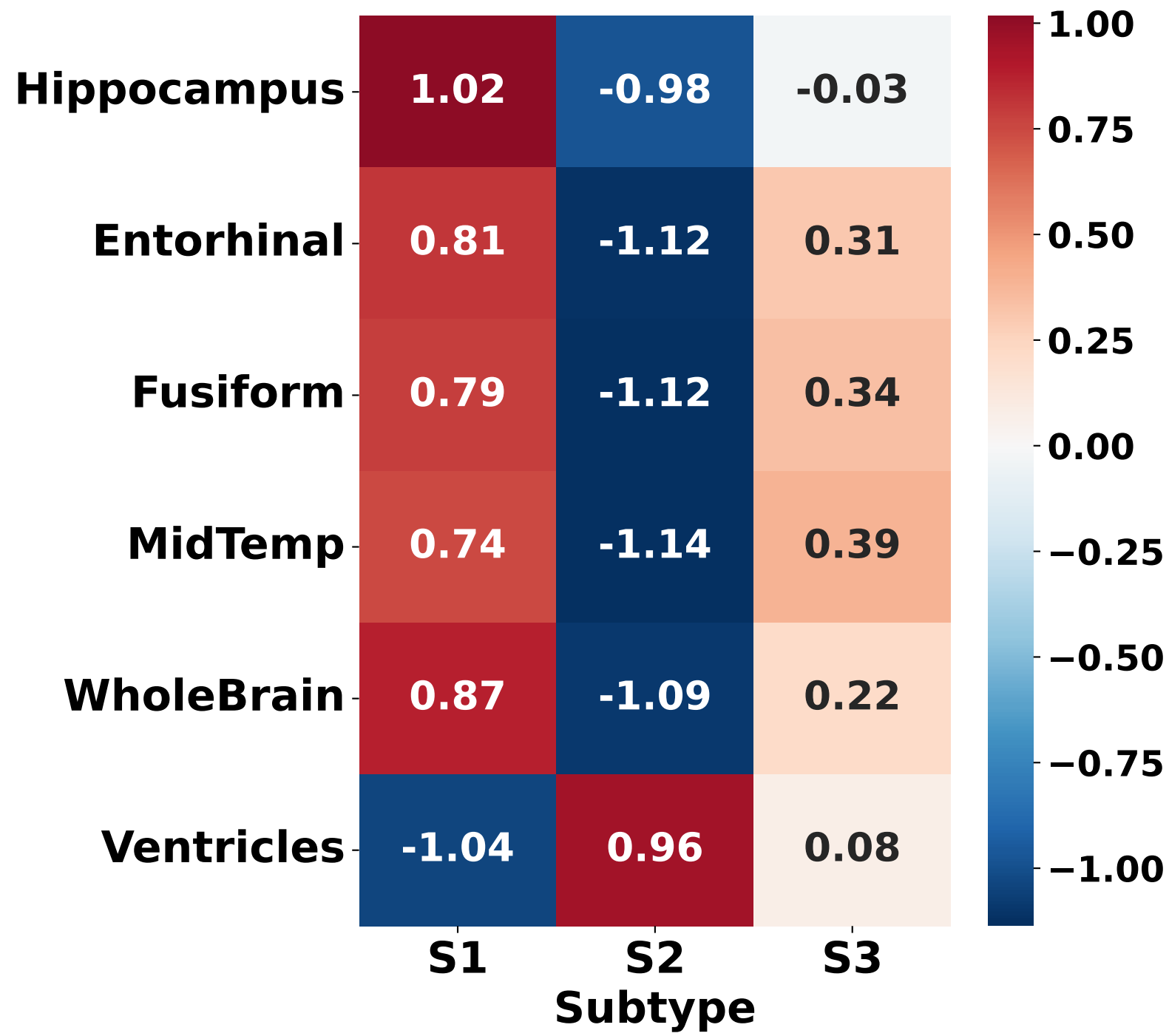

**B. Brain Volumes by Subtype
(ICV-Normalized)**



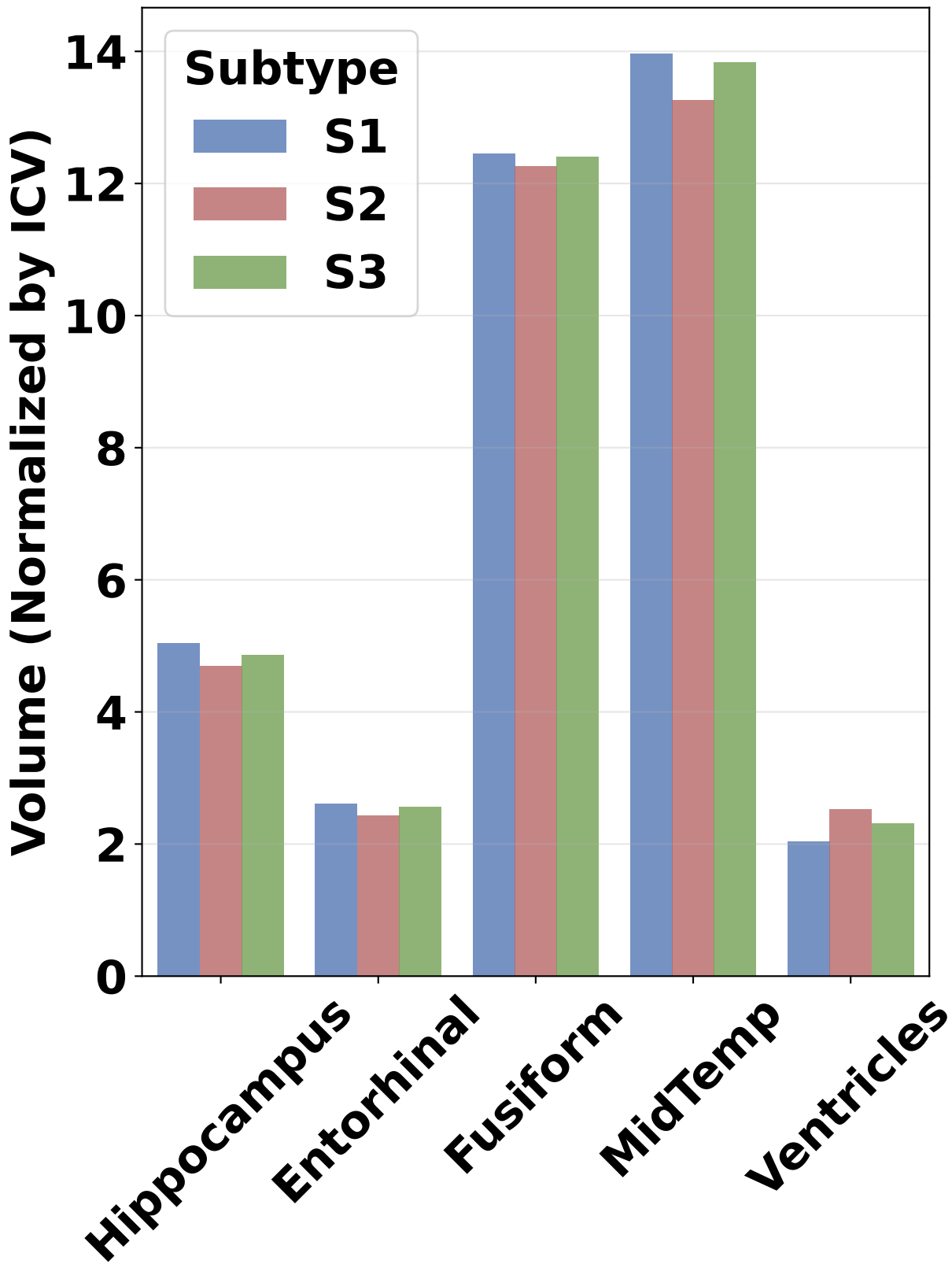

**C. Tissue Loss vs Ventricular Compensation
(Key AD Relationship)**

