Anatomical Characteristics of Three Subtypes

A. Brain Regional Profiles
(ICV-Normalized, Z-scored by Region)



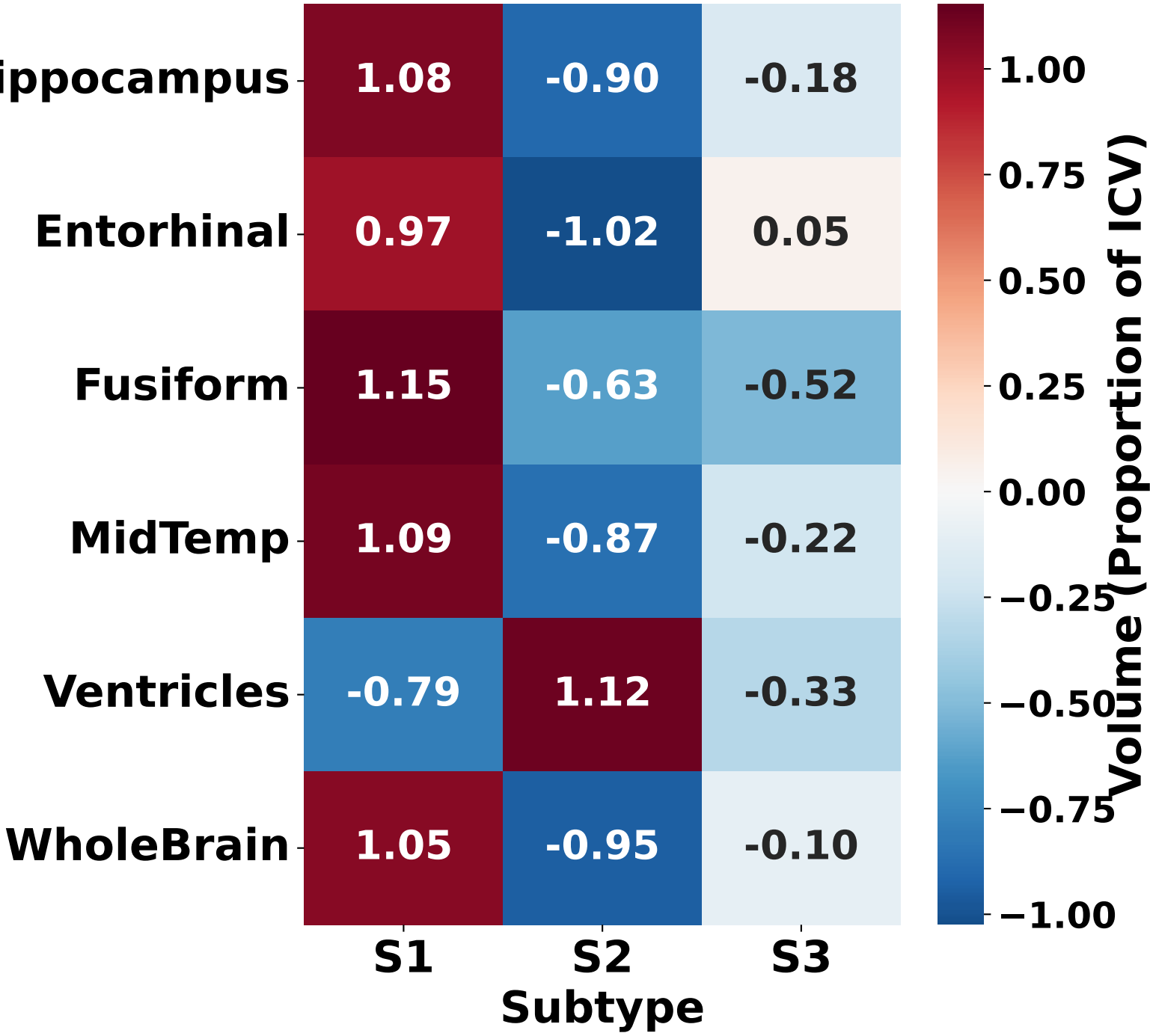

B. Regional Brain Volumes by Subtype
(ICV-Normalized)



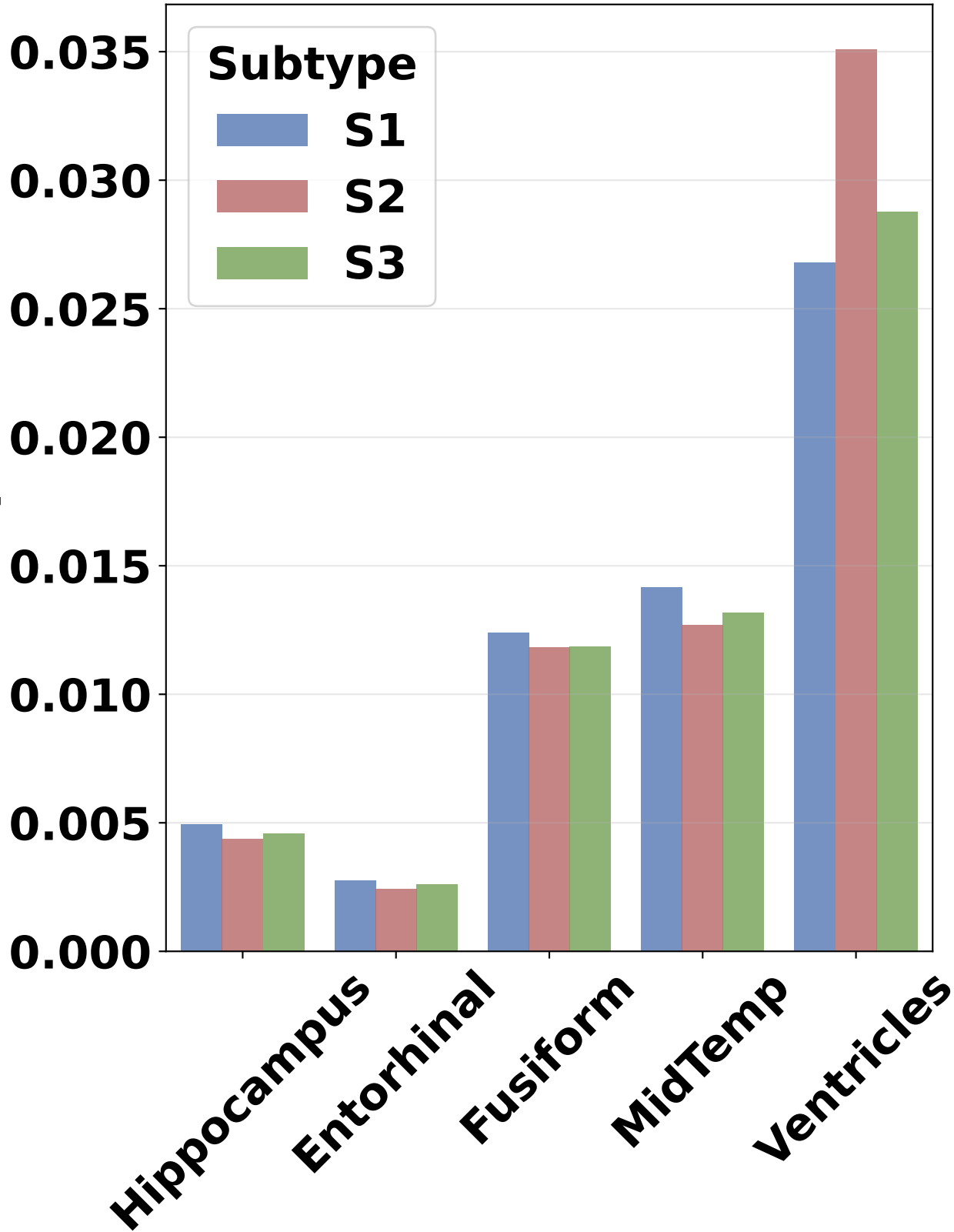

C. Tissue Loss vs Ventricular Expansion
(ICV-Normalized)

