

PROVISIONAL DIAGNOSIS AND TREATMENT

~~DEF (2594)~~ RA / month with blood reports

Next visit at

Vaxiflex at
Ty Continental

02/03/26

8:40 pm @

Temp - (K)

PR - 112 bpm

502-981

09001-dg

Sweden in C_{60} cycloid (1 day)

OK: style noted on (47) lower enclosed

① non-fluorophore fluorophore



OBSTETRICS & GYNAECOLOGY

OP NOTE

Patient ID : CH24022894
Patient Name : Mrs M LAKSHMI BHARGAVI
Consultant : DR. SHABNAM SHEIK FAREED

Encounter ID : OPCH1193432
Age / Gender : 29Years/FEMALE
Date of Visit : 17-04-2026
Visit Type : REVISIT

CHIEF COMPLAINTS : CAME FOR ANTENATAL VISIT

HISTORY OF PRESENT ILLNESS G2P1L1 WITH 28W+4 DAY
ANC VISIT AT IIT HYDERABAD CLINIC
PREVIOUS LSCS
LMP-29.09.2025
EDD-06.07.2026

GA- 28 WEEKS 4 DAY

PERCIEVING FETAL MOVEMENTS WELL

BG-O POSITIVE

INJ.TT - 2 DOSES TAKEN

NO FRESH COMPLAINTS

22.12.2025**DM-LOW RISK
22.12.2025**NT SCAN
SLIG WITH 12W+3 DAYS
NT-0.9MM
FHR-138BPM
NB-SEEN

16.02.2026**TIFFA
SLIG WITH 20W+6 DAYS
PLACENTA-ANTERIOR
PRESENTATION-VARIABLE
LIQ-ADQ
EFW-358
FHR-161 BPM

17.03.2026**
OGTT
FBS-80...UG-NIL
1 ST HR BG-104..UG-NIL
2ND HR BG-90...UG-NIL
CUE-WNL
TSH-2.32

17.03.2026**FETAL ECHO
SLIG WITH 24W+1 DAY



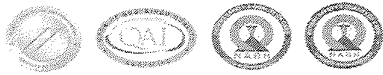

OBSTETRICS & GYNAECOLOGY

OP NOTE

Patient ID : CH24022894
Patient Name : Mrs M LAKSHMI BHARGAVI
Consultant : DR. SHABNAM SHEIK FAREED

Encounter ID : OPCH1193432
Age / Gender : 29Years/FEMALE
Date of Visit : 17-04-2026
Visit Type : REVISIT

PLACENTA-ANTERIOR
PRESENTATION-CEPHALIC
SITUS SOLITUS LEVOCARDIA
NORMAL AV-VA CONNECTION
FHR-136 BPM

17/04/2026 - SLIUG 28 WEEKS 5 DAYS, CEPHALIC, AFI-18 CM, EFW- 1.279 KG,
DOPPLER- WNL , CX- 3CM

ML-MARRIED-2018
OH-PIL1/LSCS/LCB-2021
PMH-NIL
PSH-LEFT BREAST LUMPECTOMY FOR FIBROADENOMA 2015
ALLERGIES-NIL
FH-FATHER-DM

VITALS

BP	: 90/60 mm Hg	WEIGHT	: 73.6 Kg/161.92 lbs	MELD	:
PR	: 97 /min	HEIGHT	: 154.6 cm	CTP	:
RR	: 20 /min	BMI	: 30.79 Kg/m2	GRBS	:
SPO2	: 98 %	TEMP	: 97.5 F	HBA1C	:
		BLOOD GROUP	:		

PHYSICAL EXAMINATION

: **OBSTETRIC EXAMINATION**
P/A- UTERUS 28-30 WEEKS
CEPHALIC
FHS+ 130 BPM

CARE PLAN / ADVICE

: ~~TAB~~ LIVOGEN XT ONCE DAILY FOR 2 WEEKS
~~TAB~~ SHELICAL XT ONCE DAILY FOR 2 WEEKS
DAILY FETAL MOVEMENTS
REVIEW AFTER 2 WEEKS
RWITH USG GROWTH SCAN + DOPPLER WITH SCAR THICKNESS ON 12/05/2026

The resource of this
report item is not
reachable.

Dr. SHABNAM SHEIK FAREED

Associate consultant

As part of our **CONTINUOUS CARE**, please call on all **HOME HEALTHCARE SERVICES** available to you:

- ☞ Home Sample collection : +91 7997150150
- ☞ Home Delivery of Medications : +91 7337320331



OBSTETRICS & GYNAECOLOGY

OP NOTE

Patient ID : CH24022894
Patient Name : Mrs M LAKSHMI BHARGAVI
Consultant : DR. SHABNAM SHEIK FAREED

Encounter ID : OPCH1156024
Age / Gender : 29Years/FEMALE
Date of Visit : 17-03-2026
Visit Type : FIRST VISIT

CHIEF COMPLAINTS : ANC, FIRST VISIT

HISTORY OF PRESENT ILLNESS : G2P1L1 WITH 24W+1 DAY
ANC VISIT AT IIT HYDERABAD CLINIC TILL NOW
PREVIOUS LSCS
LMP-29.09.2025
EDD-06.07.2026

GA- 24 WEEKS 1 DAY

BG-O POSITIVE

INJ.TT - 2 DOSES TAKEN

NO FRESH COMPLAINTS

22.12.2025**DM-LOW RISK
22.12.2025**NT SCAN
SLIG WITH 12W+3 DAYS
NT-0.9MM
FHR-138BPM
NB-SEEN

16.02.2026**TIFFA
SLIG WITH 20W+6 DAYS
PLACENTA-ANTERIOR
PRESENTATION-VARIABLE
LIQ-ADQ
EFW-358
FHR-161 BPM

17.03.2026**
OGTT
FBS-80...UG-NIL
1 ST HR BG-104...UG-NIL
2ND HR BG-90...UG-NIL
CUE-WNL
TSH-2.32

17.03.2026**FETAL ECHO
SLIG WITH 24W+1 DAY
PLACENTA-ANTERIOR
PRESENATTION-CEPHALIC



74

OBSTETRICS & GYNAECOLOGY

OP NOTE

Patient ID : CH24022894
Patient Name : Mrs M LAKSHMI BHARGAVI
Consultant : DR. SHABNAM SHEIK FAREED

Encounter ID : OPCH1156024
Age / Gender : 29Years/FEMALE
Date of Visit : 17-03-2026
Visit Type : FIRST VISIT

SITUS SOLITUS LEVOCARDIA
NORMAL AV-VA CONNECTION
FHR-136 BPM

ML-MARRIED-2018
OH-P1L1/LSCS/LCB-2021
PMH-NIL
PSII-LEFT BREAST LUMPECSTOMY FOR FIBROADENOMA 2015
ALLERGIES-NIL
FH-FATHER-DM

VITALS

BP : 108/62 mm Hg	WEIGHT : 72.7 Kg/159.94 lbs	MELD :
PR : 91 /min	HEIGHT : 158.5 cm	CTP :
RR : 20 /min	BMI : 28.94 Kg/m2	GRBS :
SPO2 : 98 %	TEMP : 97.8 F	HBA1C :
	BLOOD GROUP :	

CARE PLAN / ADVICE

: TAB LIVOGEN XT ONCE DAILY
TAB SHELICAL XT ONCE DAILY
TAB DUPHASTON 10 MG ONCE DAILY
INJ VAXIFLU 1 AMP IM STAT
DAILY FETAL MOVEMENTS

REVIEW AFTER 4 WEEKS WITH USG GROWTH SCAN + DOPPLER

Rx MEDICATION ADVISED

#	MEDICATION	DOCTOR'S INSTRUCTION
1	INFLUVAC TETRA 0.5ML INJ	
2	DUPHASTON 10MG TAB	1.0 tab(s) ORAL Daily Once AFTER FOOD 4 weeks
3	SHELICAL XT TAB	1.0 tab(s) ORAL Daily Once AFTER BREAKFAST 4 weeks
4	LIVOGEN XT TAB	1.0 tab(s) ORAL Daily Once AFTER LUNCH 4 weeks

Batch
No. N05
Mfg
date 01 2026
Expiry
date 12 2026

The resource of this
report item is not
reachable.

Dr. SHABNAM SHEIK FAREED

Associate consultant

dolo - sos - If fever / pain

As part of our **CONTINUOUS CARE**, please call on all **HOME HEALTHCARE SERVICES** available to you: