WESTBRIDGE ONCOLOGY IMAGING

CT / MRI Tumor Assessment Report

Patient ID	SUBJ001
Study ID	KLIN-ONC-DEMO-001
Visit	Week 48
Accession	ONC-001-WEEK_48
Exam date	05-Dec-2026
Report date	06-Dec-2026
Exam	CT chest/abdomen/pelvis with contrast
Indication	Metastatic non-small cell lung cancer; protocol tumor assessment per RECIST 1.1
Ordering provider	Investigator, Oncology Site



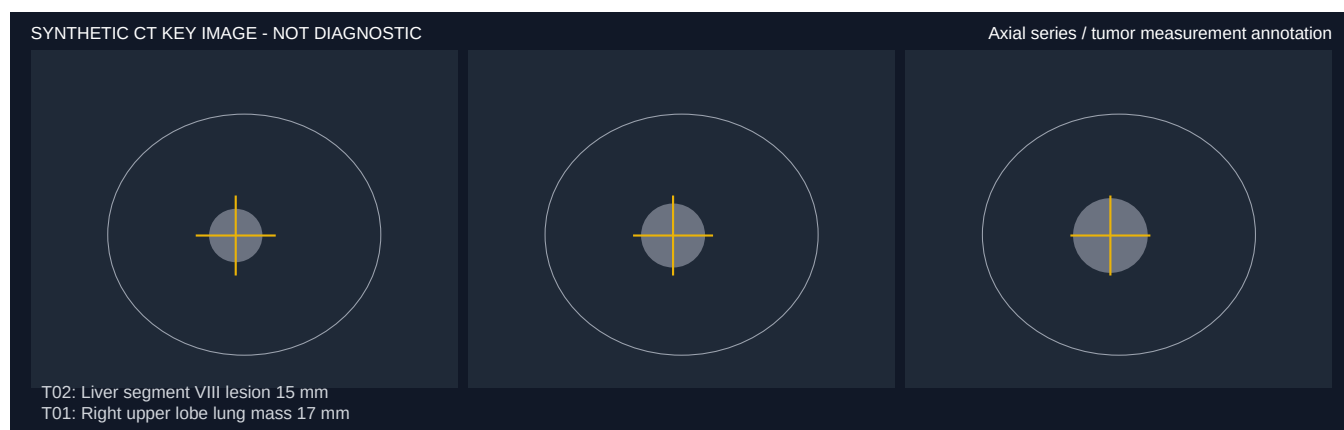

Technique

CT imaging of the chest, abdomen, and pelvis was performed following standard oncology protocol acquisition. Multiplanar reformats were reviewed. Measurements are reported in millimeters.

Comparison

Compared with prior protocol tumor assessment and baseline lesion map.

Findings - Target Lesions

Lesion ID	Anatomic description	Size	Unit	Status
T01	Right upper lobe lung mass	17	mm	PRESENT
T02	Liver segment VIII lesion	15	mm	PRESENT

Target lesion sum for this assessment: 32 mm.

Findings - Non-target and New Lesions

Lesion ID	Description	Status	Progression/new lesion comment
NT01	Multiple small pulmonary nodules	PRESENT	No

Impression

Protocol follow-up assessment for SUBJ001 at Week 48.

Target lesion sum is 32 mm.

No new measurable lesion is described in this radiology report.

Non-target disease: NT01 present.

Investigator RECIST Worksheet Entry

Field	Entered value
Response criteria	RECIST 1.1

Field	Entered value
Target lesion response	PR
Non-target lesion response	NON-CR/NON-PD
New lesion response	NO NEW LESIONS
Overall response	PR
Accepted by investigator	Yes

Extraction target for demo

Expected extraction: subject_id, visit, assessment_date, method, lesion_id, lesion_category, lesion_description, measurement_value, measurement_unit, lesion_status, non_target_status, new_lesion_present, RECIST response fields. Maps primarily to TU, TR, and RS.