WESTBRIDGE ONCOLOGY IMAGING

CT / MRI Tumor Assessment Report

Patient ID	SUBJ001
Study ID	KLIN-ONC-DEMO-001
Visit	Baseline
Accession	ONC-001-BASELINE
Exam date	03-Jan-2026
Report date	04-Jan-2026
Exam	CT chest/abdomen/pelvis with contrast
Indication	Metastatic non-small cell lung cancer; protocol tumor assessment per RECIST 1.1
Ordering provider	Investigator, Oncology Site



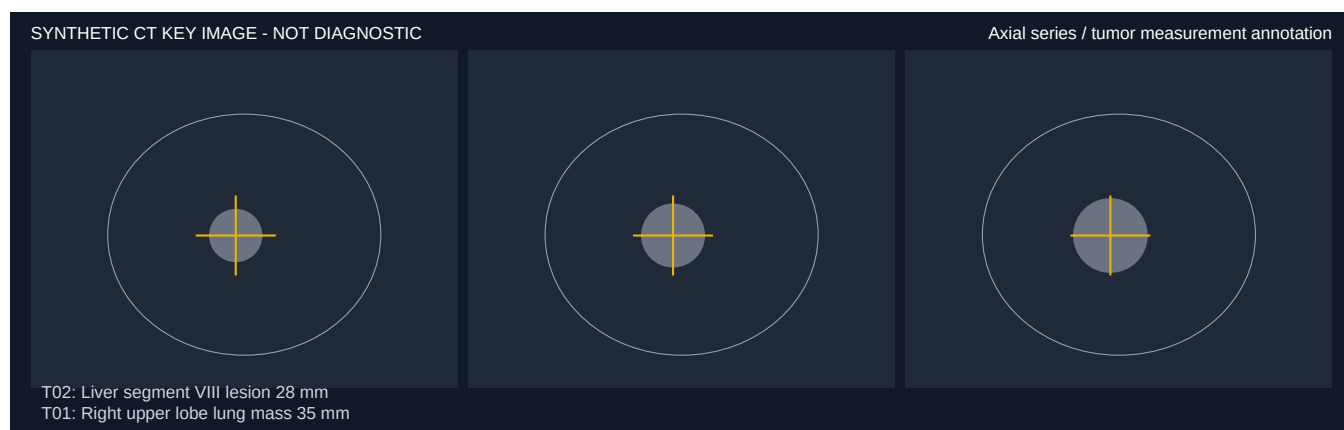

Technique

CT imaging of the chest, abdomen, and pelvis was performed following standard oncology protocol acquisition. Multiplanar reformats were reviewed. Measurements are reported in millimeters.

Comparison

No prior study under this protocol. Baseline target and non-target lesions are identified below.

Findings - Target Lesions

Lesion ID	Anatomic description	Size	Unit	Status
T01	Right upper lobe lung mass	35	mm	PRESENT
T02	Liver segment VIII lesion	28	mm	PRESENT

Target lesion sum for this assessment: 63 mm.

Findings - Non-target and New Lesions

Lesion ID	Description	Status	Progression/new lesion comment
NT01	Multiple small pulmonary nodules	PRESENT	

Impression

Baseline measurable disease is present.

Target lesion sum is 63 mm.

Non-target disease: NT01 present.

Extraction target for demo

Expected extraction: subject_id, visit, assessment_date, method, lesion_id, lesion_category, lesion_description, measurement_value, measurement_unit, lesion_status, non_target_status, new_lesion_present, RECIST response fields. Maps primarily to TU, TR, and RS.