WESTBRIDGE ONCOLOGY IMAGING

CT / MRI Tumor Assessment Report

Patient ID	SUBJ002
Study ID	KLIN-ONC-DEMO-001
Visit	Baseline
Accession	ONC-002-BASELINE
Exam date	05-Jan-2026
Report date	06-Jan-2026
Exam	CT chest/abdomen/pelvis with contrast
Indication	Metastatic colorectal cancer; protocol tumor assessment per RECIST 1.1
Ordering provider	Investigator, Oncology Site



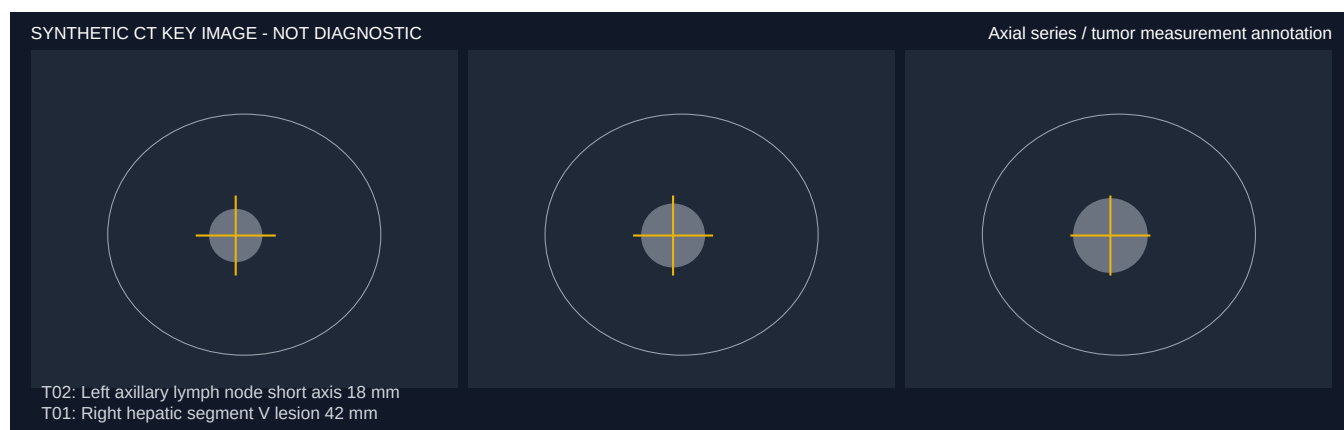

Technique

CT imaging of the chest, abdomen, and pelvis was performed following standard oncology protocol acquisition. Multiplanar reformats were reviewed. Measurements are reported in millimeters.

Comparison

No prior study under this protocol. Baseline target and non-target lesions are identified below.

Findings - Target Lesions

Lesion ID	Anatomic description	Size	Unit	Status
T01	Right hepatic segment V lesion	42	mm	PRESENT
T02	Left axillary lymph node short axis	18	mm	PRESENT

Target lesion sum for this assessment: 60 mm.

Findings - Non-target and New Lesions

Lesion ID	Description	Status	Progression/new lesion comment
NT01	Peritoneal nodules	PRESENT	

Impression

Baseline measurable disease is present.

Target lesion sum is 60 mm.

Non-target disease: NT01 present.

Extraction target for demo

Expected extraction: subject_id, visit, assessment_date, method, lesion_id, lesion_category, lesion_description, measurement_value, measurement_unit, lesion_status, non_target_status, new_lesion_present, RECIST response fields. Maps primarily to TU, TR, and RS.