WESTBRIDGE ONCOLOGY IMAGING

CT / MRI Tumor Assessment Report

Patient ID	SUBJ003
Study ID	KLIN-ONC-DEMO-001
Visit	Baseline
Accession	ONC-003-BASELINE
Exam date	06-Jan-2026
Report date	07-Jan-2026
Exam	CT chest/abdomen/pelvis with contrast
Indication	Metastatic urothelial carcinoma; protocol tumor assessment per RECIST 1.1
Ordering provider	Investigator, Oncology Site



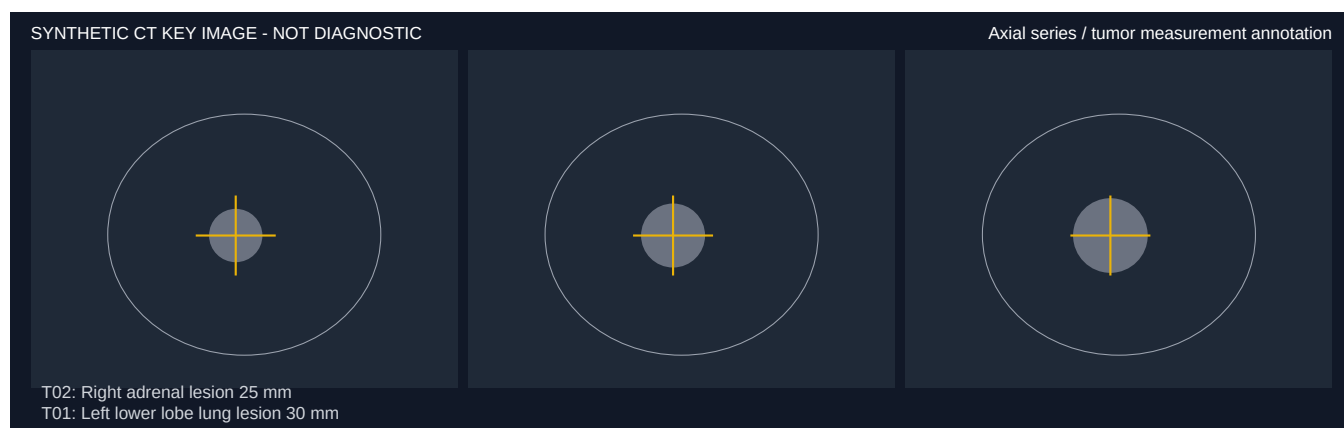

Technique

CT imaging of the chest, abdomen, and pelvis was performed following standard oncology protocol acquisition. Multiplanar reformats were reviewed. Measurements are reported in millimeters.

Comparison

No prior study under this protocol. Baseline target and non-target lesions are identified below.

Findings - Target Lesions

Lesion ID	Anatomic description	Size	Unit	Status
T01	Left lower lobe lung lesion	30	mm	PRESENT
T02	Right adrenal lesion	25	mm	PRESENT

Target lesion sum for this assessment: 55 mm.

Findings - Non-target and New Lesions

Lesion ID	Description	Status	Progression/new lesion comment
NT01	Sclerotic pelvic bone lesion	PRESENT	

Impression

Baseline measurable disease is present.

Target lesion sum is 55 mm.

Non-target disease: NT01 present.

Extraction target for demo

Expected extraction: subject_id, visit, assessment_date, method, lesion_id, lesion_category, lesion_description, measurement_value, measurement_unit, lesion_status, non_target_status, new_lesion_present, RECIST response fields. Maps primarily to TU, TR, and RS.