





# Patient Progress Notes

Patient: Tia Fields  
 Provider: MARSHA G. MCINTYRE, DMD  
 Phone: (502)897-6282  
 Office: 291 N HUBBARDS LANE  
 LOUISVILLE, KY 40207  
 Date: 11/3/2021  
 Chart #:   
 Birthdate: 8/9/1996

Date	Tooth	Surface	Proc	Prov	Description	Stat	Amount
------	-------	---------	------	------	-------------	------	--------

Pt was pre-screened prior to appointment  
 Pt was screened upon arrival in car  
 Pt was provided hand sanitizer  
 Pt presents with mask on  
 Pt escorted to clinical room  
 Medical History updated  
 COVID Screening performed  
 Pre-procedure rinse: 1.5% peroxide  
 Aerosol reduction device used:

Pt presents for core and crown on tooth # 14 due to fracture. Tooth was restored while patient was working on a cruise ship by a dentist recommended to her in Miami FL. It was restored twice and fractured. It was painful after each restoration. Pt was treated with ibuprofen and tylenol and eventually was given pain med. Very large composite restoration. She states that he added bonding the first time and when she went back he added cement. She was charged more than 700\$ and she is frustrated with outcome. Discussed options for tooth, pt elects to have crown on #14. Pt understands that due to size of restoration and previous pain that there was Reviewed med history: No C/I to dental tx Xray read by Dr Topical was placed, the patient was given 2 total carpules of Septocaine, 4% with Epinephrine 1:100,000, to achieve satisfactory local anesthesia results. Prepped tooth, removed decay. Core BU placed with Fuji IX. Placed retraction capsule, polyether impression taken. Temp made with Protemp. Cemented with Relyx temp Issues: Shade A3, porcelain/ceramic substrate

Post op instructions given NV: Crown seat # 14  
 Pt presents for restorative on tooth #15 O due to recurrent decay  
 Pt consents to treatment  
 Reviewed med history: NO CHANGES  
 No C/I to dental tx  
 Xray read by Dr.

Topical was placed, the patient was given 1 total carpules of Septocaine, 4% with Epinephrine 1:100,000, to achieve satisfactory local anesthesia results.  
 Prepped area, restored with: Calm- It, Universal Adhese and Simply Shade  
 Shade: Light  
 Issues: Pt was seen by dentist while at sea. She had a slight toothache and Polished and adjusted occlusion.  
 Post op instructions given: Verbal  
 Dr/Asst: Marsha McIntyre/Madison Domaschko

10/4/2021	14	DR02	Crown - porcelain/ceramic	C	10.00
10/4/2021	15	DR02	Resin composite-1s, posterior	C	813.00
10/21/2021		DR02	Clinical Note		
10/21/2021		DR02	Clinical Note		

# Patient Progress Notes

**Patient:** Tia Fields  
**Provider:** MARSHA G. MCINTYRE, DMD  
**Phone:** (502)897-6282  
**Office:** 291 N HUBBARDS LANE  
 LOUISVILLE, KY 40207

**Date:** 11/13/2021  
**Chart #:**  
**Birthdate:** 8/9/1996

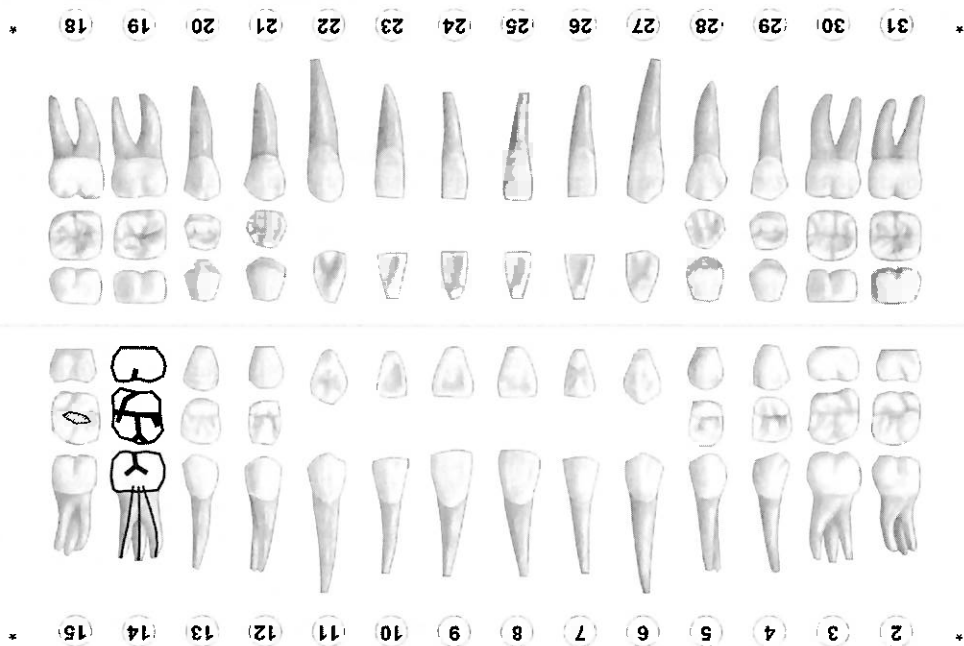

☒ Treatment Plan   
 ☒ Completed   
 ☒ Conditions   
 ☒ Existing-This Prov   
 ☒ Existing-Other Prov

Date	Tooth	Surface	Proc	Prov	Description	Stat	Amount
------	-------	---------	------	------	-------------	------	--------

10/4/2021 DR02 Clinical Note  
 Pt CC is lost restoration on upper left. #14 was filled in 2018 here. She was employed by a cruise line and was abroad when restoration was lost. She saw dentist there. Tooth was hurting. She states that dentist put bonding on tooth. It was still hurting and it came off and she went back and he filled it again. Pt states she has spent about \$700. Tooth is hurting more now but has been uncomfortable for months. Distal is fractured and tooth is need of crown due to size of restorations. Will proceed with crown. Due to depth of restoration and patient being uncomfortable, pt may need RCT.  
 10/4/2021 DR02 Clinical Note

# Patient Progress Notes

Patient: Tia Fields  
 Provider: MARSHA G. MCINTYRE, DMD  
 Phone: (502)897-6282  
 Office: 291 N HUBBARDS LANE  
 LOUISVILLE, KY 40207  
 Date: 11/3/2021  
 Chart #:   
 Birthdate: 8/9/1996

Date	Tooth	Surface	Proc	Prov	Description	Stat	Amount
10/25/2021	14		D3330	DR02	Endo therapy - molar (ex rest)	EO	0.00
Pt was pre-screened prior to appointment Pt was screened upon arrival in car Pt was provided hand sanitizer Pt presents with mask on Pt escorted to clinical room Medical History updated COVID Screening performed Pre-procedure rinse: 1.5% peroxide Aerosol reduction device used: Pt presents with a crown seat but she was in pain and did not see crown referred pt to scott endo. MM and MD							

UL=Upper Left UR=Upper Right LL=Lower Left LR=Lower Right

