

# Kidney Scan Report

**Patient Name:** Johnathan Alexander Maxwell

**Gender:** Male

**Patient ID:** KD12345

**Age:** 45

**Address:** 123 Long Street Name, Some City,  
State, Country

**Date Of Report:** 2025-09-20

## Scanned Image Analysis

### Findings:

**Kidney Stone Detection:** Detected

**Location:** Right Kidney Upper Pole

**Stone Size:** 7x5 mm elongated stone with irregular surface, extending into the calyceal system which makes it slightly complicated.

**Number of Stones:** Single

**Conclusion:** Moderate kidney stone present, requires follow-up and possible intervention.

### Scanned Images:

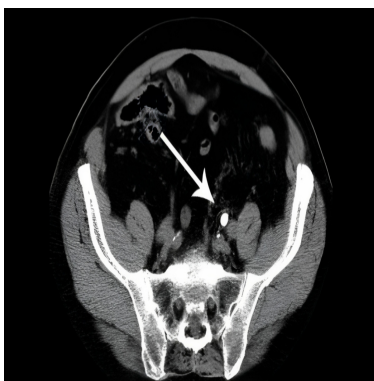

Original Scan

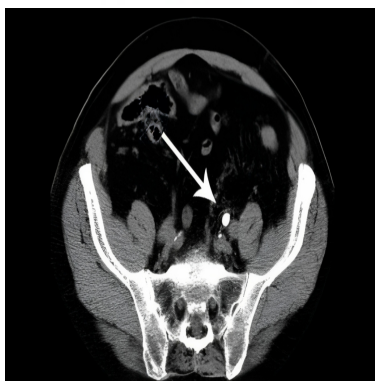

AI Detected Scan

### Recommendation:

1. Drink 2-3 liters of water daily.
2. Reduce salt intake.
3. Avoid excessive protein-rich food.

# Kidney Scan Report

4. Follow-up with urologist in 2 weeks.
5. Maintain balanced diet and exercise. This report is generated by AI.

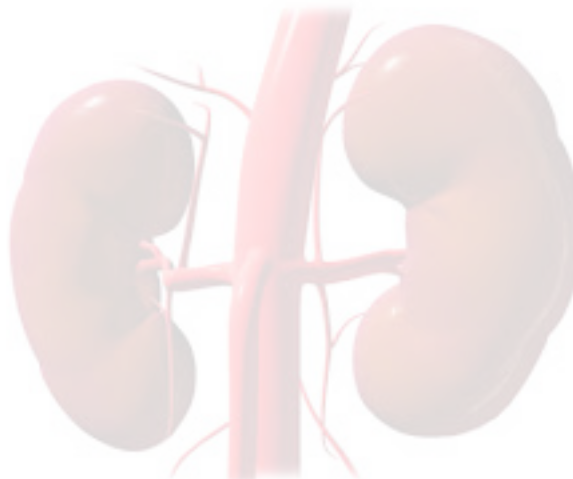

This report is generated by AI and is intended for clinical review by a qualified healthcare professional.