

Diagnostic Report

Patient: Anushka

Date: 2025-07-20 15-23-43

Diagnosis:

Melanocytic nevi



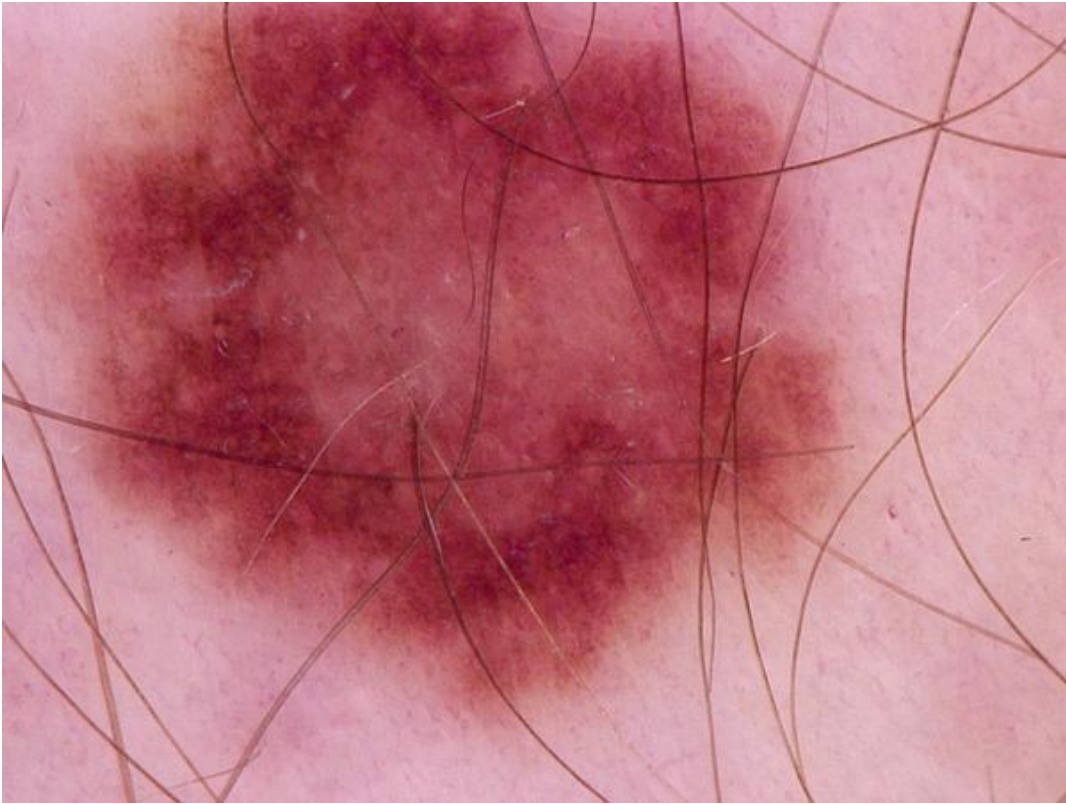

Skin Lesion Image