

Diagnostic Report

Patient: user1

Date: 2026-05-10 11-19-30

Diagnosis:

Benign keratosis-like lesions



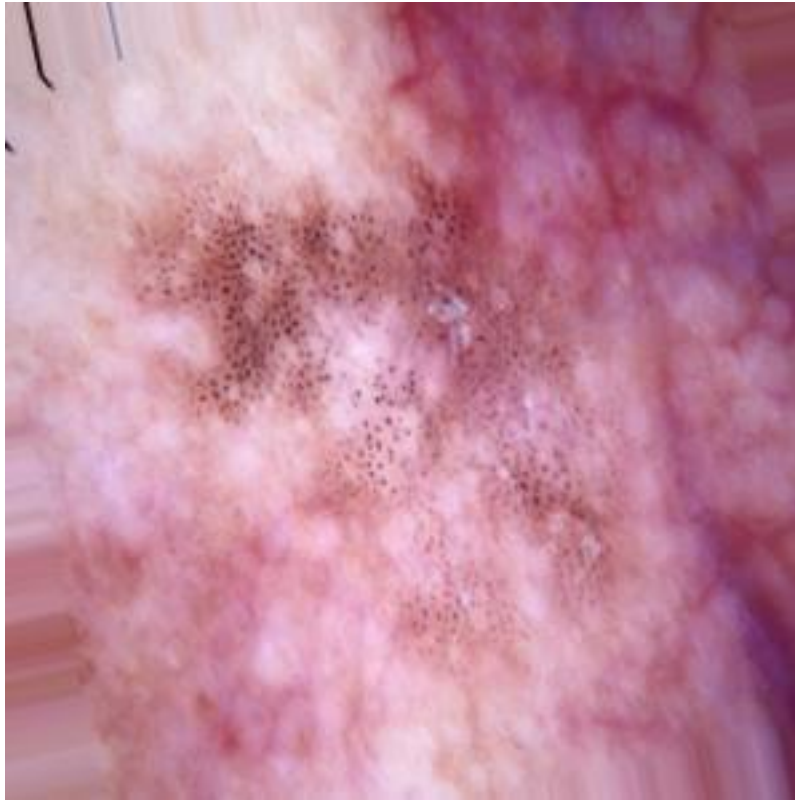

Skin Lesion Image