

Diagnostic Report

Patient: user

Date: 2026-05-10 10-38-09

Diagnosis:

Melanoma



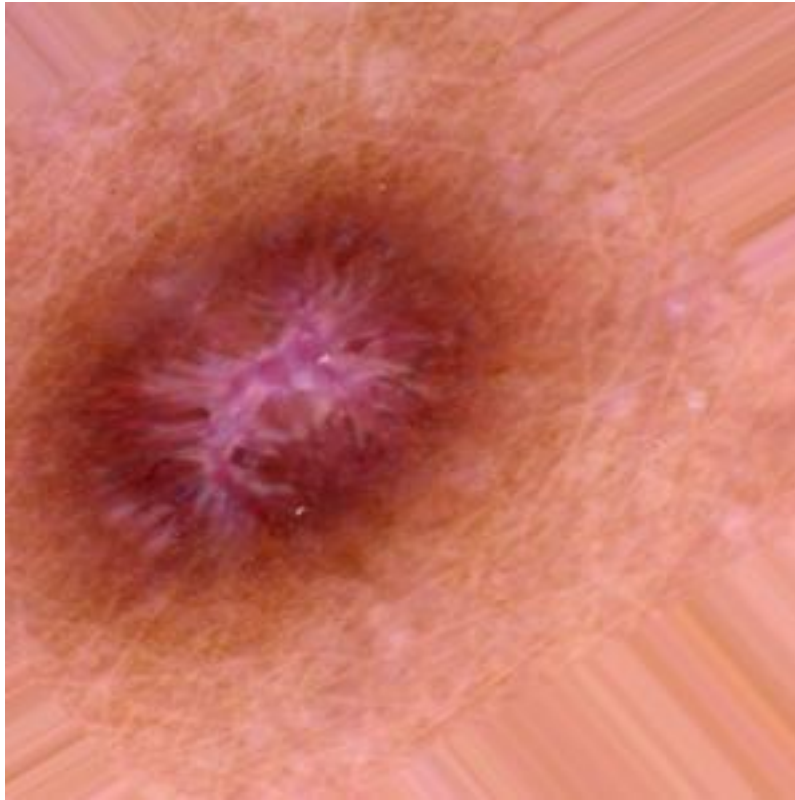

Skin Lesion Image