

DR. VENKAT RAO, MBBS, MD (ORTHOPEDICS)

Reg. No: AP/67890/2017
SpineCare Orthopedic Clinic, Hyderabad

Patient: Suresh Patil

Age: 49 yrs Gender: M

Date: 02-Nov-2024

Member ID: EMP007

Diagnosis: Suspected Lumbar Disc Herniation (L4-L5)

Rx:

- MRI Lumbar Spine (with contrast) — ordered for definitive diagnosis
- Tab Aceclofenac 100mg — 1-0-1 x 5 days (interim pain management)

D. Venkat Rao
Doctor's Signature



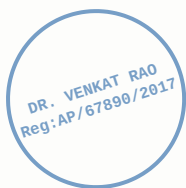

DIAGNOSTIC / LAB REPORT

Patient: **Suresh Patil** Age/Sex: 49 / M
Ref. Doctor: Dr. Venkat Rao

Sample ID: PD-2024-22187
Date: 02-Nov-2024

TEST	RESULT	UNIT	NORMAL RANGE
MRI Lumbar Spine – L4-L5 disc protrusion (4.5mm)	Positive	–	Normal: No protrusion
MRI Lumbar Spine – L5-S1 level	Mild bulge 2mm	–	Normal: No bulge

Dr. Anil Krishnamurthy

Dr. Anil Krishnamurthy, MD (Radiodiagnosis)
Reg: TS/19023/2009



PRECISION DIAGNOSTICS

GSTIN: 36AADXX1234X1ZX | Ph: 080-XXXXXXX

TAX INVOICE / BILL

Bill No: PDX/2024/55102

Date: 02-Nov-2024

Patient: **Suresh Patil**
Referring Doctor: Dr. Venkat Rao
Member ID: EMP007 Policy: PLUM_GHI_2024

Age/Gender: 49 / Male

DESCRIPTION	QTY	RATE	AMOUNT
MRI Lumbosacral Spine (with contrast)	1	14000.00	14000.00
X-Ray Lumbosacral Spine (AP/Lateral)	1	800.00	800.00
Radiologist Consultation & Reporting	1	200.00	200.00
Subtotal			15000.00
GST (0% on medical)			0.00
Total Amount			15000.00

Payment: UPI

Received by: **Cashier**

Note: MRI charges above ₹10,000 require pre-authorization under policy clause 7.2. No pre-auth reference was provided at billing.

PRECISION DIAGNOSTICS
RECEIVED - PAID