

# AI BRAIN TUMOR DETECTION CENTER

**Report ID:** 67d1fb3f-2733-49ea-8157-4a7940fd3d87  
**Date:** 2026-06-15 15:03:32.736020



|              |            |
|--------------|------------|
| Patient Name | harsha     |
| Age          | 21         |
| Email        | gadgbei    |
| Tumor Type   | meningioma |
| Confidence   | 98.96%     |

## AI SUMMARY

Meningioma detected. Specialist consultation is advised.

## Probability Distribution

| Class      | Probability (%) |
|------------|-----------------|
| glioma     | 1.03            |
| meningioma | 98.96           |
| pituitary  | 0.0             |
| no_tumor   | 0.0             |



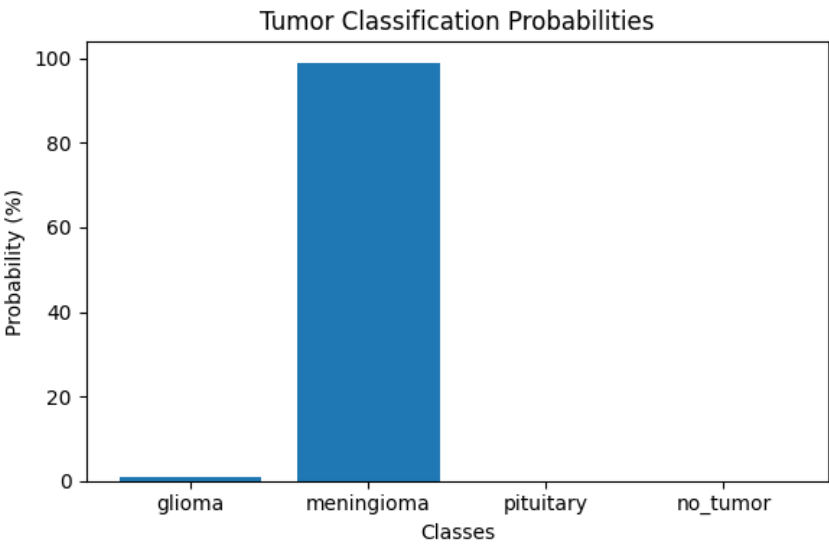

**Original MRI Scan**



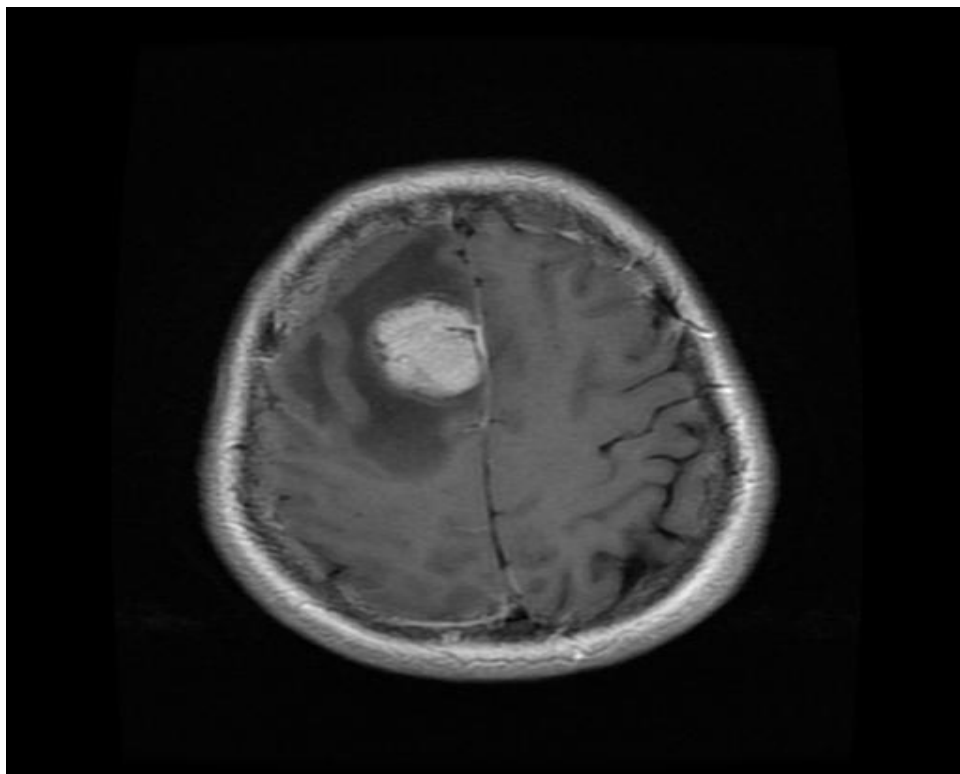

**Grad-CAM Visualization**



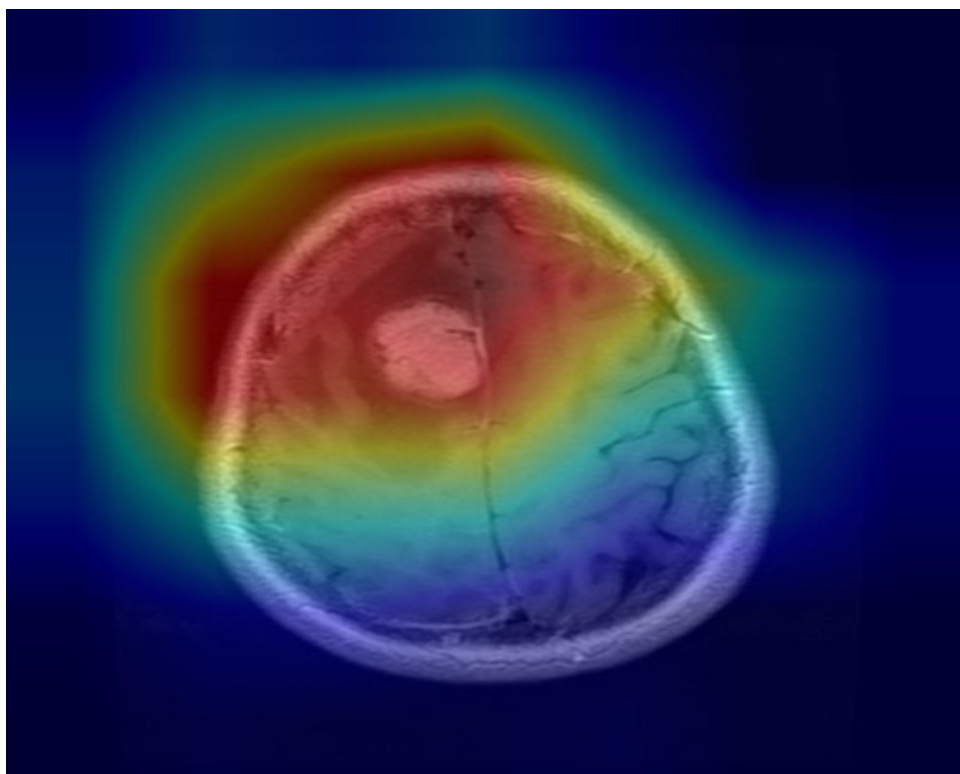

## Clinical Recommendation

Based on the AI analysis, the predicted class is **meningioma**. Further consultation with a neurologist/radiologist is recommended. Clinical correlation and additional investigations may be required.

### Disclaimer:

This report is generated by an Artificial Intelligence system and is intended only for decision support. Final diagnosis should always be confirmed by a qualified healthcare professional.

*Generated by AI Brain Tumor Detection Center*