Report ID:	384DED55	Date:	May 05, 2026
Patient ID:	1	Time:	15:59:31
Patient:	ji	Model:	Ensemble v2.0.0

PRIMARY FINDING

MENINGIOMA

Confidence: 50.2%
Risk Level: HIGH
Processing: 7.64s (TTA 6-view)



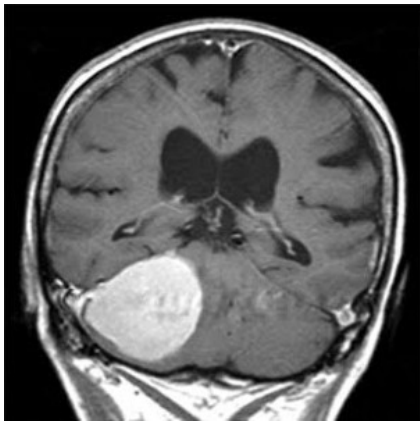

Class	Probability	Bar
Glioma	8.7%	■
Meningioma	50.2%	■■■■■■■■■■
No Tumor	27.0%	■■■■■
Pituitary	14.1%	■■

CLINICAL INTERPRETATION

Imaging pattern is consistent with a meningioma. Contrast-enhanced MRI is advised to characterize the lesion. Neurosurgical consultation and close radiological follow-up are recommended. Most meningiomas are benign (WHO Grade I) but grading requires histopathological confirmation.

DISCLAIMER: This report is generated by NeuroScan AI, an AI-assisted screening tool. It is intended for informational and research purposes only and does not constitute a medical diagnosis. All findings must be reviewed by a qualified radiologist or neurologist. Individual performance may vary. Reported model metrics: AUC 0.9996, Accuracy 98.78%, Sensitivity 98.68%, Specificity 99.59%.