Top-3 images: highest Forecaster $\leftrightarrow$ Saliency alignment (Spearman ρ)

lobular carcinoma
Spearman $\rho = 0.774$



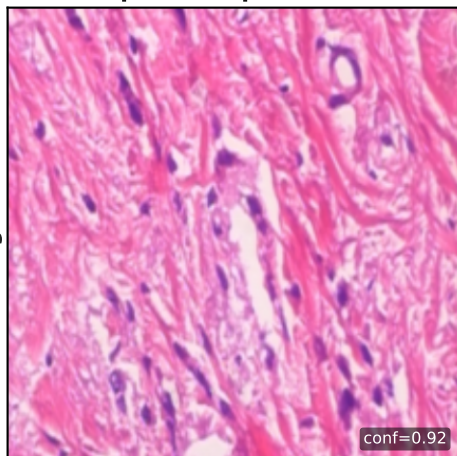

phyllodes tumor
Spearman $\rho = 0.694$



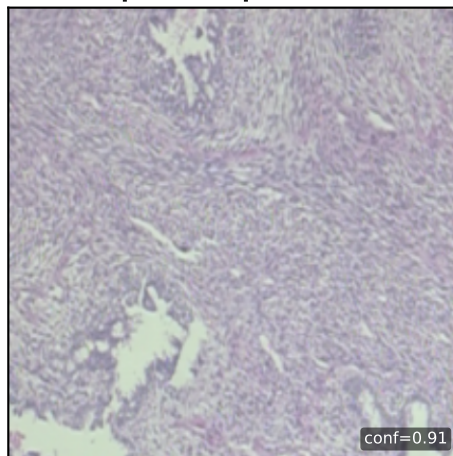

adenosis
Spearman $\rho = 0.682$



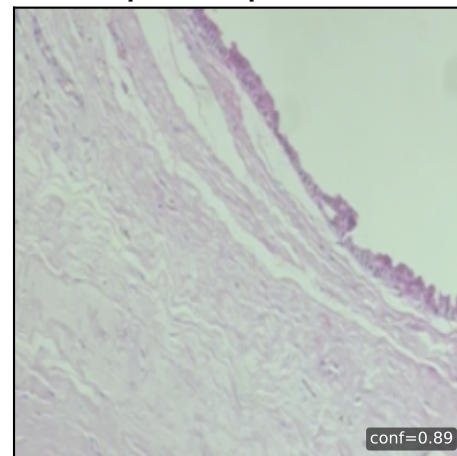

GradientxInput
saliency



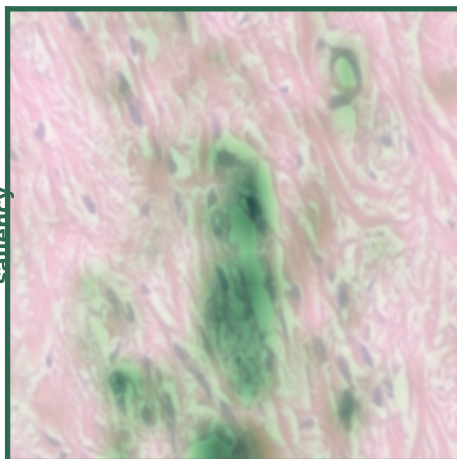

Forecaster
scores

