

Grade 0 — No DR



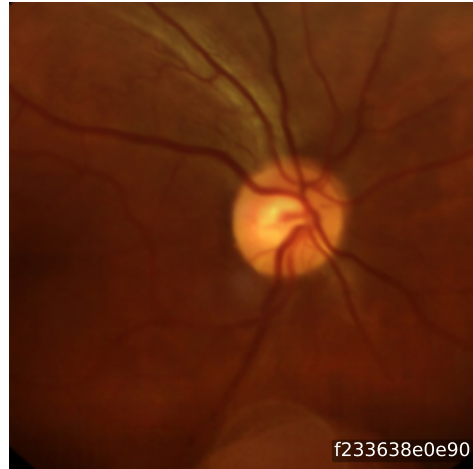

No visible
microvascular lesions

Grade 1 — Mild NPDR



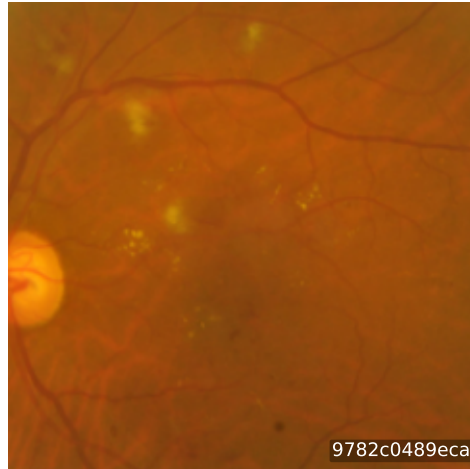

Microaneurysms only

Grade 2 — Moderate NPDR



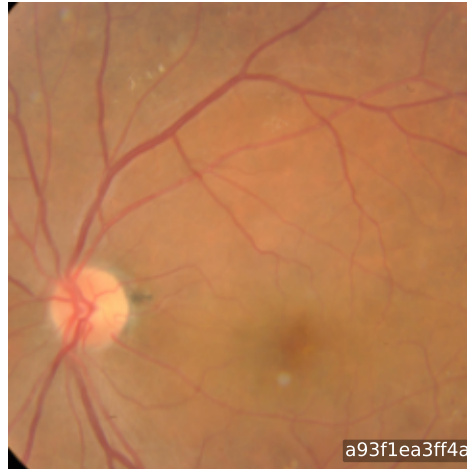

MAs, haemorrhages,
hard exudates,
or cotton-wool spots

Grade 3 — Severe NPDR



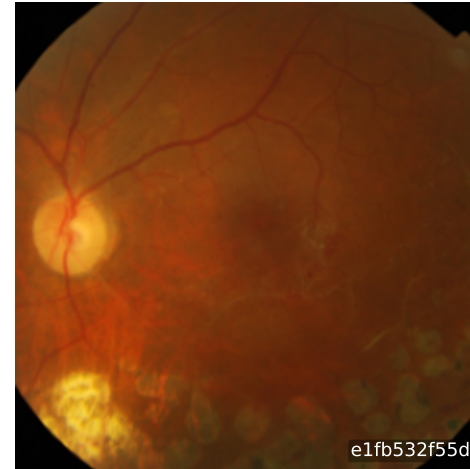

Extensive haemorrhages,
IRMA, or venous beading

Grade 4 — Proliferative DR



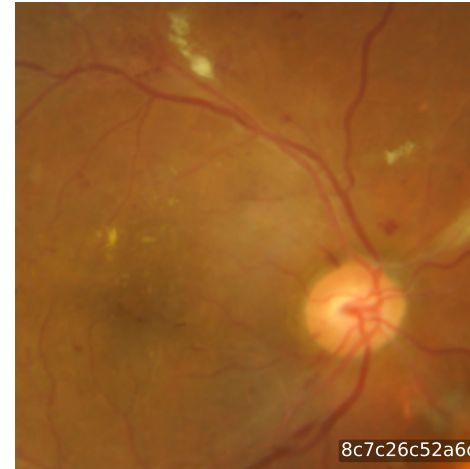

Neovascularisation or
vitreous/pre-retinal
haemorrhage