Grade 0 — No DR



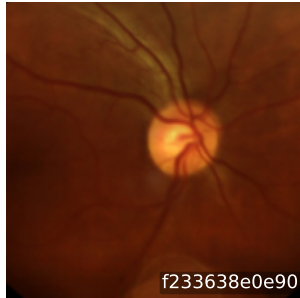

No visible microvascular lesions

Grade 1 — Mild NPDR



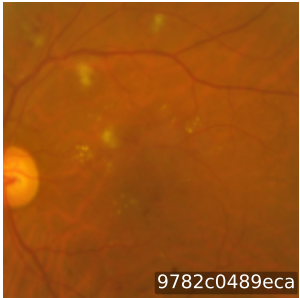

Microaneurysms only

Grade 2 — Moderate NPDR



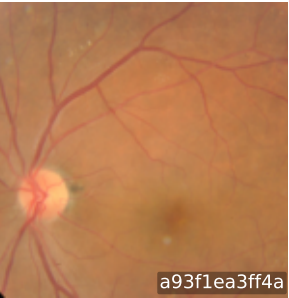

MAs + haemorrhages, hard exudates, or cotton-wool spots

Grade 3 — Severe NPDR



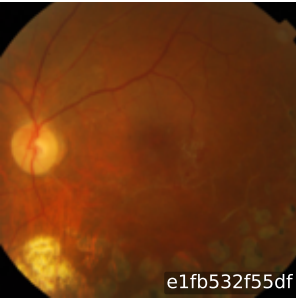

Extensive haemorrhages / IRMA / venous beading

Grade 4 — Proliferative DR



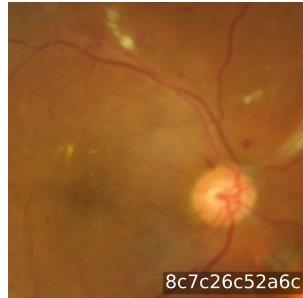

Neovascularisation or vitreous/pre-retinal haemorrhage