ADNI MRI Scans: Sagittal View Showing Hippocampal Atrophy
T1-weighted MPRAGE, 1.5T

Cognitively Normal (CN)



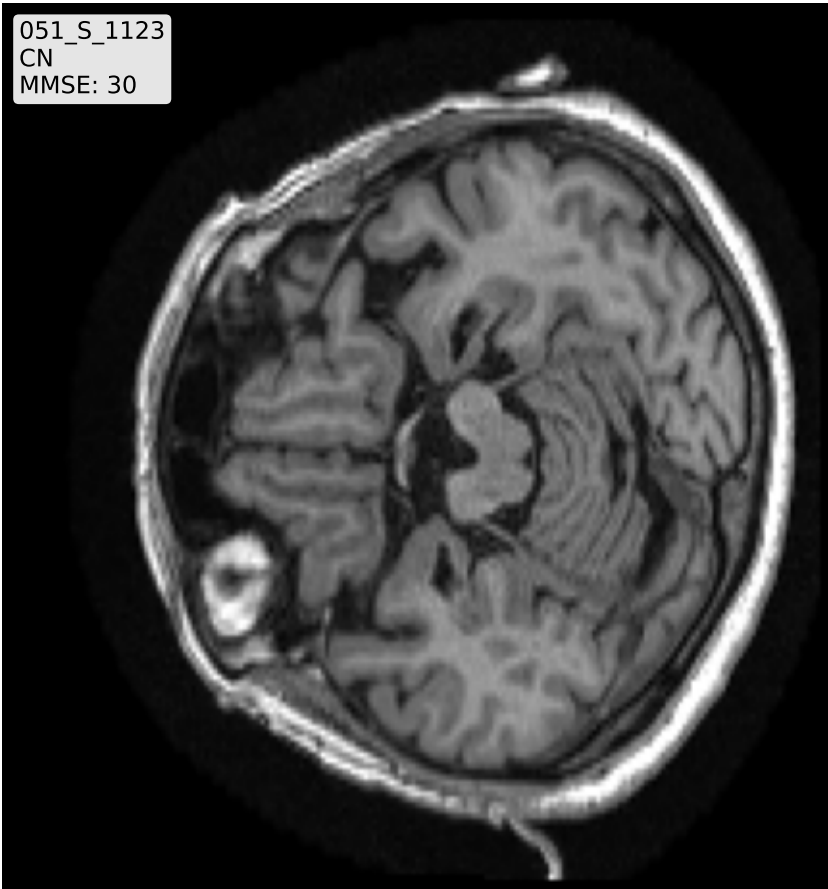

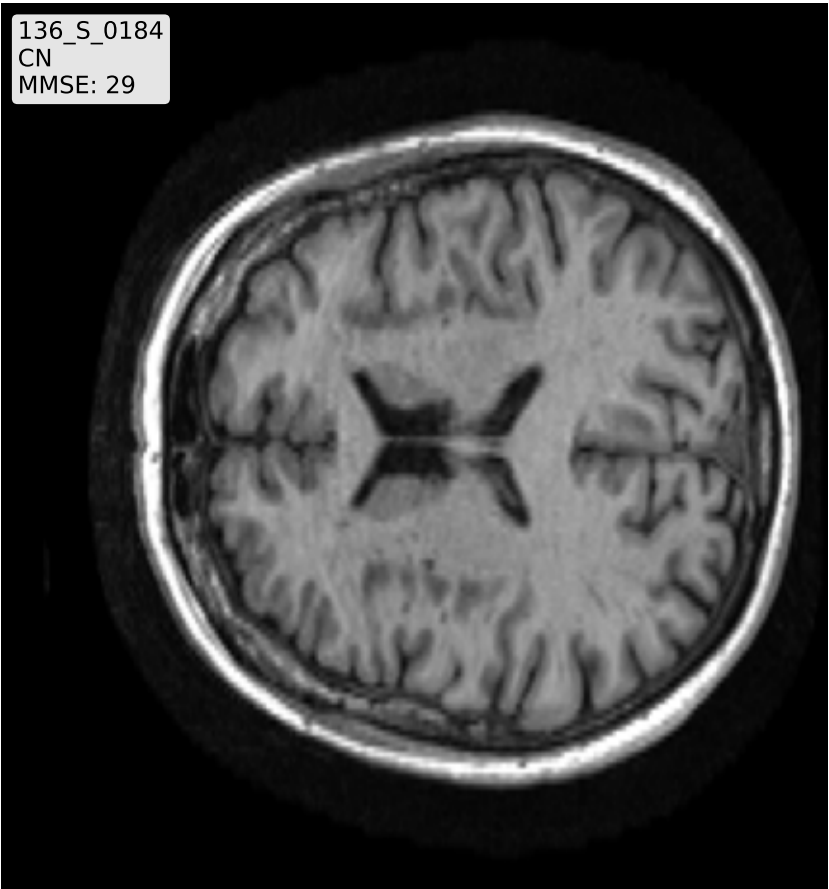

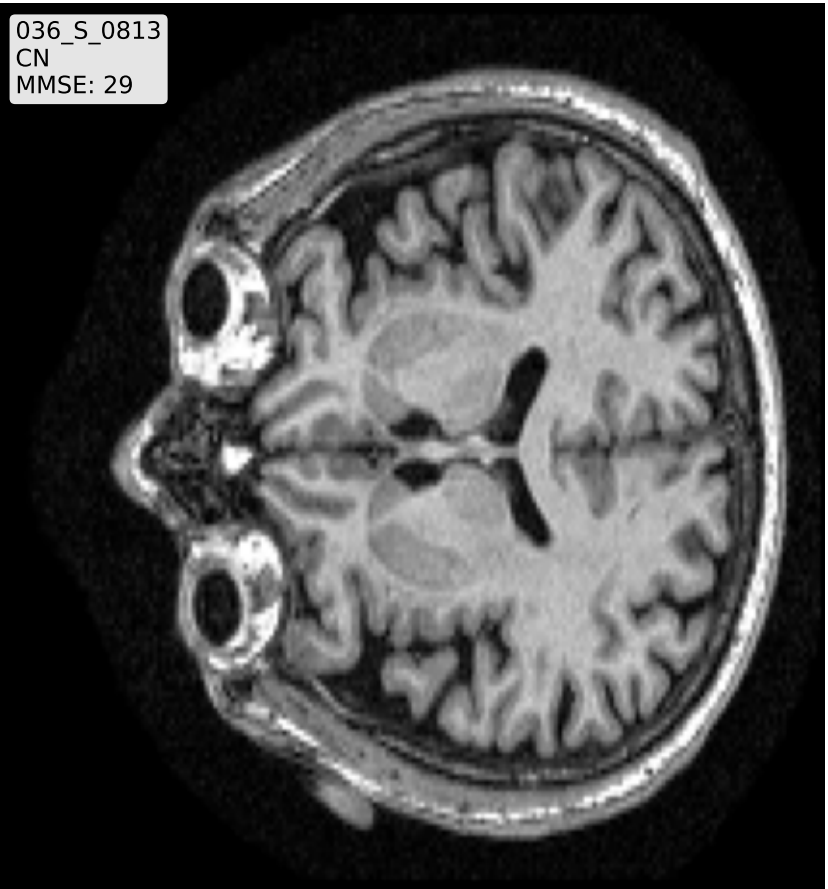

Mild Cognitive Impairment (MCI)



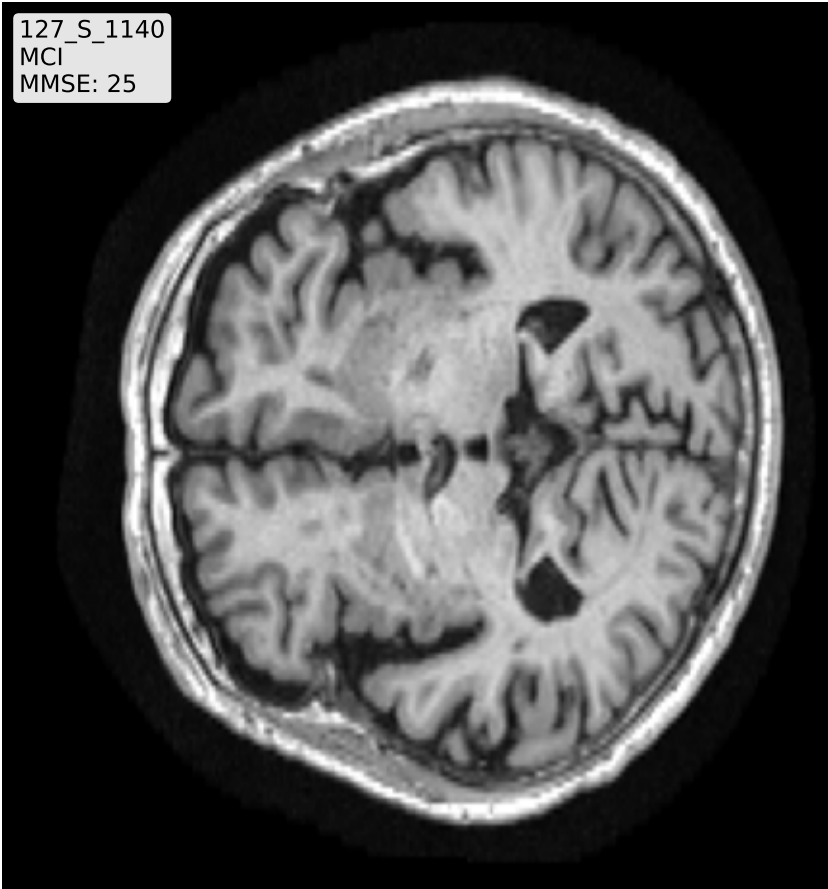

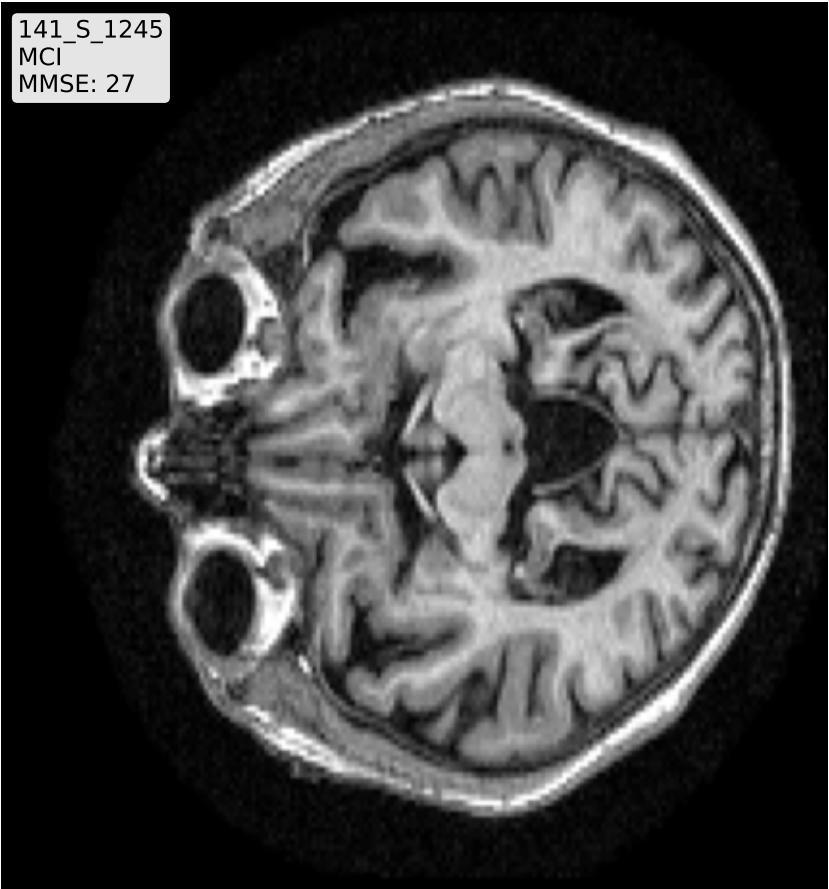

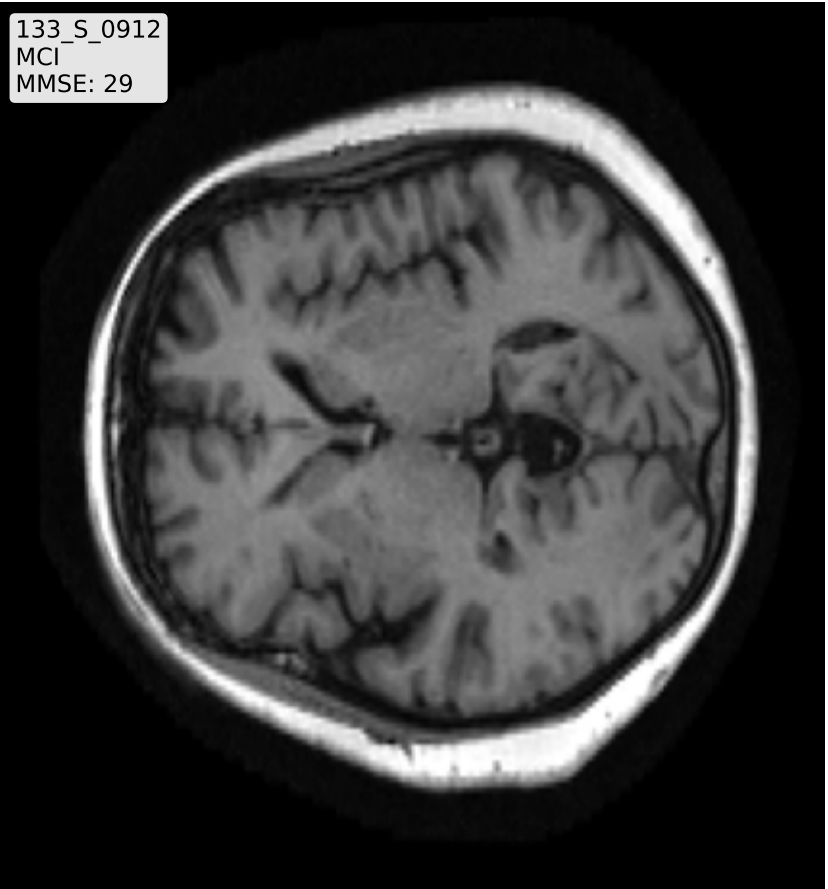

Alzheimer's Disease (Dementia)

