



મેત્રેય

Multi Superspeciality Hospital & Research Centre

Healing by Heart

2D Echocardiography & Colour Doppler Study

Name : Saroj Agarwal
Ref.by : Dr. Sanjay Agrawal

Age/Sex : 63 Years/Female
Date : 06/07/2026

OBSERVATION :

LV Mild Concentric LVH
No Significant RWMA noted at rest, Jerky IVS
Fair LV systolic function ; LVEF~ 50 %
Diastolic Dysfunction Grade I

Mitral valve: No MS/Mild MR
Aortic valve: No AS/Trivial AR
Tricuspid valve & Pulmonary valve normal
Mild to Moderate TR, Severe PAH (RVSP 70 mmHg.)
Normal LA, Mildly Dilated RA & RV; Normal RV function
IVC Normal (Size 12 mm), good collapsing
Intact IAS/IVS
Aorta normal root & arch
No intracardiac clot / vegetation
No Pericardial effusion

CONCLUSION : C/o Endometrial Carcinoma & on Chemotherapy
H/O Pulmonary Embolism, S/P Mechanical Thrombectomy (03/2026)

No significant RWMA noted at rest
Fair LV systolic function, LVEF: 50%
Mild Concentric LVH
Diastolic Dysfunction Grade I
Mild MR, Mild to Moderate TR
Severe PAH (PASP: 70 mmhg)
Mildly dilated RA & RV
IVC normal (Size 12 mm), good collapsing
No Vegetation/clot/or effusion

Dr. Narendra Tanwar
DM Cardiologist

Note : Normal Echo does not rule out coronary artery disease



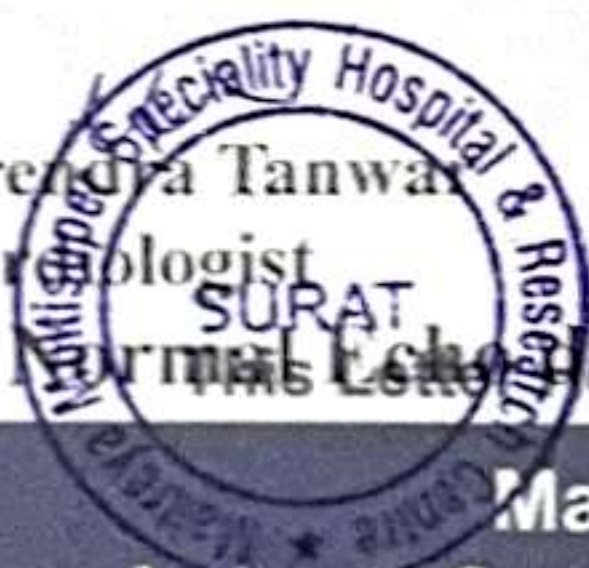

Maitreya Medicare Limited

Address : Opposite Nexa Showroom, Someshwar Circle,
Univesity Road, Surat - 395007. / Ph. : 0261-2299000 / Reception :- +91 82382 29900