Skull, anterior view

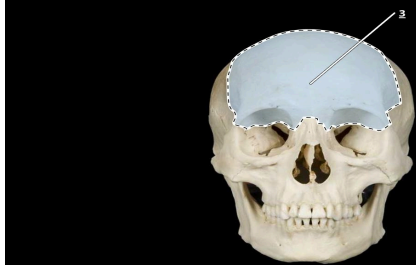

Frontal bone



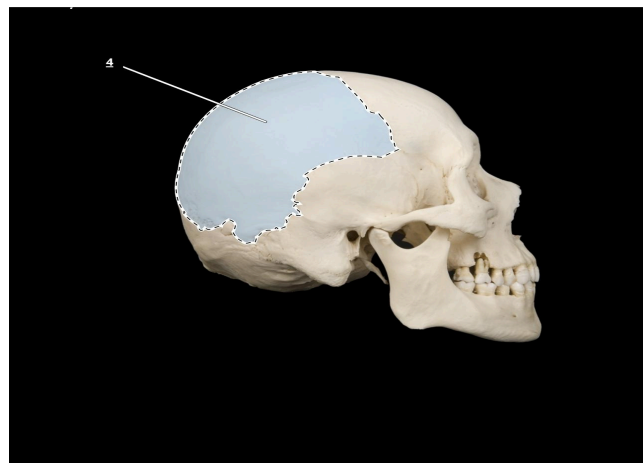

Parietal bone

Skull, lateral view



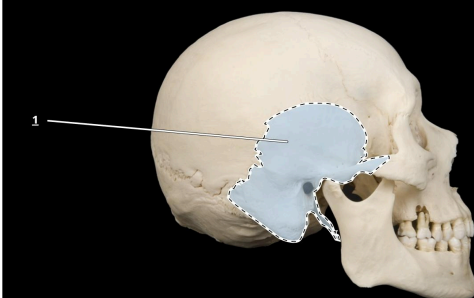

Temporal bone



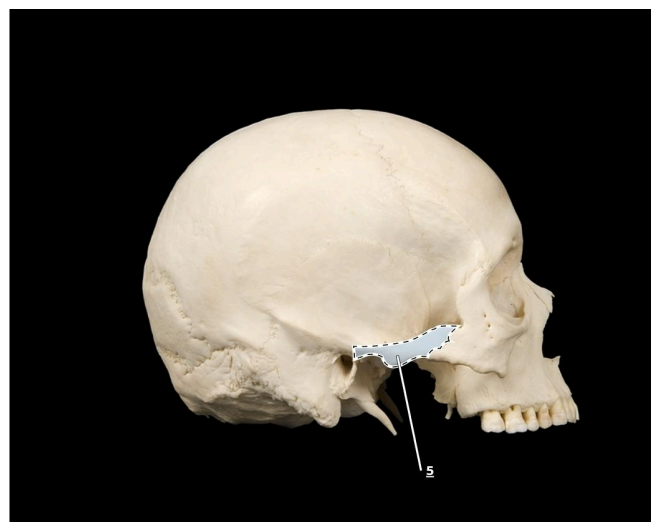

Zygomatic process



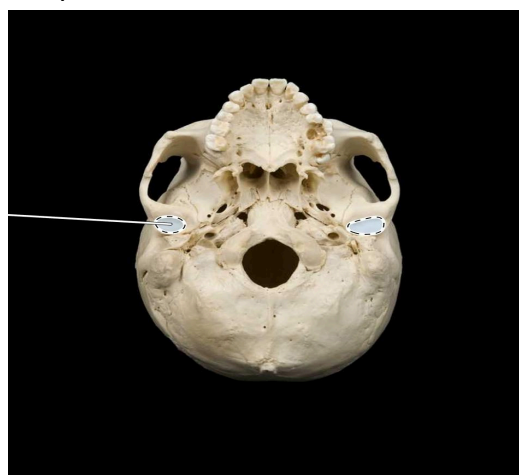

mandibular fossa

Temporal bone, lateral view, left side



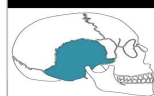

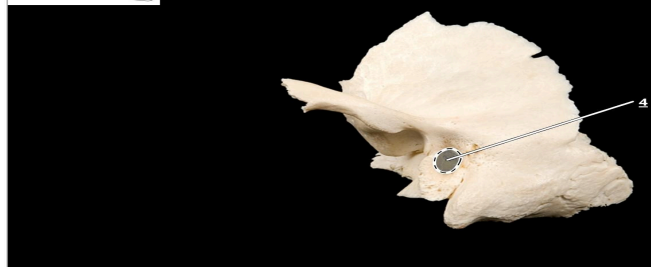

External acoustic meatus

Skull, lateral view



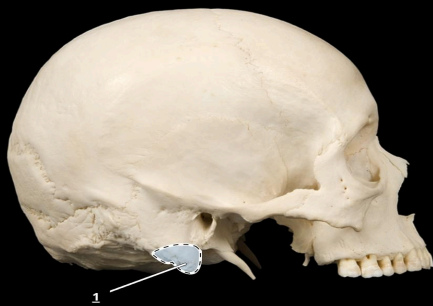

Mastoid process

Skull, lateral view



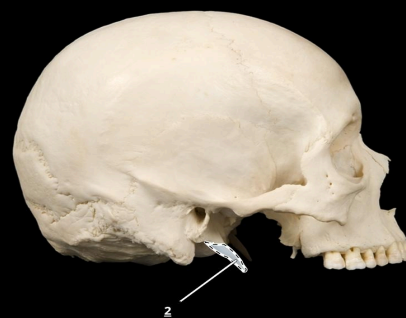

Styloid process

Temporal bone, lateral view, left side

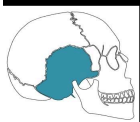

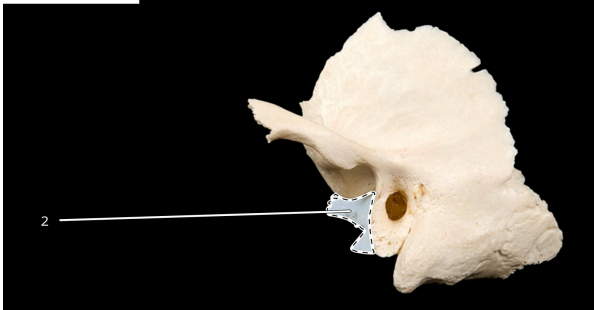

Petrous Region

Skull, posterosuperior view of cranial cavity holes



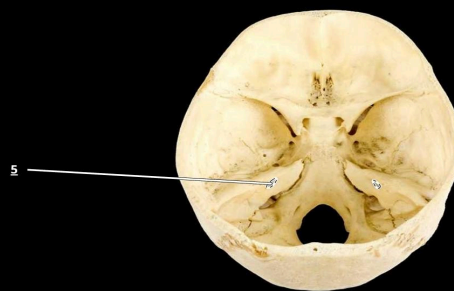

Internal acoustic meatus



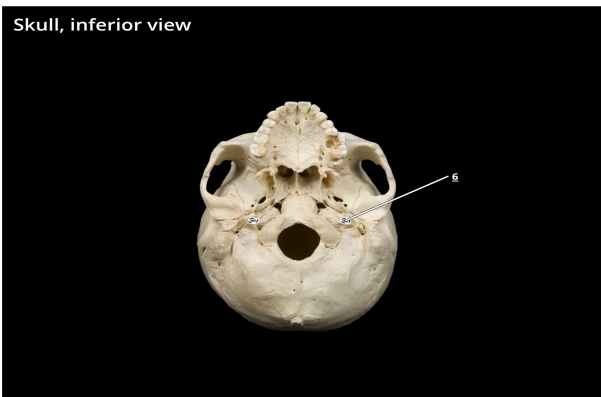

Carotid canal



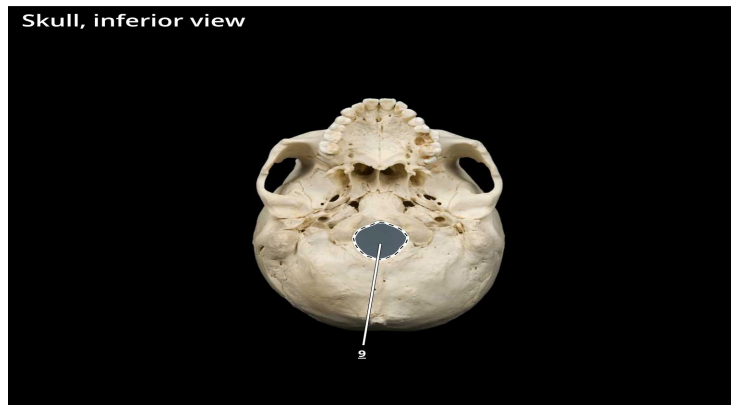

Foramen magnum



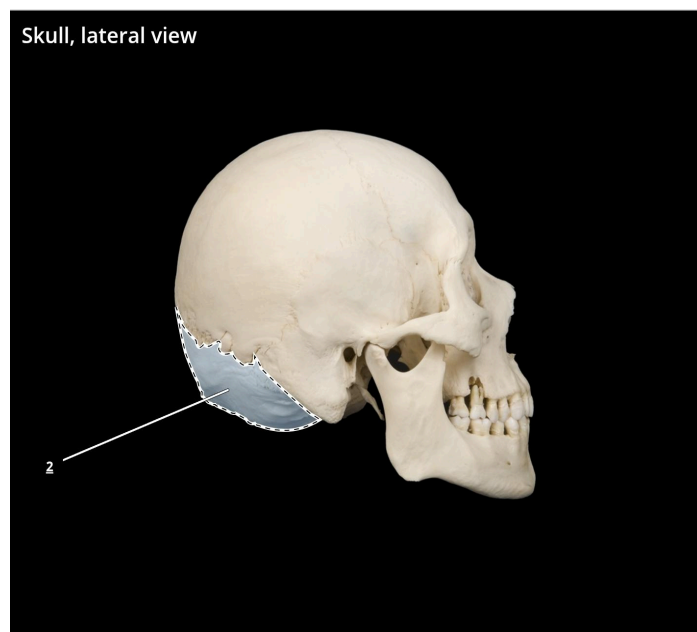

Occipital Bone



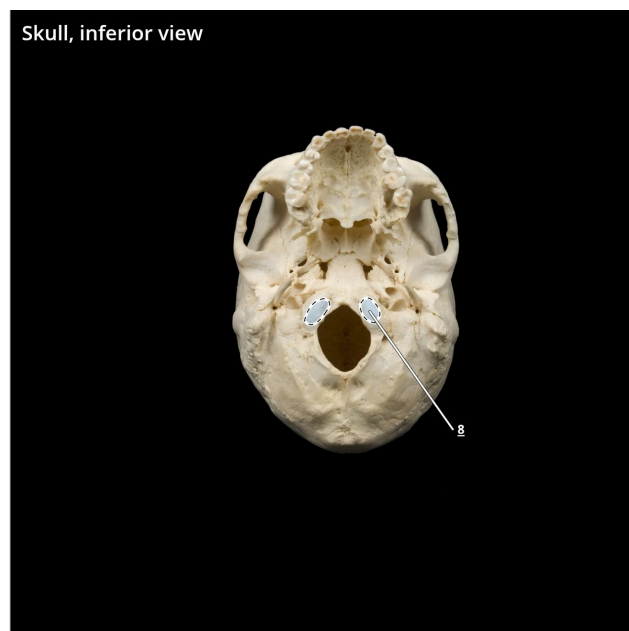

Occipital condyle



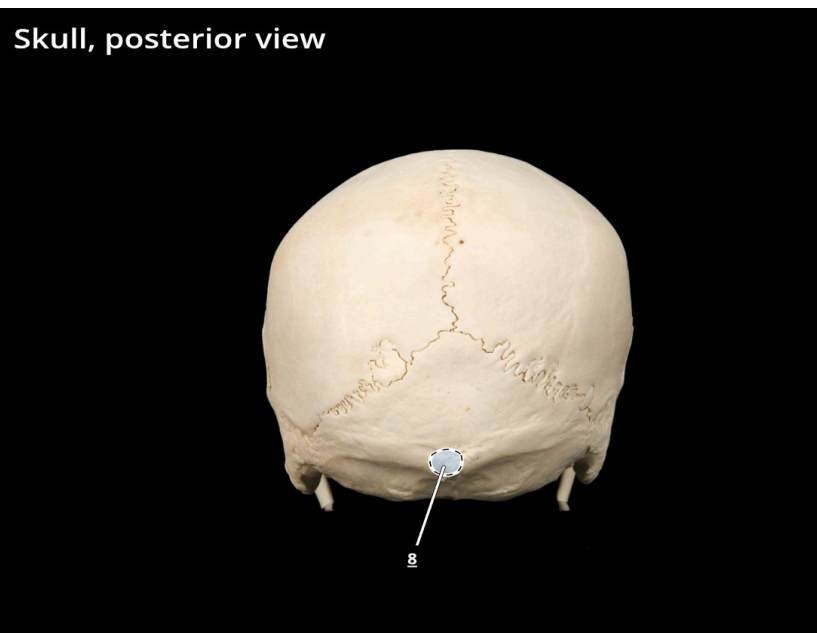

External occipital protuberance



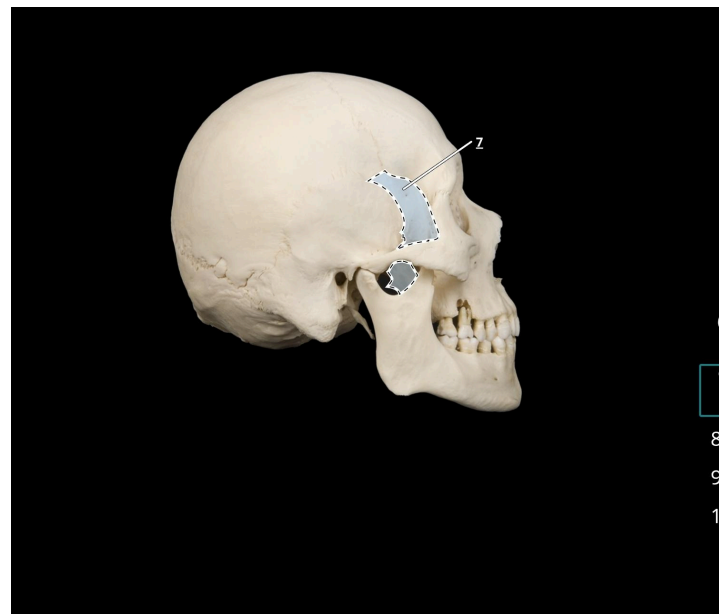

Sphenoid bone

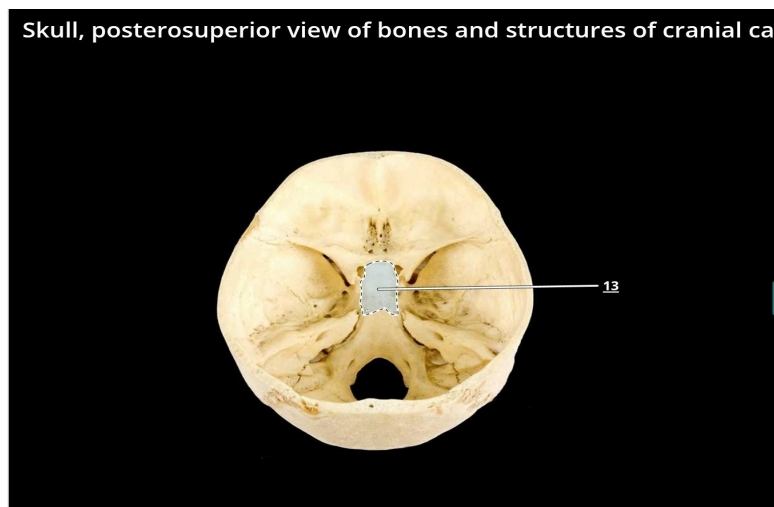

Sella Turcica



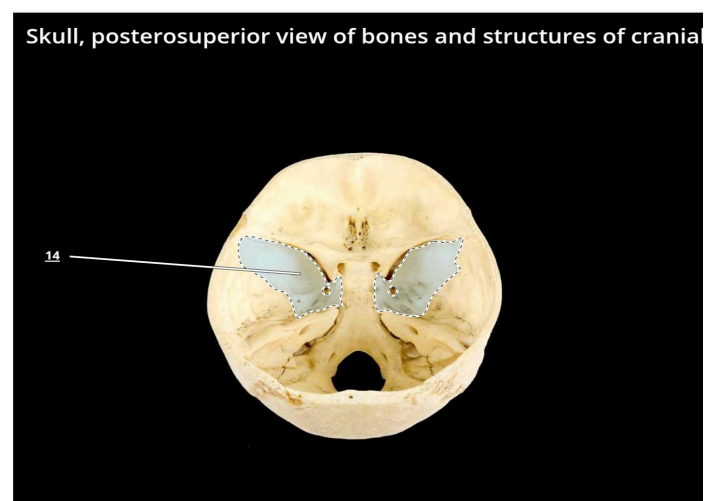

Greater wing of Sphenoid

Skull, posterosuperior view of bones and structures of cranial ca



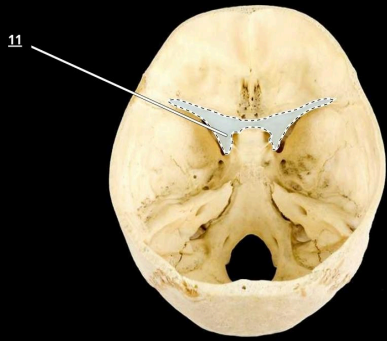

Lesser wing

Skull, posterosuperior view of cranial cavity holes

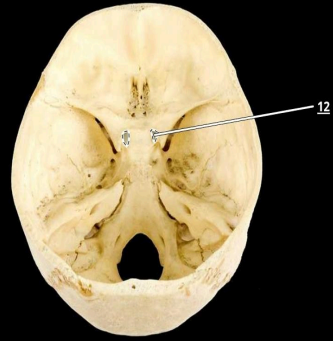

Optic canal



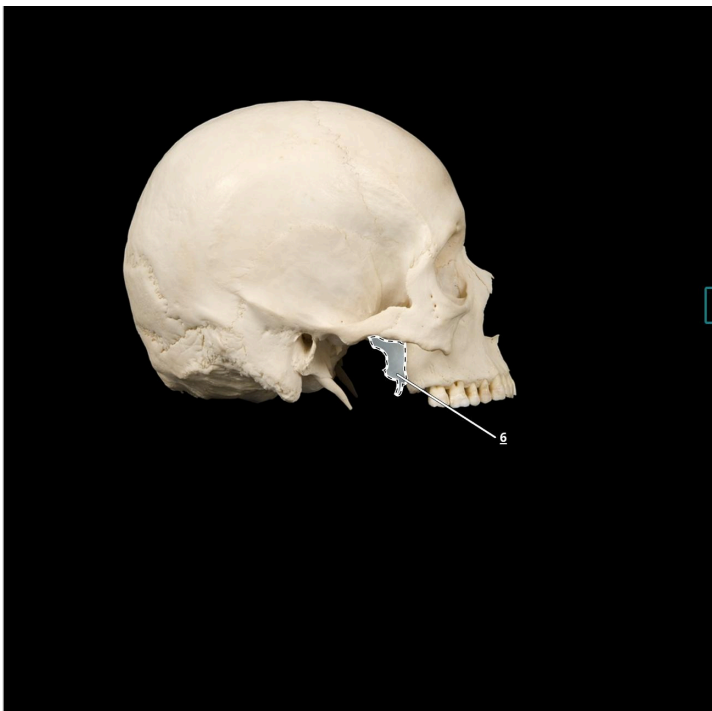

Pterygoid Process

Skull, anterior view



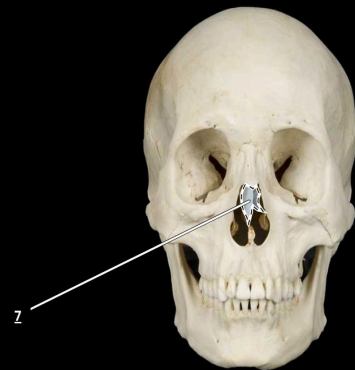

Ethmoid bone

Skull, posterosuperior view of bones and structures of cranial cavity



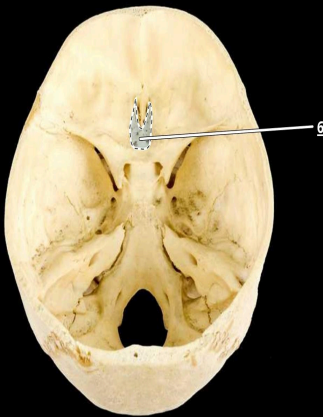

- 1. Oc
- 2.
- 3. Cr
- 4. Fr
- 5. L
- 6. Se
- 7. G
- 8. Te

Cribriform plate

Skull, posterosuperior view of bones and structures of



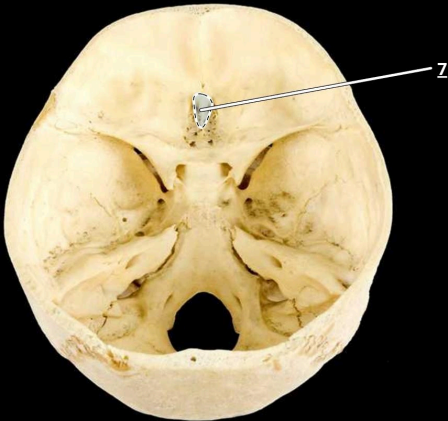

Crista galli

Skull, anterior view



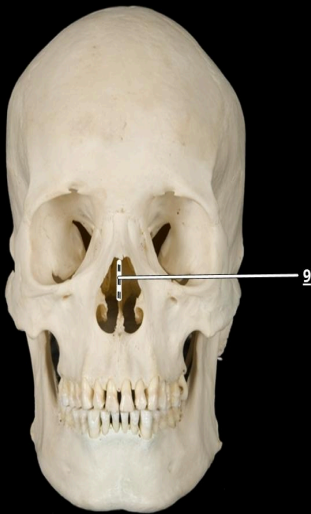

Perpendicular plate

Skull, superior view of cranial cavity



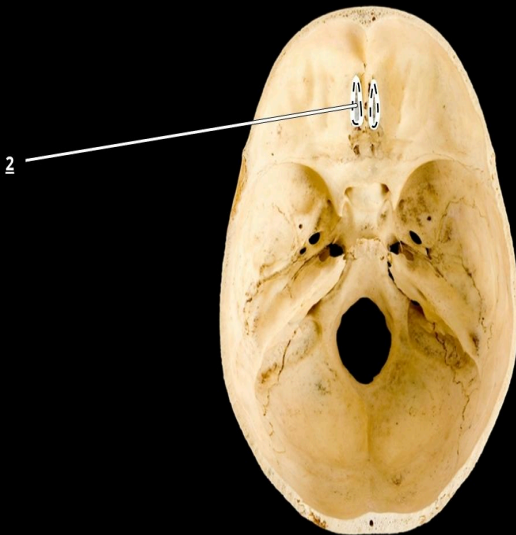

Cribriform plate interior view

Ethmoid, anterior view



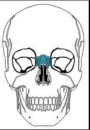

Middle Nasal concha

Skull, posterior view



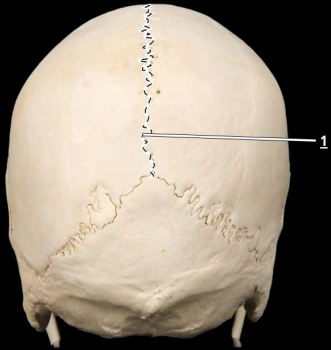

- 1.
- 2.
- 3.
- 4.
- 5.
- 6.
- 7.
- 8.
- 9.

Sagittal suture

Skull, superior view

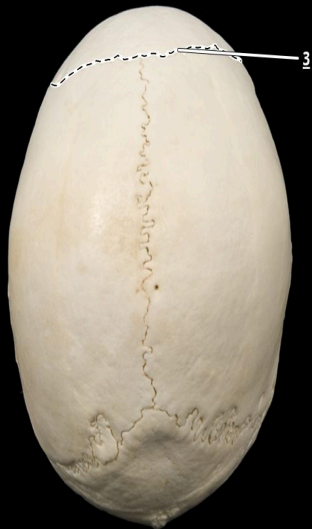

- 1.
- 2.
- 3.
- 4.

Coronal Suture



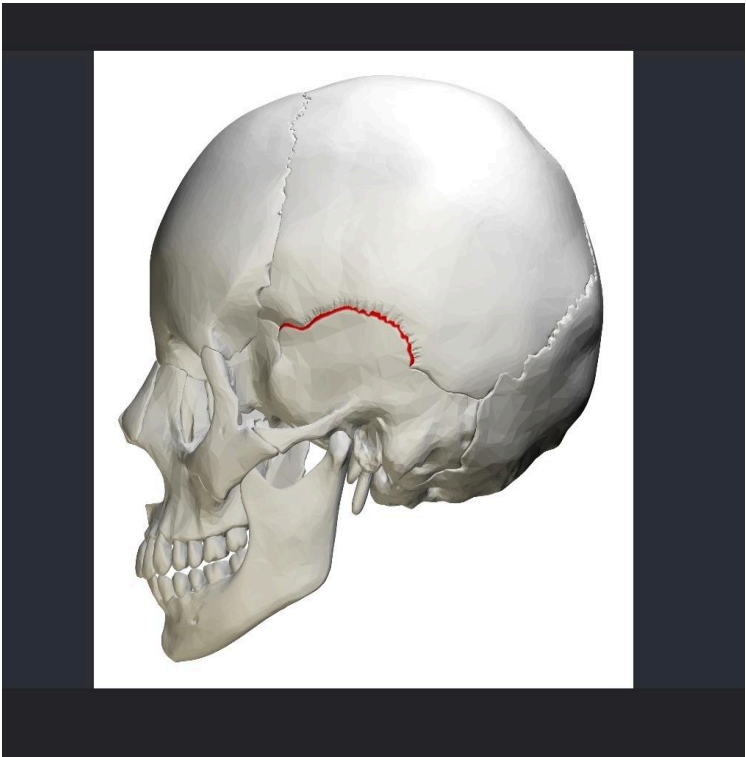

Squamous Suture



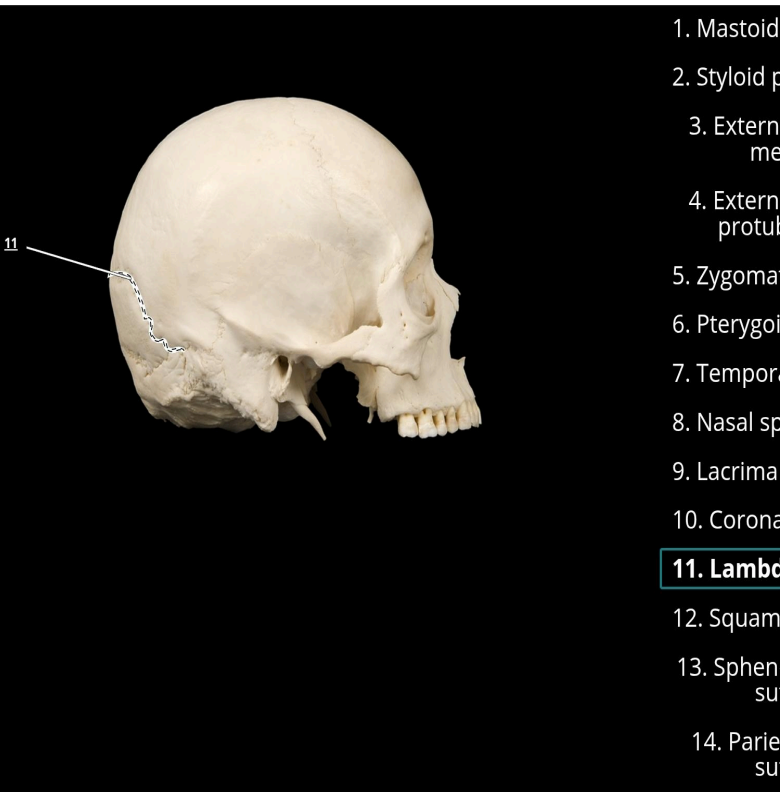

Jugular foramen



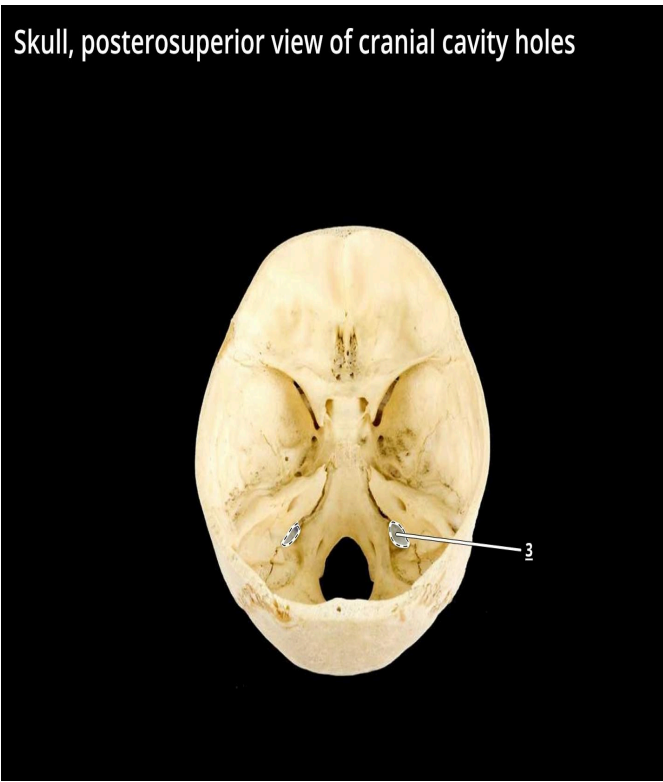

Lambdoid suture