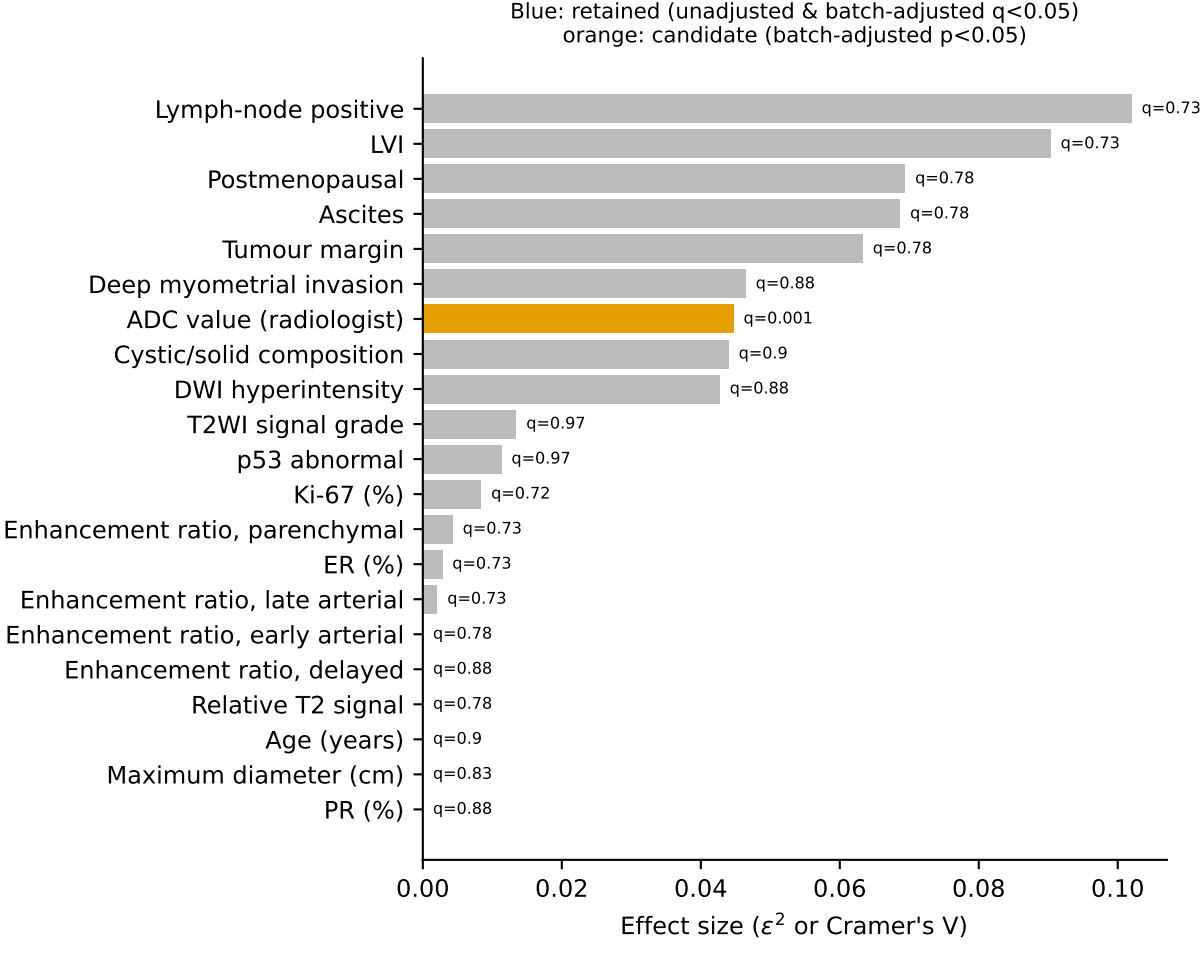
Blue: retained (unadjusted & batch-adjusted q<0.05)
orange: candidate (batch-adjusted p<0.05)
Lymph-node positive
LVI
Postmenopausal
Ascites
Tumour margin
Deep myometrial invasion
ADC value (radiologist)
Cystic/solid composition
DWI hyperintensity
T2WI signal grade
p53 abnormal
Ki-67 (%)
Enhancement ratio, parenchymal
ER (%)
Enhancement ratio, late arterial
Enhancement ratio, early arterial
Enhancement ratio, delayed
Relative T2 signal
Age (years)
Maximum diameter (cm)
PR (%)
q=0.73
q=0.73
q=0.78
q=0.78
q=0.78
q=0.88
q=0.001
q=0.9
q=0.88
q=0.97
q=0.97
q=0.72
q=0.73
q=0.73
q=0.73
q=0.78
q=0.88
q=0.78
q=0.9
q=0.83
q=0.88
0.00
0.02
0.04
0.06
0.08
0.10
Effect size (ε^2 or Cramer's V)