A. Endoscopic view of early gastric cancer, before successful endoscopic resection



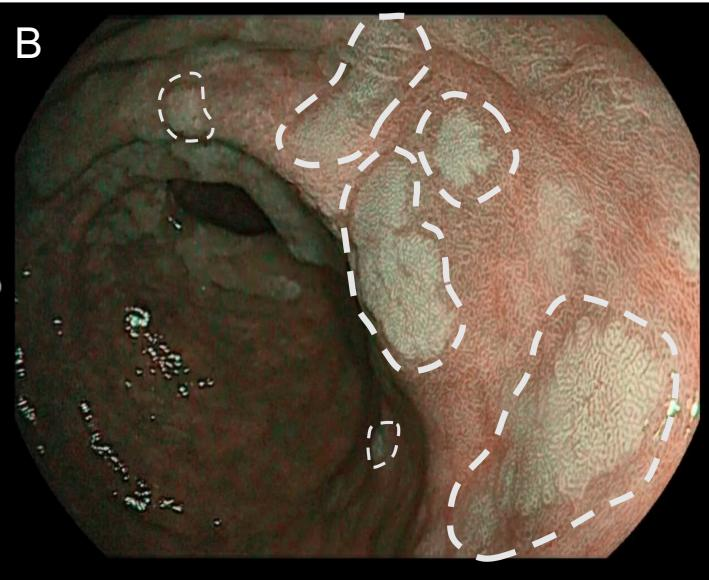

B. Multifocal gastric intestinal metaplasia in the background stomach seen with enhanced imaging (Pentax, iScan OE).

