Question

Is there an anomaly in the image? Think step by step by comparing with examples, and determine whether there is an anomaly.

support sets



cutgoodprintprint

GT

Criterion

✓

✗

✓

✓



Let's analyze the image step by step:

1. Shape: The nut appears to be roughly spherical, which is typical for hazelnuts.
2. Surface Texture: The surface has a natural, slightly rough texture, which is also common for hazelnuts.
3. Color and Markings: The color is consistent with that of a hazelnut, and there are no unusual markings or discolorations.

Given these observations, there does not appear to be any anomaly in the image. The object looks like it is in good condition and free from defects.

Final answer: No.

Yes, there is an anomaly in the image.

1. Compare the image to the first image: The first image shows a hazelnut with a small crack on its surface.
2. Compare the image to the second image: The second image shows a hazelnut without any visible cracks or anomalies.
3. Compare the image to the third image: The third image shows a hazelnut with a white mark on its surface.
4. Compare the image to the fourth image: The fourth image shows a hazelnut with a white mark on its surface.

The fourth image has a similar anomaly to the third example. Therefore, the fourth image also has an anomaly.



Is there an anomaly in the image? Think step by step by comparing with examples, and determine whether there is an anomaly.

support sets



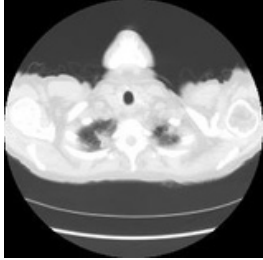

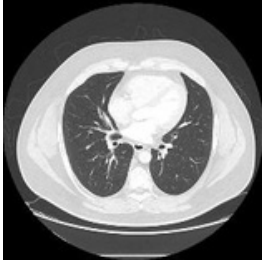

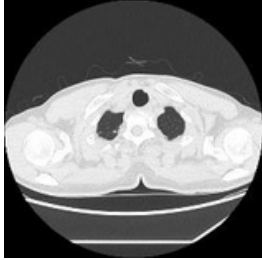

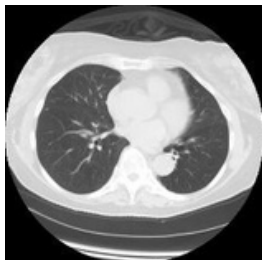

interstitial_lung_diseaseNodulenormalNodule

GT

Criterion

✓

✓

✗

✓

To determine if there is an anomaly in the image, let's analyze it step by step:

1. Identify the Image Type: The image is an axial (cross-sectional) slice of a Chest CT scan using a lung window setting, which is optimized to visualize the lung parenchyma and bronchial structures.
2. Examine the Lungs: The bilateral lung fields are largely clear with visible tapering vascular markings. However, there is a small, well-defined, rounded area of increased opacity (a solitary pulmonary nodule) located in the posterior segment of the left lung, near the vertebral column. The rest of the lung parenchyma does not show signs of significant consolidation or diffuse infiltrates.
3. Look for Other Anomalies: The visible portions of the mediastinum, including the heart and major vessels, appear unremarkable in this specific slice. There is no evidence of a large pleural effusion or pneumothorax. The chest wall and bony structures (ribs and vertebrae) visible in this section appear intact.
4. Consider the Context: While the majority of the scan appears normal, the presence of a localized nodule in the left lung is a specific finding that requires clinical correlation. Such nodules can be incidental and benign (like a granuloma or intrapulmonary lymph node).

Therefore, the answer is: No, the image alone does not definitively indicate an abnormality, but it suggests the need for further evaluation.

Let's analyze the images step by step:

1. First Image: The image shows an axial CT scan of the lung featuring patchy, hazy opacities and thickened lung textures throughout both fields.
2. Second Image: The image shows a small, well-defined focal opacity within the lung parenchyma.
3. Third Image: The image shows an axial CT scan of the upper chest with clear lung fields and well-defined anatomical structures, showing no signs of visible masses or opacities.
4. Fourth Image: The image shows an axial CT scan of the chest with a small, discrete rounded density located in the peripheral region of the right lung field.

Given the analysis: The fourth image has a similar anomaly to the second image. Therefore, the fourth image has an anomaly.