S/No: P-000084 **Date:** 1405/08/12 **Mob:** 0799999999	**Name:** 1793701921288 احمد **F/Name:** محمود **Sex:** M ■ F □ **Age:** 54 **Add:** هرات، سرک آزمایشی **Occupation:**	**شفاخانه آزمایشی**

Hx:

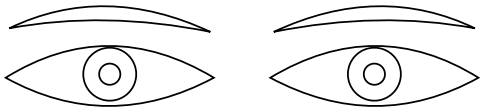
تاری دید چشم راست – سه ماه

OD	Vision	OS
6/18	VA	6/9
6/12	PH	
6/12	GL	
	NV	N8

Diabetes: Y ■ N □ 7 Years using Rx
Arthritis: Y □ N □ .... Years using Rx
Thyroid D: Y □ N □ .... Years using Rx
Allergies: Y ■ N □ **Allergic to:** پنسلین
Cardiac: Y □ N □ .... Years using Rx
Asthma: Y □ N □ .... Years using Rx
HTN: Y □ N ■ .... Years using Rx

BP=	130/85 mmHg	
	Syringing	
16	**IOP**	17

Slit Lamp Examination

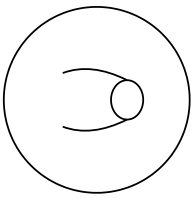


Ant. Seg	OD	OS
Lids	Normal	
Conj		
Cornea	Clear	
Sclera		
AC		
Iris		
Pupil		
Lens	Nuclear sclerosis	
Vit		
E.O.M	Full	

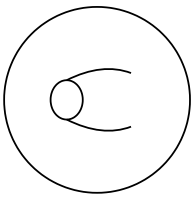
Fundscopy

DILATATION OD ■ OS □ OU □ Drop(s): T □ T+Ph ■ Ph □ C □ Dilate Time:

90D / 78D / Direct / Indirect: 90D



	OD	OS
Fundus		
Disc	Pink	
CDR		
Macula		
Vessels		
Periphery		
Other		



Refraction

Date: 1405/08/12
present GL: OD: OS:
Retinoscopy: OD: OS:
Final Rx: OD: -1.50 -0.50 × 90 Add +1.50 (6/6) OS: -0.75 (6/6)



AR	OD: -1.75 OS:
ST	OD: -1.50 OS:
NV	OD: N6 OS: IPD= 63 mm

Color vision: OD: OS: **RBS:** 110 mg/dl **JCC:**

K	**OD**	**K1 (H):** 43.5	**K2 (V):**	**AL**	**OD**	23.4	**IOL**	**OD**	21.0
	OS	**K1 (H):**	**K2 (V):**		**OS**			**OS**	

Advice:

پرهیز از مالیدن چشم

Diagnosis: OD

1. Cataract
2.
3.

OS

1. Refractive error
2.
3.

Rx:

1. Timolol 0.5% — 1 drop · 30 days — #1

Glasses OP-0000007: OD -1.50 -0.50 × 90 Add +1.50 | OS -0.75 | PD 63

F / U within 1410/01/15

Ophthalmologist's Signature _____