## Patient ID: ISIC 2029

Patient name: John Doe

Patient age: 34

Patient gender: Male

Patient anatomical site: Head/Neck

## Input Image





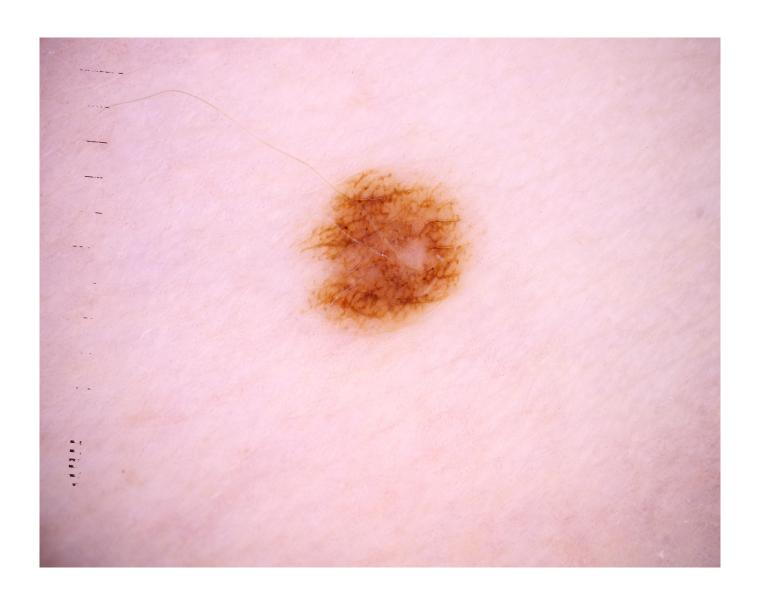

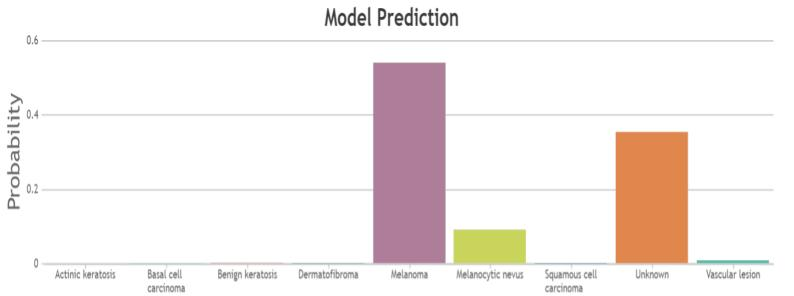

carcinoma